

Comparison of EUS-guided tissue acquisition using two different 19-gauge core biopsy needles: a multicenter, prospective, randomized, and blinded study

Authors

John DeWitt¹, Chang-Min Cho¹, Jingmei Lin², Mohammad Al-Haddad¹, Marcia Irene Canto³, Ashley Salamone³, Ralph H. Hruban⁴, Ahmed A. Messallam³, Mouen A. Khashab³

Institutions

Institutions are listed at the end of article.

submitted 19. March 2015
accepted after revision
13. April 2015

Bibliography

DOI <http://dx.doi.org/10.1055/s-0034-1392222>
Published online: 24.6.2015
Endosc Int Open 2015; 03: E471–E478
© Georg Thieme Verlag KG
Stuttgart · New York
E-ISSN 2196-9736

Corresponding author

John DeWitt, MD, FASGE, FACG,
Professor of Medicine
Division of Gastroenterology
and Hepatology
Indiana University Medical
Center
550 N. University Blvd., UH
4100
Indianapolis, IN 46202
United States
Fax: 1-317-278-8144
jodewitt@iupui.edu

Background and study aims: The optimal core biopsy needle for endoscopic ultrasound (EUS) is unknown. The principle aim of this study is to compare outcomes of EUS-fine-needle biopsy (EUS-FNB) with a new 19-gauge EUS histology needle (ProCore, Cook Medical Inc., Winston-Salem, North Carolina, United States) to a conventional 19-gauge Tru-Cut biopsy (EUS-TCB) needle (19G, Quick-Core, Cook Medical Inc.).

Patients and methods: Patients referred for EUS who require possible histologic biopsy were prospectively randomized to EUS-FNB or EUS-TCB. With the initial needle, ≤ 3 biopsies were obtained until either technical failure or an adequate core was obtained. Patients with suspected inadequate biopsies were crossed over to the other needle and similarly ≤ 3 passes were obtained until adequate cores or technical failure occurred. Technical success, diagnostic histology, accuracy and complication rates were evaluated.

Results: Eighty-five patients (mean 58 years; 43 male) were randomized to FNB (n=44) and TCB (n=41) with seven patients excluded. Procedure indication, biopsy site, mass size, number of passes, puncture site, overall technical success and adverse events were similar between the two groups. FNB specimens had a higher prevalence of diagnostic histology (85% vs. 57%; $P=0.006$), accuracy (88% vs. 62%; $P=0.02$), mean total length (19.4 vs. 4.3 mm; $P=0.001$), mean complete portal triads from liver biopsies (10.4 vs. 1.3; $P=0.0004$) and required fewer crossover biopsies compared to those of TCB (2% vs. 65%; $P=0.0001$). Overall technical success and complication rates were comparable.

Conclusion: EUS-FNB using a 19-gauge FNB needle is superior to 19-gauge EUS-TCB needle.

Abbreviations

▼	
AIP	autoimmune pancreatitis
CP	chronic pancreatitis
CT	computed tomography
EUS	endoscopic ultrasound
FNA	fine needle aspiration
FNB	fine needle biopsy
GIST	gastrointestinal stromal tumor
HCC	hepatocellular carcinoma
INR	international normalized ratio
NASH	nonalcoholic steatohepatitis
NHL	non-Hodgkins lymphoma
MRI	magnetic resonance imaging
NSCLC	non-small cell lung cancer
PDAC	pancreatic ductal adenocarcinoma
PET	pancreatic endocrine tumor
RCC	renal cell carcinoma
SCCA	squamous cell carcinoma
SCLC	small cell lung cancer

SD	standard deviation
TCB	Tru-Cut biopsy

Introduction

▼
EUS-FNA is widely utilized for cytologic sampling of endoluminal and extraluminal lesions with a diagnostic yield approximately of 90%-95% and an overall sensitivity and specificity of 90% and 100%, respectively [1]. However cytology alone may have limitations such as obscuring blood, necrotic material, inflammatory cells, or insufficient material for neoplasms requiring immunocytochemical studies for definitive classification. To overcome these limitations a spring-loaded 19-gauge EUS-guided Tru-Cut biopsy (EUS-TCB) device (Quick-Core, Cook Medical Inc., Winston-Salem, North Carolina, United States) was developed in 2002 [2]. EUS-TCB has been shown to provide core tissue specimens suitable for conven-

License terms



tional histology and with the potential of a higher diagnostic accuracy compared with cytology samples obtained by EUS-FNA with potentially fewer needle passes [3–7]. However, subsequent studies showed an overall diagnostic accuracy for EUS-TCB of only 55%–75% depending on the site of biopsy [8–11]. Experience with this needle showed potential limitations including a stiff, noncompliant sheath and difficult biopsy tray deployment, particularly with endoscope angulation and a transduodenal biopsy approach. Furthermore, the 2 cm tray limits use of this needle to sites smaller than this size.

To overcome the above limitations, a new 19-gauge histology needle (ProCore, Wilson-Cook Medical Inc., Winston-Salem, NC; United States) with a “reversed bevel” design was introduced for EUS-guided fine needle biopsy (EUS-FNB). In the largest study to date with this new needle including 114 lesions, Iglesias-Garcia et al. [12] found that EUS-FNB with a 19-gauge needle was technically feasible in 98%, adequate for full histological assessment in 89% and produced a sensitivity, specificity, positive predictive value, negative predictive value, and overall accuracy for diagnosis of malignancy of 90%, 100%, 100%, 79%, and 93%, respectively. While these data appear promising, the performance characteristics of these 19-gauge EUS-FNB and 19-gauge EUS-TCB needles have not yet been compared.

The aims of this prospective, randomized study were to compare the diagnostic accuracy (primary endpoint) and the number of needle passes, total specimen biopsy length, success of immunohistochemical labeling and complication rates (secondary endpoints) of the 19-gauge EUS-TCB and the 19-gauge EUS-FNB needle in patients with a lesion for which a histologic diagnosis is required. We hypothesized that compared to EUS-TCB, EUS-FNB would yield a higher diagnostic accuracy, longer biopsy length, similar immunohistochemical labeling success and complication rates while requiring fewer biopsies.

Patients and methods

Study population

Eligible patients included those referred for EUS at the two participating hospitals. The endoscopists at each site reviewed the medical and imaging records from patients to assess eligibility. This study was approved by the institutional review boards at both hospitals and all patients signed informed consent before enrollment (ClinicalTrials.gov identifier NCT01768325).

Inclusion criteria were patients over 18 years with lesions or organs measuring at least 2 cm in maximal diameter that were expected to require a histologic diagnosis (i.e. mesenchymal tumors, granulomatous disease, indeterminate hepatitis, autoimmune pancreatitis) or confirmatory immunochemistry to establish a diagnosis (i.e. pancreatic endocrine tumors). Patients with a previously nondiagnostic EUS-FNA within the previous 60 days were also considered for enrollment. Exclusion criteria were an uncorrectable INR >1.5 or platelet <50 000, lesions containing a >25% cystic component, inaccessible lesions proximal to sigmoid colon or distal to second duodenum, or any previous upper gastrointestinal tract or colon surgery. Patients were also excluded if pregnant, incarcerated, could not independently provide informed consent, or were considered high risk for deep sedation (American Society of Anesthesiology class IV or V).

Study design

This was a prospective, randomized, double-blinded study involving two tertiary care teaching hospitals. Randomization was performed at Indiana University Health Hospital using a computer generated sequence. These sequences were provided to the study coordinator at each site who concealed allocation for each patient until after enrollment was signed. Consented patients were consecutively randomized to either EUS-FNB with a 19-gauge histology needle (ProCore, Cook Medical Inc., Winston-Salem, NC; United States) or EUS-TCB with a 19-gauge histology needle (Quick-Core, Cook Medical Inc., Winston-Salem, NC; United States). Patients and study pathologists were blinded to the needle utilized. The endoscopist and study coordinators were not blinded.

Patients underwent up to three biopsies with the initial needle. The first biopsy was performed and placed either directly in formalin or onto filter paper to permit inspection of specimen adequacy. Based on previously published work, adequate specimens in the current study were considered to have at least 15 mm of tissue for liver biopsies and at least 3 mm of tissue for all other sites [13–15]. If inspection revealed an inadequate specimen, up to two additional passes were made with the initial needle. If three passes did not retrieve an adequate specimen or if there was technical failure during any part of the sampling process prohibiting further biopsies, patients were crossed over to undergo up to three passes with the other needle. No touch preps or crush smears were prepared from the core biopsies. Rescue FNA with a 19-, 22-, or 25-gauge needle and on-site pathology review with cell block preparation was permitted if both needles were considered to yield visibly inadequate specimens on visual inspection and the endoscopist believed that cytology could provide an adequate tissue diagnosis.

EUS biopsy technique

All procedures were performed by or under the supervision of one of four experienced attending endosonographers. Examination was initiated in select patients with an Olympus GF-UE160 radial echoendoscope (Olympus America, Inc.; Center Valley, Pennsylvania, United States). Curvilinear array endosonography then was performed using the Olympus GF-UC140P or GF-UC160-AL5 (Olympus America, Inc.) endoscope.

To perform EUS-TCB, the 19-gauge biopsy device was initially placed in the “firing position,” and the needle assembly was advanced through the accessory channel of the endoscope. The lesion was punctured and the tray was advanced by depressing the plunger on the proximal side of the needle. EUS-FNB was performed initially with the stylet in place. After lesion puncture, the stylet was completely removed, 10 mL of suction was applied for 30 seconds while the needle is stationary with the target, the needle was then moved several times within the target, suction disengaged and then the needle was removed. The stylet was not reinserted for any additional FNB passes. EUS-TCB core biopsy specimens were retrieved by exposure of the tissue tray while FNB specimens were procured by either blowing air or reinsertion of the stylet through the proximal end of the needle.

Pathology

Core biopsy specimens were immediately placed in formalin and subsequently embedded in paraffin. Tissue blocks were stained by hematoxylin end eosin (H&E) and additional immunohistochemistry was performed as needed. Each specimen was examined by one experienced gastroenterology pathologist at each

hospital blinded to the needle type. Specimens were assessed for total specimen length and for adequacy to provide both a histologic diagnosis and desired immunohistochemical studies. Cytology specimens if required were interpreted by a cytopathologist separate from the pathologist who interpreted the core biopsy.

Follow up after biopsy

Patients were monitored in a recovery unit for at least two hours after EUS for any adverse events. Post-procedure antibiotics were given at the discretion of the endoscopist. Patients were contacted by telephone at 24 hours, 7 days and 30 days to ascertain and document any adverse events. Adverse events were categorized as: 1) related to either needle malfunction alone or; 2) all other causes and were classified according to a published lexicon [13]. Decisions for surgery or additional testing were made jointly by the referring physician and the patient based on information from EUS, biopsy results, clinical diagnosis, and fitness for surgery. If surgery or additional studies were performed, the type of operation, intraoperative findings and results were recorded.

Study definitions

Technical success with any attempted biopsy was defined as successful completion of all steps from needle insertion into the endoscope accessory channel to tissue procurement. Inability to complete any step within was defined as technical failure for that attempted biopsy. In the absence of surgical resection, diagnostic histology (with immunohistochemistry if performed) provided by FNB or TCB was considered the gold standard. When diagnostic histology or cytology was not available, a definitive diagnosis was established on the basis of long-term follow up, surgery, or further procedures of biopsy. A suspected benign diagnosis was confirmed by clinical follow up (≥ 6 months) and other imaging tests to ensure that no malignancy developed.

Statistical analyses

Based on the previously published studies [6, 12, 14] that demonstrated the diagnostic accuracies of the 19-gauge ProCore and 19-gauge Quick-Core needles at 92.9% and 61%–68.4%, respectively, we assumed that the diagnostic accuracy of EUS-FNB and EUS-TCB is 95% and 65%, respectively. A total sample size of 76 patients (each group, 38 patients) was therefore required to detect a significant difference in the proportion of cases between two groups with $\alpha > 0.05$ and 80% power, allowing for a crossover rate of 15% for EUS-TCB and 5% for EUS-FNB.

Categorical parameters including gender, location of masses, technical success and diagnostic accuracy were compared by χ^2 -test or Fisher's exact test while diagnostic accuracy of FNB compared to TCB was evaluated with the McNemar's test. Continuous variables including age, size of mass, follow-up period, needle passes and adequacy of specimens were compared by the Student's *t*-test or Wilcoxon rank sum test. For all calculations, biopsies with technical failures or insufficient specimens were considered nondiagnostic biopsies. Diagnostic accuracy for each group was considered the total diagnoses with immunostains (if relevant) correct divided by the total number of patients in that group. All statistical analyses will be performed using SPSS software (version 15.0; SPSS, Chicago, IL), with results considered significant at *P* values < 0.05 .

Results



Between February 2012 and September 2013, 85 patients were screened and 85 were consented and randomized to EUS-FNB ($n=44$) or EUS-TCB ($n=41$). Seven patients were excluded including three FNB patients (two without identifiable lesions by EUS and one with a cystic mass) and four TCB patients (two without identifiable lesions by EUS, one with size < 2 cm, one with a cystic mass). The remaining 78 were biopsied with FNB ($n=41$) or TCB ($n=37$). Age, gender, procedural indication, biopsy site, number of passes performed and successful attempted immunohistochemistry were similar between the two groups (Table 1). Overall size of the mass biopsied was also similar for each group; 10 patients in each group had no mass.

First pass technical success was higher for FNB (95%) compared to TCB (78%; $P=0.041$); technical success for subsequent passes and overall success were equivalent. Diagnostic histology was higher for FNB (85%) compared to TCB (57%; $P=0.006$). Similarly, diagnostic accuracy was higher for FNB (88%) compared to TCB (62%; $P=0.02$). For patients undergoing liver biopsy, more mean complete portal triads were present in specimens acquired by FNB (10.4 ± 4.7) compared to TCB (1.3 ± 1.9 ; $P=0.0004$). When categorized by site of puncture (Table 2), transduodenal FNB technical success was higher (100%) compared to TCB (14%; $P=0.02$) but similar using a transesophageal (100% vs. 100%; $P=1.0$) or transgastric (92% vs. 82%; $P=0.11$) approach. Compared to TCB, diagnostic FNB histology was obtained more frequently using a transgastric (87% vs. 56%; $P=0.03$) and transduodenal approach (100% vs. 20%; $P=0.047$) but was similar when obtained through the esophageal wall (71% vs. 83%; $P=1.0$).

Fewer patients randomized to FNB (1/41; 2%) required crossover to the other needle compared to patients undergoing TCB (24/37; 65%; $P=0.001$; Table 3). One patient undergoing FNB crossed over to TCB due to the inadequate protrusion of the needle from the sheath during attempted biopsy. Histology from TCB in this patient was nondiagnostic, twenty-four TCB patients were crossed over to FNB due to: a visible core of inadequate length ($n=9$), no visible core ($n=7$) or inability to perform a biopsy ($n=8$). In these last eight patients, one or more biopsies in each patient were not possible due to: inability of the needle to exit the sheath ($n=5$), inadequate force to biopsy leaving the needle to only "push" the mass away ($n=2$) and no adequate angle to perform biopsy ($n=1$). Overall diagnostic histology from FNB was seen in 19/24 (79%) of patients crossed over from TCB. The final diagnoses for patients in each group are shown in Table 4.

Rescue EUS-FNA was performed in one patient initially randomized to FNB. In this patient with a retroperitoneal mass after right nephrectomy, neither FNB nor TCB retrieved visible tissue and pathology from both were nondiagnostic. EUS-FNA in this patient was diagnostic for fat necrosis.

Seven patients randomized to TCB underwent EUS-FNA. One patient with a left adrenal mass had no visible tissue with TCB. Both FNB and FNA showed benign adrenocortical cells. In the second patient, diagnostic histology and cytology from FNB and FNA for lymphoma were obtained after a technically unsuccessful TCB of a porta hepatitis lymph node. In the third patient with a pancreatic tail mass following nephrectomy, TCB retrieved suspected insufficient material however TCB and EUS-FNA were diagnostic for metastatic renal cell carcinoma while FNB was nondiagnostic. In the fourth patient, both TCB and FNA were diagnostic for a reactive lymph node but FNB was nondiagnostic. In the fifth and sixth patients, TCB, FNB and FNA of a mediastinal lymph node and pan-

Table 1 Comparison between initial uses of randomized core biopsy needles.

	FNB (n=41)	TCB (n=37)	P value
Age			
Mean ± SD	56.93 ± 16.33	59.86 ± 15.79	0.42
Gender, (n, %)	24 (59)	15 (41)	0.17
Indication for biopsy			
Liver biopsy	5 (12)	8 (22)	
Mesenchymal tumor	9 (22)	4 (11)	
Chronic or autoimmune pancreatitis	5 (12)	2 (5)	
NHL or sarcoidosis	5 (12)	6 (16)	0.32
Non-diagnostic FNA	1 (3)	4 (11)	
Solid tumor or mass	16 (39)	13 (35)	
Site of biopsy			
Pancreatic head/uncinate	4 (10)	5 (13)	
Pancreatic neck/body/tail	7 (17)	5 (13)	
Left lobe liver	7 (17)	8 (22)	
Gastric wall/mass	7 (17)	5 (13)	0.99
Esophageal wall	1 (3)	1 (4)	
Posterior mediastinal node/mass	5 (12)	5 (13)	
Abdominal node/mass	10 (24)	8 (22)	
Size of mass (mm)			
Mean ± SD	43.7 ± 26.7	43.0 ± 17.9	0.89
No mass	10 (24)	10 (27)	
Number of passes			
Mean ± SD	2.07 ± 0.72	2.14 ± 0.95	0.71
Median (range)	2 (1 – 3)	2 (0 – 3)	
Site of puncture			
Transesophageal	7 (17)	6 (16)	0.85
Transgastric	30 (73)	25 (71)	
Transduodenal	4 (10)	5 (13)	
Technical success initial needle (n,%)			
First pass	39/41 (95)	29/37 (78)	0.04
Second pass	31/33 (94)	25/27 (93)	1.0
Third pass	10/11 (91)	19/21 (90)	1.0
Overall	80/85 (94)	73/85 (86)	0.12
Diagnostic histology (n,%)	35/41 (85)	21/37 (57)	0.006
Diagnostic accuracy (n, %)¹	35/40 (88)	23/37 (62)	0.02
Diagnostic Attempted Immunohistochemistry	24/26 (92)	9/10 (90)	1.0
Overall Specimen Length (mm)			
Mean ± SD	19.4 ± 14.1	4.3 ± 4.5	0.001
Median (range)	15 (3 – 60)	3 (0 – 14)	
Complete Portal Triads			
Number of Patients	5	8	..
Mean ± SD	10.4 ± 4.7	1.3 ± 1.9	0.0004

Abbreviations: FNB, fine needle biopsy; NHL, non-Hodgkins lymphoma; SD, standard deviation; TCB, Tru-Cut biopsy.
¹ Diagnostic Accuracy for FNB group calculated out of 40 patients. One patient lost to follow up and final diagnosis was unconfirmed.

Table 2 Comparison of technical success and diagnostic histology by puncture site for randomized core biopsy needles.

	FNB	TCB	P value
Site of puncture (n, %)			
Transesophageal	7/41 (17)	6/37 (16)	0.85
Transgastric	30/41 (73)	25/37 (71)	
Transduodenal	4/41 (10)	5/37 (13)	
Technical success (n, %)			
Transesophageal	16/16 (100)	16/16 (100)	1.0
Transgastric	59/64 (92)	51/62 (82)	0.11
Transduodenal	5/5 (100)	1/7 (14)	0.02
Diagnostic histology (n, %)			
Transesophageal	5/7 (71)	5/6 (83)	1.0
Transgastric	26/30 (87)	15/25 (56)	0.03
Transduodenal	4/4 (100)	1/5 (20)	0.047

Abbreviations: FNB, fine needle biopsy; TCB, Tru-Cut biopsy.

creatic head mass were all nondiagnostic. In the final patient, TCB of an antral subepithelial mass was nondiagnostic but FNB and FNA both showed acinar epithelium consistent with a pancreatic rest.

All patients were followed for a minimum of 6 months. The prevalence of adverse events related to the FNB needle malfunction (1/41; 3%) was similar to TCB needle malfunction (2/37; 5%; *P*=0.6; [Table 5](#)). In one patient with suspected type 2 autoimmune pancreatitis undergoing FNB of the tail of the pancreas, the needle would not retract into the sheath (likely from elevator deflection of the needle into a fibrotic gland) after the first attempted biopsy ([Fig. 1 a – d](#)). The endoscope and unretracted needle were removed together from the pancreas and out of the patient. Immediate reinsertion of the echoendoscope demonstrated retroperitoneal hemorrhage in the left upper quadrant which was confirmed by CT scan the same day ([Fig. 1 b – d](#)). The patient had mild shoulder pain and was discharged less

	Initial FNB (n = 41)	Initial TCB (n = 37)	P value
Crossover required to other needle	1 (2.4)	24 (65)	0.0001
Technical success of crossover needle (n, %)			
First pass	0/1 (0)	24/24 (100)	
Second pass	0/1 (0)	11/11 (100)	
Third pass	0/1 (0)	6/6 (100)	
Overall	0/1 (0)	41/41 (100)	
Diagnostic histology (n, %)	0 (0)	19/24 (79)	
Diagnostic Attempted Immunohistochemistry	0 (0)	12/13 (92)	
Overall Specimen Length (mm)			
Mean ± SD	0	14.5 ± 9.9	
Liver biopsy portal tracts			
Number performed	0	5	
Complete portal tracts (Mean ± SD)		4.6 ± 3.4	
Partial portal tracts (Mean ± SD)		3 ± 2.24	

Abbreviations: FNB, Fine needle biopsy; TCB, Tru-Cut biopsy.

Table 3 Technical success and diagnostic yield of after crossover core biopsy required.

Diagnosis by site biopsied	FNB (n = 41)	TCB (n = 37)
Abdominal node/mass	Left adrenal (2)	Left adrenal (4)
	Metastatic HCC (1)	Metastatic NSCLC (1)
	Metastatic NSCLC (1)	Metastatic SCCA (1)
		Benign adrenal (2)
	Portahepatis lymph node (5)	Portahepatis lymph node (3)
	Metastatic GIST (1)	NHL (2)
	NHL (1)	Metastatic duodenal cancer (1)
	Granulomatous disease (2)	
	Metastatic SCLS (1)	
	Retroperitoneal mass (3)	Celiac lymph node (1)
	Metastatic thymoma (1)	Metastatic ovarian cancer (1)
	NHL (1)	
	Postoperative fat necrosis (1)	
Pancreatic head/uncinate	PDAC (3)	PDAC (2)
		CP (1)
		PET (1)
		NHL (1)
Pancreatic neck/body/tail	PDAC (2)	PDAC (2)
	CP (3)	CP (1)
	AIP (1)	AIP (1)
	Normal pancreas	RCC (1)
Left lobe liver	NASH without fibrosis (3)	Nonspecific hepatitis (3)
	Steatosis (1)	NASH without fibrosis (2)
	Normal liver (1)	NASH with early fibrosis (1)
	Metastatic breast cancer (1)	NASH with cirrhosis (1)
	Unknown (1)	Biliary cirrhosis (1)
Gastric wall/mass	Leiomyoma (5)	GIST (2)
	GIST (2)	Leiomyoma (1)
		NHL (1)
		Pancreatic rest (1)
Posterior mediastinal lymph node or mass	Mediastinal mass (4)	Subcarinal node (5)
	NHL (1)	Reactive node (3)
	NSCLC (1)	NHL (2)
	Suggestive of NHL (1)	Metastatic NSCLC (1)
	AML (1)	
	Paraesophageal node (2)	
	Metastatic melanoma (1)	
	Unknown (1)	
Esophageal wall	Leiomyoma (1)	Leiomyoma (1)

Table 4 Final clinical diagnoses in the FNB and TCB groups by site biopsied.

Abbreviations: FNB, fine needle biopsy; TCB, Tru-Cut biopsy; HCC, hepatocellular carcinoma; NSCLC, non-small cell lung cancer; GIST, gastrointestinal stromal tumor; SCLC, small cell lung cancer; NHL, non-Hodgkin's lymphoma; SCCA, squamous cell carcinoma; PDAC, pancreatic ductal adenocarcinoma; CP, chronic pancreatitis; PET, pancreatic endocrine tumor; AIP, autoimmune pancreatitis; RCC, renal cell carcinoma; NASH, nonalcoholic steatohepatitis.

Table 5 Complications between initial use of randomized fine-needle and Tru-Cut biopsy needles.

	FNB (n=41)	TCB (n=37)	P value
Related to needle (n, %)	1 (3)	2 (5)	0.60
Overall at 24 hours (n, %)	3 (8)	3 (8)	
Abdominal pain	1 (3)	2 (5)	
Melena	0 (0)	1 (4)	1.0
Retroperitoneal bleeding	1 (3)	0 (0)	
Nausea/vomiting	1 (3)	0 (0)	
Overall at 2–30 days, (n, %)	2 (5)	3 (8)	
Abdominal pain	0 (0)	2 (4)	1.0
Melena	0 (0)	1 (4)	
Fever	1 (3)	1 (4)	
Nausea/vomiting	1 (3)	0 (0)	

Abbreviations: FNB, fine needle biopsy; TCB, Tru-cut biopsy.

than 24 hours later without requiring blood transfusion. Pathology from FNB demonstrated chronic pancreatitis without evidence of autoimmune pancreatitis. Two patients with TCB had adverse events related to the needle. In the first, the distal 2 cm of the needle broke off inside the patient during plunger depression of the needle during the first attempted transduodenal biopsy of a pancreatic head mass (► Fig. 2a–e). The residual needle fragment was not visible with white light endoscopy but was confirmed by repeat EUS and non-contrast CT. After surgical consultation, the patient was discharged to home. Six weeks later the patient underwent pancreatoduodenectomy for treatment of the pancreatic mass and removal of the needle fragment. Pathology from surgical resection confirmed chronic pancreatitis. The second patient with an adverse event related to the TCB needle had the sheath-needle assembly break off at the accessory channel

during biopsy of a pancreatic head mass. Pathology diagnosis from this first and only TCB pass as well as both crossover FNB biopsies demonstrated PET. The frequency of overall adverse events (needle malfunction and all others) were similar at 24 hours and 30 days ($P=1.0$ for both). All were classified as mild in severity [13]. Apart from the patient with retroperitoneal bleeding, all complications were managed successfully as outpatients and resolved within 48 hours.

Discussion

In the current study, we found that 19-gauge EUS-FNB (ProCore, Cook Medical Inc., Winston-Salem, NC; United States) provided a higher prevalence of diagnostic histology, accuracy and overall specimen length compared to 19-gauge EUS-TCB (Quick-Core, Cook Medical Inc., Winston-Salem, NC; United States) needle in patients with either a previously nondiagnostic FNA or a suspected clinical diagnosis that required histopathology. These results were achieved despite similar procedure indications, sites of transmural puncture and mean number of passes between the two groups. EUS-FNB was technically feasible in 94% of patients with diagnostic histology in 85%. These results are very similar to those recently published by Iglesias-Garcia et al. [12] who reported that EUS-FNB with a 19-gauge needle in 114 patients was technically feasible in 98% and adequate for full histological assessment in 89%. Therefore, procurement of histologic specimens with the TCB needle used in this study is not recommended. The 19-gauge EUS-TCB needle has a relatively stiff sheath which renders transduodenal biopsy very difficult [11,15]. For these reasons, some previous studies evaluating this needle have limited sampling to transesophageal or transgastric punctures [18, 19]. In fact, transgastric sampling with this needle appears to in-

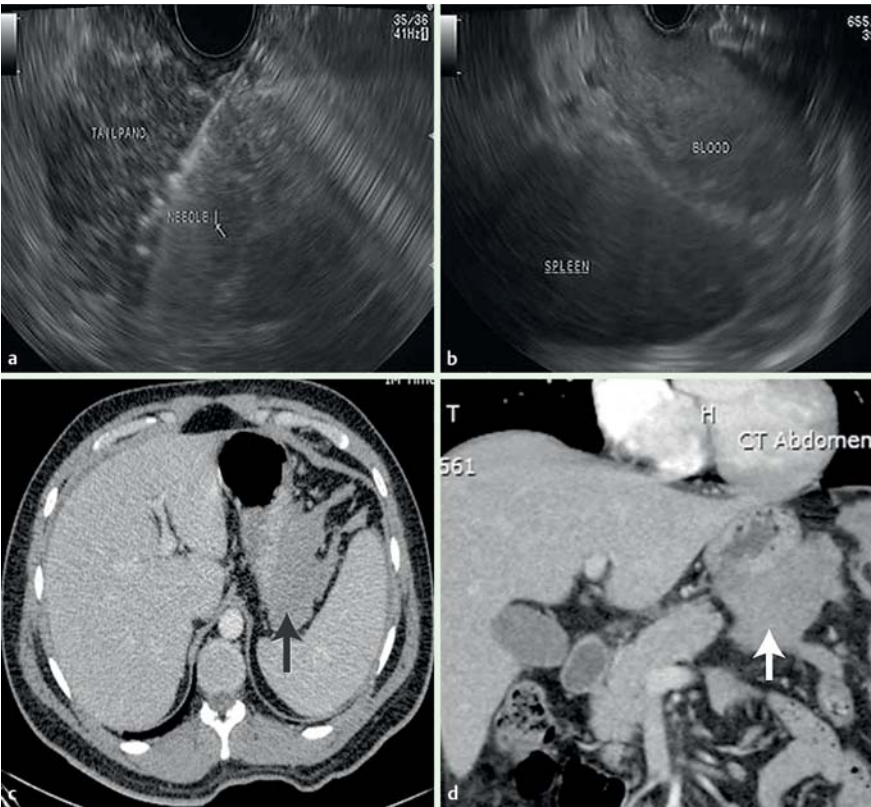

Fig. 1 Endoscopic ultrasound fine needle biopsy with a 19-gauge needle (ProCore; Cook Medical Inc, Winston-Salem, North Carolina, United States) of the tail of the pancreas in a 27-year-old male with suspected type 2 autoimmune chronic pancreatitis. **a** The needle is seen within the pancreatic parenchyma. After the initial biopsy, the needle would not retract into the sheath. The endoscope and the unretracted needle were removed together from the pancreas and out of the patient. **b** Linear endoscopic ultrasound view immediately after removal of the endoscope and unretracted needle. A retroperitoneal hemorrhage in the left upper quadrant between the spleen and the stomach is noted. **c** Axial CT scan demonstrating retroperitoneal hemorrhage. **d** Coronal CT scan demonstrating retroperitoneal hemorrhage.

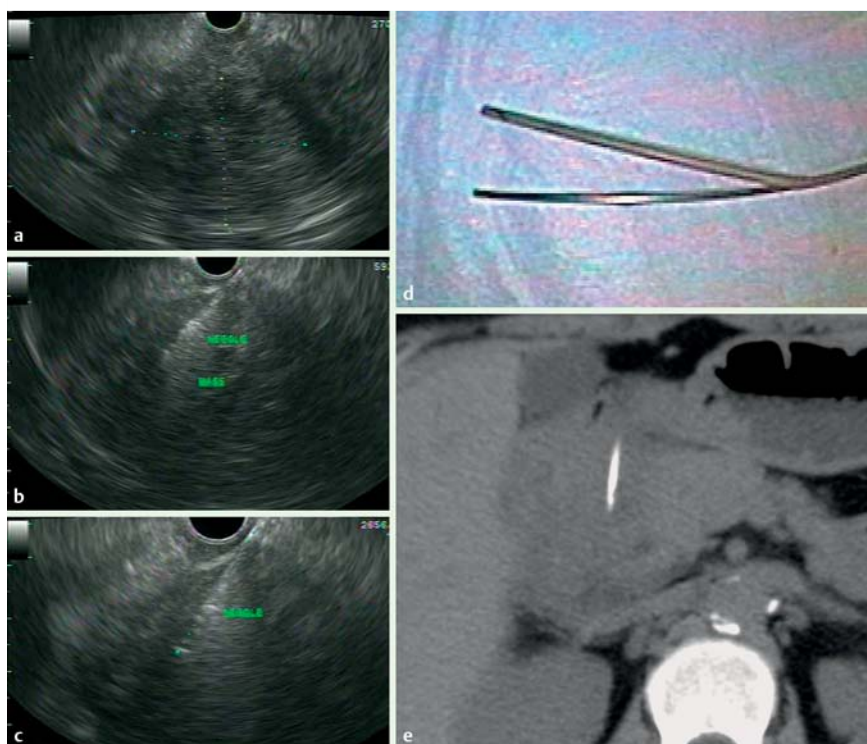

Fig. 2 EUS. **a** Linear endoscopic ultrasound demonstrating a 6 x 5 cm hypoechoic, well defined mass in the head of the pancreas. **b** Endoscopic ultrasound with Tru-Cut biopsy using a 19-gauge needle (Quick-Core; Cook Medical, Inc.; Winston-Salem, North Carolina, United States) of the pancreatic head mass. **c** Endoscopic ultrasound exam after needle fracture showing 2.7 cm of the needle within the pancreatic head. **d** Picture of the fractured needle protruding through the sheath. **e** Non-contrast axial CT demonstrating the fractured needle within the pancreatic head. After surgical consultation, the patient did not require hospitalization. The needle was removed uneventfully during pancreatoduodenectomy six weeks later. Pathology demonstrated chronic pancreatitis without malignancy.

crease diagnostic yield compared to biopsies obtained from other sites including the duodenum [10]. The novel 19-gauge FNB needle used in the current study, however was recently reported to be feasible in 33/35 (94%) of consecutive transduodenal biopsies. Similarly, we found that EUS-FNB through the duodenum was technically successful in all five attempted biopsies and yielded diagnostic histology in all four patients which translated to a higher technical success and diagnostic yield of transduodenal biopsy compared to TCB. Recently, Varadarajulu et al [20] found that transduodenal biopsy using a flexible 19-gauge needle (Boston-Scientific, Natick MA; United States) was technically feasible in all 32 patients attempted and a core specimen and histologic sample acquired in most patients. Whether this new flexible needle offers any advantage over the FNB needle used in our study is unknown and merits investigation.

EUS-guided biopsy with a 19-gauge needle has generally been considered safe with a reported adverse event rate of 2%–4% for TCB [3–10]. In the largest prospective series to date (n=247) with 19-gauge EUS-TCB, Thomas et al. reported adverse event rate of 2.4% [10], in the largest prospective study to date (n=114) with a 19-gauge FNB needle, Iglesias-Garcia et al. [12] reported no adverse events. In our study, adverse events at 30 days from EUS-TCB (n=37) and EUS-FNB (n=41) were 8% and 5%, respectively and statistically similar between the two groups. Hospital admission was required for only one patient for 23 hours for a self-limited retroperitoneal hemorrhage after EUS-FNB of the tail of the pancreas for suspected autoimmune pancreatitis. In another patient undergoing transduodenal TCB of the pancreatic head, fracture of the needle occurred during depression of the plunger. Factors contributing to this adverse event included: the long position of the endoscope, difficult plunger depression, slight elevator use and acute angle of the needle into the pancreatic head. The patient was discharged after endoscopy and the needle was removed uneventfully during surgery six weeks later. To our knowledge these two adverse events (retroperitoneal he-

morrhage and needle fracture) after 19-gauge core biopsy have not been reported to date.

Our study employed a prospective, randomized design with a single pathologist at each institution to assess the diagnostic accuracy and technical yield of these two needles. Nevertheless results of our study are limited due to inclusion of patients who only required histologic diagnoses or previously nondiagnostic cytology samples. Therefore results of cytology samples acquired by these two groups were not assessed and may not be compared. In addition, the criteria utilized for real-time determination of adequate histology is somewhat subjective. Measurements of specimen length may have varied among the operators or been compromised by the amount of blood present within the acquired specimen. Despite these limitations we believed that pre-set criteria were important to determine when specimens were adequate and no additional biopsies were required.

In conclusion, EUS-FNB specimens from a 19-gauge needle have a higher prevalence of diagnostic histology, accuracy and specimen length but similar overall technical success and rate of adverse events compared to the 19-gauge EUS-TCB needle. Therefore, procurement of histologic specimens with the TCB needle used in this study is not recommended. Future studies evaluating the diagnostic histology and accuracy of the 19-gauge FNB needle to a new flexible 19-gauge needle are warranted.

Competing interests: None

Institutions

¹ Department of Gastroenterology, Indiana University Health Medical Center, Indianapolis, Indiana, United States

² Department of Pathology, Indiana University Health Medical Center, Indianapolis, Indiana, United States

³ Department of Gastroenterology, Johns Hopkins University School of Medicine, Baltimore, Maryland, United States

⁴ The Sol Goldman Pancreatic Cancer Research Center, Department of Pathology Johns Hopkins University School of Medicine, Baltimore, Maryland, United States

Acknowledgments



Grant support: NIH P30 CA006973 to RHH; Author contribution conception and design (CMC, JD); Analysis and interpretation of the data (JD, JL, MAH, MIC, RHH, RHH); Drafting of the article (JD); Critical revision of the article for important intellectual content (JL, MAH, MIC, RHH, MAK); Final approval of the article (JD, CMC, JL, MAH, MIC, AS, RHH, AAM, MAK).

References

- 1 Erickson RA. EUS-guided FNA. *Gastrointest Endosc* 2004; 60: 267–279
- 2 Wiersema MJ, Levy MJ, Harewood GC et al. Initial experience with EUS-guided Trucut needle biopsies of perigastric organs. *Gastrointest Endosc* 2002; 56: 275–278
- 3 Levy MJ, Jondal ML, Clain J et al. Preliminary experience with an EUS-guided trucut biopsy needle compared with EUS-guided FNA. *Gastrointest Endosc* 2003; 57: 101–106
- 4 Varadarajulu S, Fraig M, Schmulewitz N et al. Comparison of EUS-guided 19-gauge Trucut needle biopsy with EUS-guided fine-needle aspiration. *Endoscopy* 2004; 36: 397–401
- 5 Gines A, Wiersema MJ, Clain JE et al. Prospective study of a Trucut needle for performing EUS-guided biopsy with EUS-guided FNA rescue. *Gastrointest Endosc* 2005; 62: 597–601
- 6 Larghi A, Verna EC, Stavropoulos SN et al. EUS-guided trucut needle biopsies in patients with solid pancreatic masses: a prospective study. *Gastrointest Endosc* 2004; 59: 185–190
- 7 Itoi T, Itokawa F, Sofuni A et al. Puncture of solid pancreatic tumors guided by endoscopic ultrasonography: a pilot study series comparing Trucut and 19-gauge and 22-gauge aspiration needles. *Endoscopy* 2005; 37: 362–366
- 8 Fernandez-Esparrach G, Sendino O, Sole M et al. Endoscopic ultrasound-guided fine-needle aspiration and trucut biopsy in the diagnosis of gastric stromal tumors: a randomized crossover study. *Endoscopy* 2010; 42: 292–299
- 9 Wahnschaffe U, Ullrich R, Mayerle J et al. EUS-guided Trucut needle biopsies as first-line diagnostic method for patients with intestinal or extraintestinal mass lesions. *Surg Endosc* 2009; 23: 2351–2355
- 10 Thomas T, Kaye PV, Ragunath K et al. Efficacy, safety, and predictive factors for a positive yield of EUS-guided Trucut biopsy: a large tertiary referral center experience. *Am J Gastroenterol* 2009; 104: 584–591
- 11 Sakamoto H, Kitano M, Ko maki T et al. Prospective comparative study of the EUS guided 25-gauge FNA needle with the 19-gauge Trucut needle and 22-gauge FNA needle in patients with solid pancreatic masses. *J Gastroenterol Hepatol* 2009; 24: 384–390
- 12 Iglesias-Garcia J, Poley JW, Larghi A et al. Feasibility and yield of a new EUS histology needle: results from a multicenter, pooled, cohort study. *Gastrointest Endosc* 2011; 73: 1189–1196
- 13 Czaja AJ, Carpenter HA. Optimizing diagnosis from the medical liver biopsy. *Clin Gastroenterol Hepatol* 2007; 5: 898–907
- 14 Bravo AA, Sheth SG, Chopra S. Liver biopsy. *N Engl J Med* 2001; 344: 495–500
- 15 DeWitt J, Emerson RE, Sherman S et al. Endoscopic ultrasound-guided Trucut biopsy of gastrointestinal mesenchymal tumor. *Surg Endosc* 2011; 25: 2192–2202
- 16 Cotton PB, Eisen GM, Asbakken L et al. A lexicon for endoscopic adverse events: report of an ASGE workshop. *Gastrointest Endosc* 2010; 71: 446–454
- 17 Saftoiu A, Vilman P, Guldhammer Skov B et al. Endoscopic ultrasound (EUS)-guided Trucut biopsy adds significant information to EUS-guided fine-needle aspiration in selected patients: a prospective study. *Scand J Gastroenterol* 2007; 42: 117–125
- 18 Storch I, Jorda M, Thurer R et al. Advantage of EUS Trucut biopsy combined with fine-needle aspiration without immediate on-site cytopathologic examination. *Gastrointest Endosc* 2006; 64: 505–511
- 19 Shah SM, Ribeiro A, Levi J et al. EUS-guided fine needle aspiration with and without trucut biopsy of pancreatic masses. *JOP* 2008; 9: 422–430
- 20 Varadarajulu S, Bang JY, Hebert-Magee S. Assessment of the technical performance of the flexible 19-gauge EUS-FNA needle. *Gastrointest Endosc* 2012; 76: 336–343