# Transpapillary drainage has no added benefit on treatment outcomes in patients undergoing EUS-guided transmural drainage of pancreatic pseudocysts: a large multicenter study

Dennis Yang<sup>1</sup>, Sunil Amin<sup>1</sup>, Susana Gonzalez<sup>1</sup>, Daniel Mullady<sup>2</sup>, Stephen Hasak<sup>2</sup>, Srinivas Gaddam<sup>2</sup>, Steven A. Edmundowicz<sup>2</sup>, Mark A. Gromski<sup>3</sup>, John M. DeWitt<sup>3</sup>, Mohamad El Zein<sup>4</sup>, Mouen A. Khashab<sup>4</sup>, Andrew Y. Wang<sup>5</sup>, Jonathan P. Gaspar<sup>5</sup>, Dushant S. Uppal<sup>5</sup>, Satish Nagula<sup>6</sup>, Samir Kapadia<sup>6</sup>, Jonathan M. Buscaglia<sup>6</sup>, Juan Carlos Bucobo<sup>6</sup>, Alex Schlachterman<sup>7</sup>, Mihir S. Wagh<sup>7</sup>, Peter V. Draganov<sup>7</sup>, Min Kyu Jung<sup>8</sup>, Tyler Stevens<sup>8</sup>, John J. Vargo<sup>8</sup>, Harshit S. Khara<sup>9</sup>, Mustafa Huseini<sup>9</sup>, David L. Diehl<sup>9</sup>, Rajesh N. Keswani<sup>10</sup>, Ryan Law<sup>10</sup>, Srinadh Komanduri<sup>10</sup>, Patrick S. Yachimski<sup>11</sup>, Tomas DaVee<sup>11</sup>, Anoop Prabhu<sup>12</sup>, Robert T. Lapp<sup>12</sup>, Richard S. Kwon<sup>12</sup>, Rabindra R. Watson<sup>13</sup>, Adam J. Goodman<sup>14</sup>, Natasha Chhabra<sup>14</sup>, Wallace J. Wang<sup>15</sup>, Petros Benias<sup>15</sup>, David L. Carr-Locke<sup>15</sup>, Christopher J. DiMaio<sup>1</sup>

<sup>&</sup>lt;sup>1</sup>Division of Gastroenterology, Icahn School of Medicine at Mount Sinai, New York, NY

<sup>&</sup>lt;sup>2</sup>Division of Gastroenterology, Washington University School of Medicine, St Louis, MO

<sup>3</sup>Division of Gastroenterology, Indiana University School of Medicine, Indianapolis, IN

<sup>&</sup>lt;sup>4</sup>Division of Gastroenterology and Hepatology, Johns Hopkins Hospital, Baltimore, MD

<sup>&</sup>lt;sup>5</sup>Division of Gastroenterology and Hepatology, University of Virginia Health System, Charlottesville, VA

<sup>&</sup>lt;sup>6</sup>Division of Gastroenterology and Hepatology, Stony Brook University School of Medicine, Stony Brook, NY

<sup>&</sup>lt;sup>7</sup>Division of Gastroenterology, University of Florida, Gainesville, FL

<sup>&</sup>lt;sup>8</sup>Department of Gastroenterology and Hepatology, Digestive Disease Institute, Cleveland Clinic, Cleveland, OH

<sup>&</sup>lt;sup>9</sup>Department of Gastroenterology and Nutrition, Geisinger Medical Center, Danville, PA

<sup>&</sup>lt;sup>10</sup>Division of Gastroenterology and Hepatology, Northwestern University Feinberg School of Medicine, Chicago, IL

<sup>&</sup>lt;sup>11</sup>Division of Gastroenterology, Hepatology and Nutrition, Vanderbilt University Medical Center, Nashville, TN

<sup>&</sup>lt;sup>12</sup>Division of Gastroenterology, University of Michigan Medical School, Ann Arbor, MI

<sup>&</sup>lt;sup>13</sup>Division of Digestive Diseases, University of California at Los Angeles School of Medicine, Los Angeles, CA

<sup>&</sup>lt;sup>14</sup>Division of Gastroenterology, New York University School of Medicine, New York, NY

Yang et al 2

<sup>15</sup>Division of Digestive Diseases, Beth Israel Medical Center, New York, NY

Running Title: Transpapillary drainage has no added benefit to EUS-guided transmural drainage of pancreatic pseudocysts

**Authors contributions:** D. Yang, S. Amin, and C.J. DiMaio performed the literature search, conception and design, drafting of the article. All authors were involved in the analysis and interpretation of the data, critical revision and final approval of the article.

# **Conflict of Interest Disclosure:**

A.Y. Wang receives research funding from Cook Medical. S.A. Edmundowicz is a consultant for Olympus America, Boston Scientific and receives research funding from Boston Scientific. M.A. Khashab is a consultant for Boston Scientific. P.S. Yachimski is a consultant for Boston Scientific. R.N. Keswani is a consultant for Boston Scientific and Cook Medical. J.J. Vargo is a consultant for Covidien. T. Stevens is a consultant for Boston Scientific. C.J. DiMaio is a consultant for Boston Scientific. All other authors disclosed no financial relationships relevant to this publication.

## **Correspondence:**

Christopher J. DiMaio, MD

Dr. Henry D. Janowitz Division of Gastroenterology

Icahn School of Medicine at Mount Sinai

One Gustave L. Levy Place, Box 1069

New York, NY 10029

(212) 241-7535

Christopher.DiMaio@mountsinai.org

#### **ABSTRACT**

Background and Aims: The need for transpapillary drainage (TP) in patients undergoing transmural drainage (TM) of pancreatic fluid collections (PFC) remains unclear. The aims of this study were to compare treatment outcomes between patients with pancreatic pseudocysts undergoing TM versus combined (TM and TP) drainage (CD) and to identify predictors of symptomatic and radiologic resolution. **Methods:** Retrospective review of 375 consecutive patients with PFC who underwent endoscopic ultrasound (EUS)-guided TM from 2008 to 2014 at 15 academic centers in the United States. Main outcome measures included TM and CD technical success, treatment outcomes (symptomatic and radiologic resolution) at follow-up, and predictors of treatment outcomes on logistic regression. **Results:** A total of 375 patients underwent EUS-guided TM drainage of a PFC, of which 174 were pseudocysts. TM alone was performed in 95 (55%) and CD in 79 (45%) pseudocysts. Technical success: TM 92(97%) versus CD 35(44%) (P=0.0001). There was no difference in adverse events between the TM (15%) and CD (14%) cohorts (P=0.23). Median long-term (LT) follow-up after transmural stent removal was 324 days (interquartile range, 72-493 days) for TM and 201 days (interquartile range: 150-493 days) (P=0.37). There was no difference in LT symptomatic resolution (TM: 69% vs CD: 62%, P=0.61) or LT radiologic resolution (TM: 71% vs CD: 67%, P=0.79). TP attempt was negatively associated with LT radiologic resolution of pseudocyst (OR, 0.11; 95% CI, 0.02-0.8; P=0.03). Conclusions: TP has no benefit on treatment outcomes in patients undergoing EUSguided TM of pancreatic pseudocysts and negatively impacts long-term resolution of PFC.

## INTRODUCTION

Pancreatic fluid collections (PFCs) due to pancreatic duct (PD) disruption can develop as a consequence of acute or chronic pancreatitis, pancreatic surgery, and trauma [1-3]. Pancreatic pseudocysts are a type of PFC characterized by a well-encapsulated fluid collection with minimal to no necrotic debris. Although pseudocysts develop in up to 20% of cases of acute pancreatitis, most of these resolve spontaneously [4]. Treatment is warranted in the setting of persistent symptoms or adverse events. Symptoms, including abdominal pain, early satiety, jaundice, or weight loss, are often due to luminal (gastric or duodenal) and/or biliary obstruction. Pseudocyst superinfection can lead to abscess formation and thus represents an absolute indication for drainage [5].

Endoscopic transmural drainage (TM) has become the first-line therapy for symptomatic pancreatic pseudocysts given its similar efficacy, shorter recovery times, fewer adverse events and improved cost-effectiveness when compared with surgical cystogastrostomy [6]. This technique involves the creation of a communication between the pseudocyst and the gastroduodenal lumen (cystogastrostomy or cystoduodenostomy), allowing the internal drainage and collapse of the pseudocyst [7]. With technical advances in endoscopy, conventional endoscopic drainage has largely been replaced with endoscopic ultrasound (EUS)-guided TM drainage, as the latter is associated with higher technical success and fewer adverse event rates, especially in the absence of a visible endoscopic bulge [8,9].

The role of transpapillary drainage (TP) in patients with pancreatic pseudocysts undergoing TM remains unclear. Theoretically, TP through the placement of a PD endoprosthesis across the site of a leak/disruption may facilitate healing by bypassing the defect and allowing direct flow of the pancreatic secretions into the duodenum. However, the current

data on combined transmural and transpapillary drainage (CD) is scarce and inconsistent. Hookey and colleagues performed endoscopic drainage of PFC in 116 patients and reported no significant difference in clinical success rates between patients who underwent TM alone (90.6%) in comparison with those who underwent CD (82.9%). Furthermore, a higher recurrence rate was observed in patients with PFC drained by a combined approach (26.8%) versus TM only (8.3%; p=0.015) [10]. On the contrary, in a separate retrospective study of PFC drainage, Trevino et al reported that patients who underwent a combined approach (TM and TP with bridging PD stent) were more likely to have treatment success than patients who did not undergo PD stenting during TM drainage (97.5% vs 80%; adjusted risk ratio [RR] =1.14; 95% confidence interval [CI], 1.01-1.29; p=0.036) [11].

The primary aim of this multicenter, retrospective study was to compare treatment outcomes in patients with pancreatic pseudocysts who underwent EUS-guided TM alone versus CD. A secondary objective was to identify factors associated with successful clinical outcomes in the endoscopic management of pseudocysts.

## **METHODS**

This multi-center retrospective study included all consecutive patients ≥ 18 years old who underwent attempted EUS-guided PFC drainage at 15 academic tertiary referral centers in the United States between January 2008 and September 2014. Patients were identified through prospectively maintained endoscopic databases and chart review. All data were extracted and compiled into a central database. Informed procedural consents were obtained from all patients. This study was approved by the institutional review board for human research at each of the participating institutions. All endoscopic procedures were performed according to the ASGE

practice guideline recommendations on antibiotic prophylaxis and management of antithrombotic agents and coagulopathy [12, 13].

Data collection was separated into 3 categories: baseline, procedural, and postprocedural data. Baseline data of interest included patient demographics, etiology of pancreatitis, presence of chronic pancreatitis, characteristics of PFC, and findings on index imaging before drainage. Procedure-related data included technical aspects for both TM and TP drainage. Relevant EUS-guided TM data included method of cystoenterostomy tract creation, route of drainage, placement of nasocystic drain, and type and number of transmural stent(s) used. Endoscopic retrograde pancreatography (ERP) data included findings on pancreatogram and type of ERP intervention performed when applicable. All procedure-related adverse events were reviewed. Postprocedure data included duration of follow-up, need for additional intervention(s), and treatment outcomes.

# **Definitions**

PFCs were classified as per the revised Atlanta classification as acute peripancreatic fluid collection (APFC), pseudocysts, acute necrotic collection (ANC) or walled-off necrosis (WON) [14]. Adverse events were assessed based on previously established criteria by the American Society of Gastrointestinal Endoscopy (ASGE) [15]. Patients were divided into 2 groups: TM alone versus CD. Patients in the TM group underwent EUS-guided TM only whereas those in the CD group underwent ERP with attempted TP in addition to TM (Figure 1). *TM technical success* was defined as successful placement of a minimum of one transmural stent during PFC drainage. *TP technical success* was defined as completion of the intended diagnostic and/or therapeutic ERP. *CD technical success* constituted both TM and TP technical success. Symptom resolution was defined as the complete absence of any symptoms, including pain, gastric outlet obstruction,

biliary obstruction, and/or infection. Radiologic resolution was defined as the complete resolution of the pseudocyst on repeat imaging at the time of follow-up.

#### **Main Outcome Measures**

The primary aim of the study was to compare symptomatic and radiologic resolution of patients with pancreatic pseudocysts who underwent TM alone versus CD. A secondary aim was to identify potential clinical predictors of symptom, radiologic resolution of PFC and/or adverse events after endoscopic drainage.

# Follow-Up

Treatment outcome measures were evaluated at both short-term (ST) and long-term (LT) follow-up. ST follow-up was defined as an interval of  $\geq 2$  weeks after transmural stent placement but before stent removal. LT follow-up was defined as a period  $\geq 2$  weeks after transmural stent removal.

# **Statistical Analysis**

Descriptive statistics were calculated for all demographic, imaging, and clinical variables and were reported as mean  $\pm$  standard deviation (SD), median with interquartile ranges (IQR), and/or as a proportion. Univariate analysis was performed by using the chi-square test and the Fisher exact test for categorical variables and the t test for continuous variables when indicated. Multivariate analysis was performed by using logistic regression to assess factors associated with symptom resolution, radiologic resolution of pseudocysts, and adverse events. The variables included in the logistic regression model were chosen based on statistical significance (cut-off P value of 0.2) on univariate analysis. All statistical analysis was performed with the SPSS

software v22 (IBM, SPSS Statistics, Armonk, NY). A *P* value less than 0.05 was considered statistically significant.

#### **RESULTS**

# **Patient Characteristics and Pancreatic Pseudocysts**

A total of 375 patients underwent EUS-guided transmural PFC drainage during the study period. Of these patients, 215 (mean age 52.7; 66.8% male) underwent TM whereas 161 (mean age 51.4; 64% male) had CD. A total of 289 patients were initially diagnosed with pseudocysts based on the timing of the PFC in relationship to the onset of acute pancreatitis and on index cross-sectional imaging characteristics. An additional 115 patients were excluded given the presence of solid debris seen at the time of EUS. The final analysis included 174 patients with pseudocysts, of which 95 and 79 underwent TM and CD drainage; respectively.

Baseline characteristics of patients with pseudocysts are summarized in table 1. There was no significant difference in patient age, gender, etiology of pancreatitis, or presence of chronic pancreatitis in patients who underwent TM versus CD. The median size of the pseudocysts was similar in patients who underwent TM drainage (9.0 cm; IQR, 7.3-12.3 cm) and CD (9.5 cm; IQR, 7.1-12.2 cm) (p=0.17). Overall, abdominal pain was the most common indication for pseudocyst drainage in both groups (90.5% in TM vs 86.1% in CD; p=0.47). Other indications included gastric outlet obstruction, biliary obstruction, and/or infection (Table 1). PD leak/disruption on index imaging was more commonly reported in patients who underwent CD (14/79; 17.7%) versus TM drainage (6/95; 6.3%) (p=0.03).

# **Technical parameters and Outcomes**

EUS-guided transmural drainage

The procedural technique of EUS-guided transmural drainage for patients who underwent TM versus CD drainage is summarized in Table 2. In both groups, a 19-gauge EUS needle was used for access and fistula creation via a transgastric or transduodenal approach in nearly all cases. There was no significant difference in the type of transmural stent(s) used for pseudocyst drainage between the 2 groups. The most common TM drainage intervention was placement of a median of two 10F (51.9% in TM vs 65.2% in CD; p=0.13) or two 7F stents (26% in TM vs 22.7% in CD; p=0.19). Overall, transmural stent(s) remained in place for a median of 96 and 95 days in the TM and CD drainage group, respectively (p=0.25). A nasocystic drain was placed in 5 (5.3%) patients who underwent TM and none in those who had CD (p=0.06)

# ERP-guided transpapillary drainage

Seventy nine patients with pseudocysts in the CD group underwent attempted ERP-guided TP (Figure 2). TP was performed during the same TM session in 31 cases. The median time interval between TM and TP in the remaining cases was 0 days (range; 0-34 days). Reasons for failed pancreatogram (n = 13) included inability to reach/identify the papilla (15.4%) or unsuccessful PD cannulation (61.4%). In those with a successful pancreatogram (n = 66; 83.5%), PD leak/disruption was reported in 47 (71.2%) patients. Other findings included PD stricture (31.8%) and pancreaticolithiasis (10.8%). A normal pancreatogram was only seen in 6 (9%) patients (Figure 2). A PD stent was placed in 50 (83.3%) patients, of which 47 (94%) were performed in the setting of a PD leak/disruption. Most PD stents inserted were either 7F (24/50; 48%) or 5F (23/50; 46%) in diameter. Overall, the PD stent was reported to traverse the defect in 17/47 (36.2%) of the cases (Figure 2). Other interventions performed during ERP included sphincterotomy (65%), sphincteroplasty (23.3%), and/or stone extraction (6.7%). Overall, stents remained in place for a median of 53 days (IQR: 32-88 days).

#### Outcomes

Technical success rate for EUS-guided transmural drainage was 96.8% (92/95) in TM and 98.7% (78/79) in CD (p=0.63) (Figure 3). Reasons for failure in the 3 patients from the TM group included inability to dilate the fistulous tract in 1, hypoxemia with termination of the procedure in 1, and failure to advance the stent in 1 patient. TM drainage was unsuccessful in 1 patient who underwent CD due to stent migration after deployment resulting in perforation. The migrated stent was removed followed by endoscopic closure of the gastric defect.

TP was attempted in 79 patients, of which a successful pancreatogram was achieved in 66 patients (Figure 3). The intended diagnostic and/or therapeutic intervention was completed in 36 patients (PD endoprosthesis failed to traverse a PD leak or disruption in 30 patients). Thus, the technical success rate for TP was 46% (36/79). Because CD technical success was defined as both TM and TP technical success, CD technical success was 44% (35/79). Overall, technical success rate of TM (96.8%) was significantly higher than for CD (44%) (p<0.0001).

# **Procedural Adverse Events**

Overall, adverse event rates were not significantly different between patients who underwent TM (14.7%) versus CD (13.9%) (p=1.0). Procedural adverse events for pseudocyst drainage are summarized in Table 3. Bleeding was managed with endoscopic hemostasis and blood transfusion (n = 4) or coil embolization by interventional radiology (n = 3). One patient in the CD group required urgent laparotomy due to perforation during ERP. Two cases of perforation during TM stent placement did not require any specific intervention whereas endoscopic removal of a migrated TM stent and gastric defect closure was performed in one patient who underwent CD. Two patients developed mild post-ERP pancreatitis, requiring only

intravenous fluids and symptomatic control. Pseudocyst drainage complicated by infection were managed by repeat endoscopic drainage with upsizing of TM stent(s) and nasocystic drain placement (n = 3) or CT-guided percutaneous drain placement (n = 2). One patient who underwent TM died from cardiopulmonary arrest after aspiration.

# **Treatment Outcomes and Follow-up**

The median ST follow-up was 52 (IQR, 36-86) days for TM and 54 (IQR, 38-71) days for CD (p=0.41). Complete symptomatic resolution at ST follow-up was reported in 42 (72.4%) patients who underwent TM drainage and 47 (67.1%) patients who had CD (odds ratio [OR], 1.28; 95% CI, 0.60-2.75; p=0.41) (Figure 4). Radiologic resolution of PFC at ST follow-up was also not significantly different after TM (48/72; 66.7%) or CD (41/68; 60.3%) (OR, 1.32; 95% CI, 0.67-2.63; p=0.48).

The median LT follow-up was 324 (IQR: 72-493) days for TM and 201 (150-438) days for CD (p=0.37). Similarly, there was no difference in symptomatic resolution (69% in TM vs 61.5% in CD) (OR, 1.39; 95% CI, 0.50-3.84; p=0.61) or radiologic resolution of PFC (71% in TM vs 66.7% in CD) (OR, 1.22; 95% CI, 0.43-3.46; p=0.79) between the 2 cohorts on LT follow-up (Figure 4). A subgroup analysis comparing patients with pseudocysts who underwent TM (n = 95) versus those who had a technically successful CD (n = 35) also failed to demonstrated any difference in symptom or radiologic resolution rates at ST and LT follow-up (data not shown). In aggregate, 32 (18.4%) and 104 (59.8%) patients were lost to ST and LT follow-up, respectively.

## Predictors of treatment outcomes and adverse events

Univariate and multivariate logistic regression was performed to identify predictors of adverse events, symptomatic and radiologic resolution on ST and LT follow-up. The factors included were age, gender, etiology of pancreatitis (other vs ETOH), chronic pancreatitis (yes vs no), indication for PFC drainage (present vs absent), type of pre-drainage index cross-sectional imaging (other vs CT), size of PFC, location of PFC (body/tail vs head), PD leak/disruption (yes vs no), and TP attempted (yes vs no).

On multivariate analysis, TP attempted was the only clinical variable negatively associated with LT radiologic resolution of PFC (OR, 0.11; 95% CI, 0.02-0.8; p=0.03) even after adjusting for other statistically significant variables (Table 4). Logistic regression showed absence of statistically significant predictors of ST symptomatic/radiologic resolution, LT symptomatic resolution, or adverse events (data not shown).

# **DISCUSSION**

Endoscopic transmural drainage has largely replaced surgery as the first-line therapy for the management of pancreatic pseudocysts due its comparable clinical efficacy, shorter post-procedural recovery time, lower costs and adverse event rates [6]. Published data on the role of concomitant transpapillary drainage (TP) in patients undergoing transmural drainage (TM) of pancreatic pseudocysts is limited and conflicting. In our current multicenter study, there was no difference in treatment outcomes or adverse event rates in patients who underwent EUS-guided TM alone compared with those undergoing a combined transmural and transpapillary approach (CD).

A prior single center retrospective study suggested that placement of a bridging PD stent across the ductal disruption favorably impacts treatment outcomes in patients undergoing TM of

PFC [11]. Patients who underwent PD stenting were significantly more likely to have treatment success than those who did not have a PD endoprosthesis (97.5% vs 80%; adjusted RR, 1.14; 95% CI, 1.01-1.29; p=0.036). However, in a subsequent larger study by the same authors of 211 patients undergoing PFC drainage, only type of PFC was a predictor of clinical outcomes [14]. Treatment success was more likely for patients with pseudocysts or abscess than necrosis (adjusted OR, 7.6; 95% CI, 2.9-20.1; p<0.0001). On the contrary, PD stent in patients undergoing TM of PFC was not found to be a predictor of treatment success (adjusted OR, 1.70; 95% CI, 0.56-5.14; p=0.34). The findings of the latter study are congruent with our results and those previously reported in the literature. Hookey and colleagues[10] evaluated clinical outcomes in 116 patients who underwent endoscopic drainage of PFC. In their study, there was no significant difference in the rate of clinical success between patients who underwent EUSguided TM (90.6%) compared with CD (82.9%). Indeed, there was actually a higher recurrence rate with a combined approach (26.8%) compared with TM alone (8.3%) (p=0.015). The authors stipulated that the addition of TP may potentially hinder the patency and maturation of the cystenterostomy fistula and thus limit the resolution of the PFCs [10]. This explanation may account for the negative association between attempting TP in patients who underwent CD and LT radiologic resolution in our study (OR, 0.11; 95% CI, 0.02-0.8; p=0.03).

In this study, EUS-guided TM was technically successful in over 96.8% of the patients with pseudocysts. This high technical success rate is comparable and in agreement to those previously reported [8-10, 14, 16-23]. On the contrary, the technical success of TP in patients who underwent CD was significantly lower (46%). Placement of a bridging stent across the PD disruption for TP has been correlated with improved treatment outcomes [24, 25]. In this study, 47 (71.2%) patients had a PD disruption/leak on pancreatogram; however, the PD stent bridged

the disruption/leak in only 17 (36%) of the patients; thereby, contributing to the overall low technical success rate of TP. The low technical success associated with placing a stent across the PD disruption/leak has been previously documented. In 2 separate studies, successful placement of a bridging PD stent across a disruption/leak was reported in the range of 40.2% for pseudocysts to as low as 17.5% for WON [11,16]. Cited reasons for failure include complete ductal disruption, inability to complete the ERP due to luminal obstruction, surgically altered anatomy, and/or failed PD cannulation [10, 11, 26]. Furthermore, as shown in a subgroup analysis in this study, even when a PD stent is successfully placed across the leak/disruption in patients who undergo CD, there was no difference in treatment outcomes when compared with patients who underwent TM alone. Thus, although there is a paucity of studies that have directly evaluated PD disruption and healing after TM alone, the positive clinical outcomes associated with PFC resolution and low recurrence rates would suggest this to be an effective treatment modality in most patients with PD disruption, including those with a disconnected pancreatic duct syndrome [27,28]. Altogether, the low technical success rate of TP, the well-recognized potential adverse events associated with ERP, and the absence of definitive improved treatment outcomes with a combined drainage approach, suggests that TP has no benefit in patients with pseudocysts undergoing endoscopic TM.

This study has several strengths. This is the largest multicenter experience on EUS-guided TM of pseudocysts reported to date. Second, patients with pseudocysts were identified based on established criteria and by the omission of patients with solid debris within the fluid collection on EUS [1]. Third, instead of using post-drainage PFC size as the only surrogate marker for treatment success, the main outcomes in this study were defined as the complete resolution of symptoms and radiographic findings on follow-up, presumably clinically more

relevant endpoints. Last, not only was treatment efficacy assessed immediately after endoscopic drainage, but long-term treatment effect was estimated by evaluating clinical outcomes after transmural stent removal (median 259 days; IQR: 113-429 days). This is a key point as ultimate therapeutic outcomes should be assessed once the prostheses are removed, thus signaling the true completion of therapy.

There are also limitations to this study. The study design was retrospective with its inherent limitations. Although baseline characteristics were similar between the 2 cohorts, PD leak/disruption on index imaging was more commonly seen in patients who underwent CD versus TM drainage. However, this difference between the 2 groups may be clinically insignificant as PD leak/disruption was not found to be a predictor of treatment outcomes in this study. Nonetheless, given the retrospective nature of this study, it remains unclear whether the association of CD with worse treatment outcomes when compared with TM alone was due to failure of TP or whether the need for TP in this cohort was a surrogate of more refractory disease. Future trials including patients with PD leak/disruption randomized to TM versus CD are needed to further define the significance of PD leak/disruption and mode of endoscopic drainage. Second, although the decision to proceed with TP was per the endoscopist's discretion and in some cases performed routinely in the management of pseudocysts; other potential reasons were not captured in this study. Furthermore, in aggregate, the rates of symptom and radiologic resolution (60.3%-72.4%) of pseudocysts after endoscopic drainage in this study appear to be lower than those reported in the literature, which range from 75% to 100% [18-26]. This discrepancy in outcomes can be in part accounted by the heterogeneous criteria used in defining treatment success, varied procedural techniques used, diverse patient populations and timing of the interventions among the prior studies, as well as our own use of very stringent

criteria for ST and LT follow-up and definitions of success. Overall, the results of this large multicenter study may be more generalizable than from those reported in prior single center studies. Another limitation to our study is that most cases of TM involved the use of plastic stents whereas there has been a recent shift toward the use of metal stents, including the lumen-apposing type [22]. In spite of this difference, there are no prospective comparative studies to date showing differences between metal and plastic stents for pseudocyst drainage. Another major limitation is that a significant portion of patients were lost to follow-up and thus the potential for selection bias. Most of the participating institutions in this study are tertiary referral centers and thus a large proportion of patients included in this study were lost to follow-up upon completion of the intervention. Last, although this represents the largest multicenter series on EUS-guided pseudocyst drainage, small sample size on subgroup analysis could have precluded the detection of any meaningful differences in outcomes. Hence, the lack of statistically significant difference may not necessarily exclude the possibility of clinically relevant differences.

In summary, this study demonstrated that TP may have no added benefit on treatment outcomes in patients undergoing EUS-guided TM of pancreatic pseudocysts. TP was technically unsuccessful in more than half of the patients who underwent CD and was negatively associated with pseudocyst resolution on follow-up. However, the lack of a statistically significant difference in outcomes between TM and CD does not immediately exclude potential clinically significant differences. As such, future larger, randomized controlled trials evaluating the role of bridging PD stent placement in patients with PD disruption/leak undergoing transmural pancreatic pseudocyst drainage are needed to corroborate these findings.

## **REFERENCES**

- Banks PA, Bollen TL, Dervenis C, et al. Classification of acute pancreatitis 2012: revision of the Atlanta classification and definitions by international consensus. Gut 2012; 62:102-111.
- 2. Baillie J. Pancreatic pseudocysts (part I). Gastrointest Endosc 2004; 59:873-879.
- 3. Kozerak RA. Endoscopic drainage of pancreatic pseudocysts. J Hepatobiliary Pancreat Surg 1997; 4:36-43.
- 4. Cui ML, Kim KH, Kim HG, et al. Incidence, risk factors and clinical course of pancreatic fluid collections in acute pancreatitis. Dig Dis Sci 2014;59:1055-1062.
- 5. Holt BA, Varadarajulu S. The endoscopic management of pancreatic pseudocysts (with videos). Gastrointest Endosc 2015; 81: 804-812.
- Varadarajulu S, Bang JY, Sutton BS, et al. Equal efficacy of endoscopic and surgical cystogastrostomy for pancreatic pseudocyst drainage in a randomized trial.
   Gastroenterology 2013; 145(3):583-590.
- Varadarajulu S, Rana SS, Bhasin DK. Endoscopic Therapy for Pancreatic Duct Leaks and Disruptions. Gastrointest Endosc Clin N Am 2013; 23:863-892.
- 8. Varadarajulu S, Christein JD, Tamhane A, et al. Prospective randomized trial comparing EUS and EGD for transmural drainage of pancreatic pseudocysts (with videos).

  Gastrointest Endosc 2008; 68:1102-1111.
- Park DH, Lee SS, Moon SH, et al. Endoscopic ultrasound-guided versus conventional transmural drainage for pancreatic pseudocysts: a prospective randomized trial.
   Endoscopy 2009; 41:842-848.

- 10. Hookey LC, Debroux S, Delhaye M, et al. Endoscopic drainage of pancreatic-fluid collections in 116 patients: a comparison of etiologies, drainage techniques, and outcomes. Gastrointest Endosc 2006; 63:635-643.
- 11. Trevino JM, Tamhane A, Varadarajulu S. Successful stenting in ductal disruption favorably impacts treatment outcomes in patients undergoing transmural drainage of peripancreatic fluid collections. J Gastroenterol Hepatol 2010; 25: 526-531.
- 12. ASGE Standards of Practice Committee, Khashab MA, Chithadi KV, et al. Antibiotic prophylaxis for GI endoscopy. Gastrointest Endosc 2015; 81:81-89.
- 13. ASGE Standards of Practice Committee, Anderson MA, Ben-Menachem T, et al. Management of antithrombotic agents for endoscopic procedures. Gastrointest Endosc 2009; 70:1060-1070.
- 14. Banks PA, Bollen TL, Dervenis C, et al. Classification of acute pancreatitis 2012: revision of the Atlanta classification and definitions by international consensus. Gut 2013; 62:102-111.
- 15. Cotton PB, Eisen GM, Aabakken L, et al. A lexicon for endoscopic adverse events: report of an ASGE workshop. Gastrointest Endosc 2010; 71:450-454.
- 16. Varadarajulu S, Bang JY, Phadnis MA, et al. Endoscopic Transmural Drainage of Peripancreatic Fluid Collections: Outcomes and Predictors of Treatment Success in 211 Consecutive Patients. J Gastrointest Surg 2011; 15:2080-2088.
- 17. Sanchez Cortes E, Maalak A, Le Moine O, et al. Endoscopic cystenterostomy of nonbulging pancreatic fluid collections. Gastrointest Endosc 2002; 56:380-386.

- 18. Krüger M, Schneider AS, Manns MP, et al. Endoscopic management of pancreatic pseudocysts or abscesses after an EUS-guided 1-step procedure for initial access.
  Gastrointest Endosc 2006; 63:409-416.
- 19. Lopes CV, Pesenti C, Bories E, et al. Endoscopic ultrasound-guided endoscopic transmural drainage of pancreatic pseudocysts. Arq Gastroenterol 2008; 45:17-21.
- 20. Antillon MR, Shah RJ, Steigmann G, et al. Single-step EUS-guided transmural drainage of simple and complicated pancreatic pseudocysts. Gastrointest Endosc 2006; 63:797-803.
- 21. Penn DE, Draganov PV, Wagh MS, et al. Prospective evaluation of the use of fully covered self-expanding metal stents for EUS-guided transmural drainage of pancreatic pseudocysts. Gastrointest Endosc 2012; 76:679-684.
- 22. Shah RJ, Shah JN, Waxman I, et al. Safety and Efficacy of Endoscopic Ultrasound-Guided Drainage of Pancreatic Fluid Collections With Lumen-Apposing Covered Self-Expanding Metal Stents. Clin Gastroenterol Hepatol 2015; 13:747-752.
- 23. Itoi T, Binmoeller KF, Shah J, et al. Clinical evaluation of a novel lumen-apposing metal stent for endosonography-guided pancreatic pseudocysts and gallbladder drainage (with videos). Gastrointest Endosc 2012; 75: 870-876.
- 24. Varadarajulu S, Noone TC, Tutuian R, et al. Predictors of outcome in pancreatic duct disruption managed by endoscopic transpapillary stent placement. Gastrointest Endosc 2005; 61:568-575.
- 25. Telford JJ, Farrell JJ, Saltzman JR, et al. Pancreatic stent placement for duct disruption.

  Gastrointest Endosc 2002; 56:18-24.

- 26. Shrode CW, Macdonough P, Gaidhane M, et al. Multimodality endoscopic treatment of pancreatic duct disruption with stenting and pseudocyst drainage: how efficacious is it? Dig Liv Dis 2013; 45: 129-133.
- 27. Arvanitakis M, Delhaye M, Bali MA, et al. Pancreatic fluid collections: a randomized controlled trial regarding stent removal after endoscopic transmural drainage.

  Gastrointest Endosc 2007; 65: 609-619.
- 28. Cahen D, Rauws E, Fockens P, et al. Endoscopic drainage of pancreatic pseudocysts: long-term outcome and procedural factors associated with safe and successful treatment. Endoscopy 2005; 37:977-983.

Table 1. Patient characteristics of patients with pseudocysts undergoing endoscopic drainage

	TM (n=95)	CD (n=79)	P value
Age, mean (SD), years	52.7 (15.7)	50.9 (14.6)	0.44
Males; n(%)	65 (68.4)	49 (62)	0.34
Etiology of Pancreatitis			
Alcohol; n(%)	29 (30.5)	32 (40.5)	0.20
Gallstones; n(%)	22 (23.2)	17 (21.5)	0.90
Idiopathic; n(%)	24 (25.3)	19 (24.1)	1.00
Other; n(%)	19 (21)	11 (13.9)	0.30
	45		
Presence of underlying chronic pancreatitis, n(%)	47 (49.5)	32 (40.5)	0.28
Size of drained PFC (cm); median (IQR)	9.0 (7.3-12.3)	9.5 (7.1-12.2)	0.17
PFC location			
Head; n(%)	22 (23.2)	22 (27.8)	0.49
Body; n(%)	57 (60)	48 (60.8)	1.00
Tail; n(%)	31 (32.6)	33 (41.8)	0.27
Indication for PFC drainage			
Pain; n(%)	86 (90.5)	68 (86.1)	0.47
Gastric outlet obstruction; n(%)	19 (20)	8 (10.1)	0.09
Biliary obstruction; n(%)	4 (4.2)	4 (5.1)	1.00
Infection; n(%)	8 (8.4)	14 (17.7)	0.07

Table 2. EUS-guided transmural drainage technique

Transmural Drainage Technique	TM (n=95)	CD (n=79)	P value
Type of EUS needle			
19-gauge; n(%)	90 (94.7)	69 (92)	0.11
22-gauge; n(%)	2 (2.1)	1 (1.3)	1.00
Unknown; n(%)	3 (3.2)	5 (6.3)	0.47
Access Route	7		
Trans-gastric; n(%)	84 (88.4)	70 (88.6)	1.00
Trans-duodenal; n(%)	6 (6.3)	5 (6.3)	1.00
Unspecified; n(%)	5 (5.3)	4 (5)	1.00
Dilation of transmural tract			
Mechanical dilation (Balloon/Bougie); n(%)	75 (78.9)	64 (81)	0.85
Electrocautery (needle knife/cystotome); n(%)	20 (21.1)	15 (19)	0.85
	<b>Y</b>		
Type of transmural stent(s)			
Plastic; n(%)	77 (81.1)	63 (79.7)	0.69
Metal; n(%)	11 (11.6)	16 (20.3)	0.14
Lumen-apposing metal stent; n(%)	3 (3.2)	0 (0)	0.25
Unspecified; n(%)	4 (4.1)	0 (0)	0.13
Duration of transmural stent(s); median (IQR) days	96 (52-123)	95 (49-158)	0.25
Nasocystic drain; n(%)	5 (5.3)	0 (0)	0.06

Table 3. Adverse Events

dverse Event TM drainage		CD drainage	P value	
Bleeding	5 (5.3)	2 (2.5)	0.46	
Perforation	2 (2.1)	3 (3.8)	0.66	
Infection	4 (4.2)	2 (2.5)	0.69	
Post-ERCP pancreatitis	NA	2 (2.5)		
Cardiopulmonary	1 (1.1)	0	1.00	
Death	1 (1.1)	0	1.00	
Other	1 (1.1)	2 (2.5)	0.59	
Overall	14/95 (14.7)	11/79 (13.9)	1.00	

Table 4. Clinical predictors of long-term (LT) radiologic resolution of PFC

Clinical Variable	Univariate analysis		Multivariate Analysis	
	OR (95% CI)	P value	OR (95% CI)	P value
Age	1.03 (0.99-1.08)	0.12	1.04 (0.99-1.10)	0.14
Sex (male vs female)	0.31 (0.06-1.59)	0.16	0.31 (0.05-2.18)	0.14
Etiology of pancreatitis (other vs ETOH)		0.06		0.06
Gallstone	0.33 (0.07-1.53)	0.16	0.19 (0.03-1.16)	0.07
Other	2.75 (0.45-16.9)	0.27	2.05 (0.26-16.4)	0.50
Chronic pancreatitis (yes vs no)	1.88 (0.48-6.9)	0.37		
Indication for PF drainage (present vs absent)		5		
Pain	0.43 (0.05-3.84)	0.45		
Gastric outlet obstruction	1.34 (0.14-12.7)	0.80		
Biliary obstruction	0.5 (0.04-6.02)	0.59		
Infection	0.9 (0.16-5.0)	0.90		
Type of Index Imaging (other vs CT)				
MRCP	0.86 (0.15-4.92)	0.86		
Size of PFC	1.00 (0.99-1.02)	0.43		
Location of PFC (Body/tail vs Head)	0.77 (0.14-4.2)	0.76		
PD leak/disruption (yes vs no)	1.97 (0.22-17.8)	0.54		
TP attempted (yes vs no)	0.22 (0.04-1.11)	0.07	0.11 (0.02-0.8)	0.03

Figure 1. Endoscopic view of transmural drainage alone via the stomach (1A) and of a combined transpapillary and transmural approach (1B).

Figure 2. Flow diagram of patients who underwent endoscopic retrograde pancreatography (ERP) in addition to EUS-guided transmural pancreatic pseudocyst drainage. PD=pancreatic duct.

Figure 3. Technical success of transmural (TM), transpapillary (TP) and combined (CD) drainage.

Figure 4. Treatment outcomes (symptomatic and radiologic resolution) and follow-up.

TM=transmural drainage; CD=combined drainage; IQR=interquartile range.

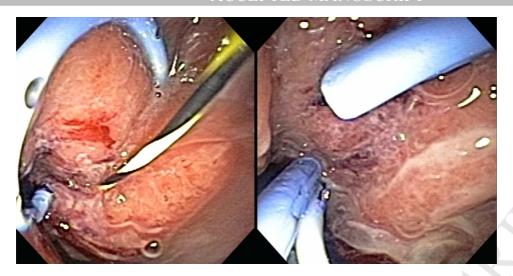

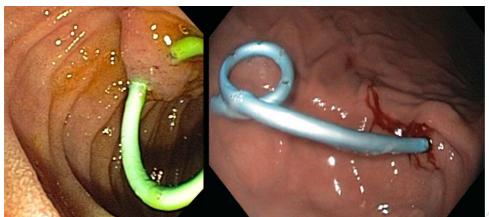

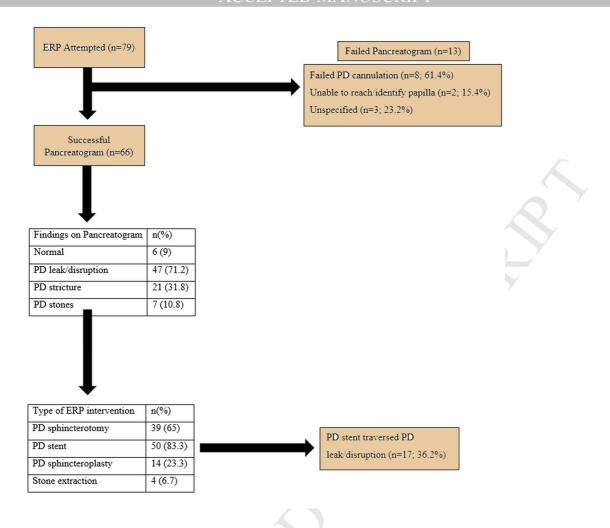

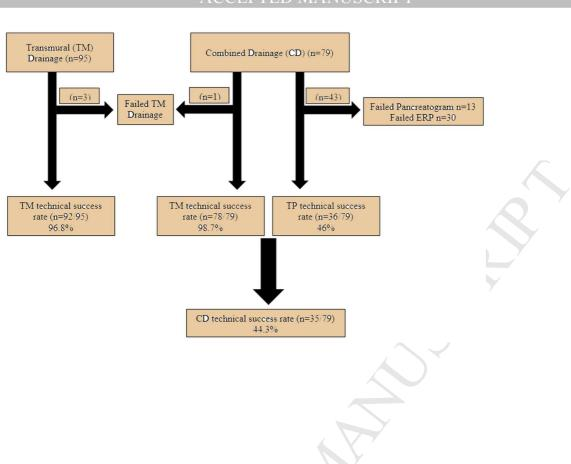

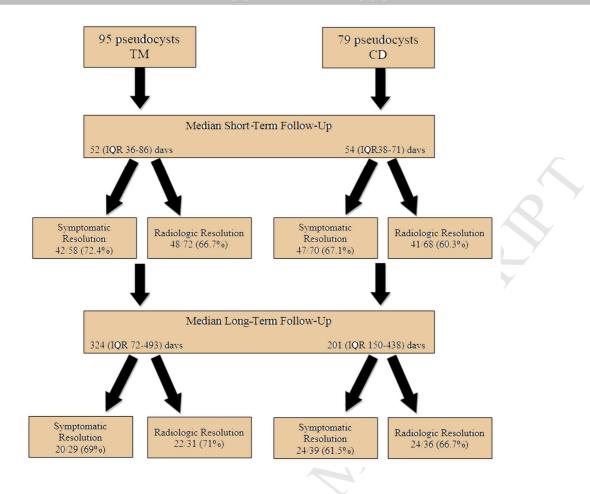

# **Acronyms**

Transpapillary drainage = TP

Transmural drainage = TM

Pancreatic fluid collections = PFC

Combined drainage = CD

Endoscopic ultrasound = EUS

Short-term follow-up = ST follow-up

Long-term follow-up = LT follow-up

IQR = interquartile range

Pancreatic duct = PD

Endoscopic retrograde pancreatography = ERP

Acute peripancreatic fluid collection = APFC

Acute necrotic collection = ANC

Walled-off necrosis = WON

American Society of Gastrointestinal Endoscopy = ASGE

Standard deviation = SD

Alcohol = ETOH