



Received: 16 May, 2020

Accepted: 09 June, 2020

Published: 10 June, 2020

*Corresponding author: Dr. G.E. Sandusky, Department of Pathology, IU Medical Center, Medical Science Building Room A128, 635 Barnhill Dr. Indianapolis, IN 46202, USA, Tel: 317-278-2304; Fax: 317-278-2018; E-mail: gsandusk@iupui.edu

Keywords: COVID-19; Pathology; Lung; Post-mortem

<https://www.peertechz.com>



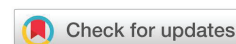

Research Article

A Post-Mortem Examination of COVID-19 Pulmonary Pathology in 9 Cases

Alexis Bloom¹, Austyn Colter¹, Max Jacobsen¹, Domnique Battles², Tamara Albertson² and George Sandusky¹

¹Department of Pathology, IUPUI, Indianapolis, IN, USA

²Marion County Coroner's Office, Indianapolis, IN, USA

Abstract

A new novel virus called SARS-CoV-2 has expanded into a pandemic in the past several months. The virus is an acute respiratory RNA virus that has symptoms in three clinical groups: asymptomatic, suspicious, and COVID-19 positive. The clinical lab tests used for diagnosis are Nasalpharyngeal swabs, with further testing done with sputum or BAL samples. Serological samples are collected for diagnosis in deceased patients using RT-PCR. The clinical symptoms usually occur 2 to 14 days after exposure and include fever, dry cough, and fatigue. In some cases, symptoms can progress and cause multiple organ failure due to adult respiratory distress syndrome (ARDS). The virus is in the family of coronaviruses and has also been identified in lung tissue using transmission electron microscopy. Gross and microscopic lung pathology was examined in five positive cases and four negative cases by hematoxylin and eosin (H&E) and Masson's Trichrome stains. Of the collected, the age range was 28 to 76. The ethnicities were six Caucasians and three minorities, with a male to female ratio of 7:2. The salient histology features seen in the study were multifocal to diffuse alveolar necrosis, bronchiolar epithelial necrosis, and interstitial mononuclear lymphocytic infiltrates. Other features were perivascular and peribronchiolar lymphoid infiltrates and marked congestion. Scattered fibroplasia was found in the damaged alveoli and the alveolar septae in the more severe cases. These pathologic features are similar to other coronaviruses.

Introduction

Since December 2019, the infections disease agent SARS-CoV-2 has spread across the globe affecting people on every continent except Antarctica. In general, the virus can cause acute respiratory disease with severe symptoms that can lead to death [1-3]. The clinical lab tests used for diagnosis are Nasalpharyngeal swabs, with further testing done with sputum or BAL samples [4-8]. As of now, COVID-19 has infected over 4.4 million people worldwide, but this number is increasing constantly. The death rate is approximately 2% [1]. Severe symptoms causing death is due to severe alveolar and small bronchiolar damage with subacute to chronic inflammation [1-3,9]. Recent studies have shown SARS-CoV-2 to have a high affinity for the ACE2 receptor found in ciliated bronchial epithelium [10]. The ACE2 receptor triggers a protective effect in the bronchial epithelium against ARDS [11]. With this pathway compromised by SARS-CoV-2, there is severe damage to the bronchiolar epithelium and an increase of ARDS (Figure 1).

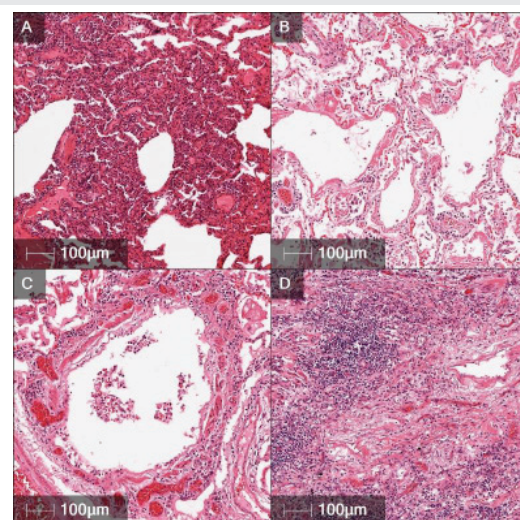

Figure 1: A) Focal interstitial pneumonia characterized by alveolar wall thickening. B) Bronchiole epithelial necrosis with hyaline membrane disease. C) Bronchiole epithelial necrosis surrounded by peribronchiolar lymphocytic infiltration and marked congestion. D) Large area of marked fibroplasia with focal lymphocytic infiltration and bronchiolar necrosis.

In this paper, the lung pathology of 5 patients who had died from severe COVID-19 symptoms were analyzed along with 4 negative COVID-19 cases (Table 1). These samples were collected post-mortem, and patients were not seen in the clinical setting. The pathology findings from these cases will add to the pathogenesis of this novel infectious viral disease.

Materials and methods

Informed consent and IRB approval was obtained for this decedent study. All lung and blood specimens were collected from the Marion County Coroner's Office and private funeral homes. These were collected from partial autopsies over the period of April 9th to May 7th. The cases collected were deemed COVID-19 suspicious or COVID-19 positive based on the medical forensic coroner's decision at the scene of death. All cases were then tested by the Indiana Department of Health Lab using a CDC approved RT-PCR method and then were classified into COVID-19 positive and COVID-19 negative. Of the collected, the age range was 28 to 76. The ethnicities were six Caucasians and three minorities, with a male to female ratio of 7:2.

Most COVID-19 patients that died in hospitals in the central Indiana area were sent directly to funeral homes. The collected cases were found dead in their homes, with one in the nursing home. Cases are designated as a coroner's case based on dying in their homes and not in a hospital setting. Therefore, medical history is limited and only fragments can be collected from next of kin.

The blood was drawn from the heart using an autopsy needle and sent to the Indiana Department of Health Laboratories. This testing is required by the state on COVID-19 suspicious cases, and the test results were used to classify each patient as COVID-19 positive or COVID-19 negative. Next, a four centimeter incision was made in the chest between the 4th and 5th ribs on the right side. A section of lung approximately 3cm by 2cm was removed and placed in 10% NBF.

The fixation time in 10% NBF was extended to 48 hours due to the infectious nature of the disease. Usual fixation time for most tissues is approximately 24 hours. When the tissues

were fixed, they were trimmed and placed into tissue cassettes. Fourteen tissue cassettes were prepared for each case. The tissues were then transferred to 70% ethanol before processing into a paraffin block. Five micron sections were microtomed and stained with H&E and Masson's Trichrome stains.

Results

Histology from the 5 positive cases revealed multifocal to diffuse alveolar necrosis and bronchiolar respiratory epithelial necrosis. Interstitial mononuclear inflammatory infiltrates, mainly lymphocytes, were seen in a multifocal pattern throughout the biopsies. Perivascular and peribronchiolar lymphoid infiltrates were also seen throughout the biopsies, along with marked congestion. Scattered fibroplasia can also be seen in the severe cases, extending into alveolar spaces and thickening the alveolar septum (Figure 1a,b,c,d). In one case, there was mild hyaline membrane formation and slight micro thrombi formations in small pulmonary vasculature. Another case was found to have aspiration pneumonia. This was characterized by plant fiber and other foreign material, along with numerous neutrophils in the lumen of the bronchioles.

The 4 negative cases were characterized by diffuse pulmonary edema and marked congestion. There was no evidence of pneumonia or inflammation in the airways or alveoli.

Discussion

The lung pathological features of COVID-19 found in this paper are similar to SARS, MERS, and a recent published COVID-19 clinical case with pathology [1,8,12,13]. Based on the consistent findings in these cases, the main pathology change seen in all diseases listed above was diffuse alveolar damage [12,13]. In addition, this study found a complete loss of the tertiary bronchiolar epithelial layers also associated with peribronchiolar lymphoid hyperplasia in severe cases. Recent studies have shown SARS-CoV-2 to have a high affinity for the ACE2 receptor found in ciliated bronchial epithelium, and when induced by SARS-CoV-2 there is an increase of tissue damage [10,11].

Table 1: Patient demographics and COVID-19 test results for the 9 cases analyzed.

Patient Demographics							
Patient ID	Age	Decedent Sex	Medical History	Race	Smoking Status	COVID- 19 Status	Hospital Admittance, length of stay
1	56	Male	Diabetes/Fever	Black	Yes	Confirmed Covid19	N/A
2	46	Male	Diabetes/Coughing	White	Unknown	Negative Covid19	N/A
3	28	Male	Hypertension/Seizures	White	Marijuana	Confirmed Covid19	Discharged From hospital 4/10/2020
4	54	Male	Shortness of Breath	Black	No	Negative Covid19	N/A
5	34	Male	Diabetes/Vomiting	White	Unknown	Negative Covid19	N/A
6	42	Female	Asthma/High Blood Pressure	White	Unknown	Negative Covid19	In ER approximately 10 min
7	76	Female	N/A	N/A	Unknown	Confirmed Covid19	N/A
8	67	Male	Shortness of Breath	White	Unknown	Confirmed Covid19	Nursing Home
9	53	Male	Flu Symptoms	White	Unknown	Confirmed Covid19	N/A

References

- Zangrillo A, Beretta L, Scandroglio AM, Monti G, Fominskiy E, et al. (2020) Characteristics, treatment, outcomes and cause of death of invasively ventilated patients with COVID-19 ARDS in Milan, Italy. *Crit Care Resusc.* [Link: https://bit.ly/2BC7aH9](https://bit.ly/2BC7aH9)
- Gattinoni L, Coppola S, Cressoni M, Busana M, Rossi S, et al. (2020) Covid-19 Does Not Lead to a "Typical" Acute Respiratory Disease Syndrom. *Am J Respir Crit Care Med* 201: 1299-1300. [Link: https://bit.ly/2BKRAzZ](https://bit.ly/2BKRAzZ)
- Xu Z, Shi L, Wang Y, Zhang J, Huang L, et al. (2020) Pathological findings of COVID-19 associated with acute respiratory distress syndrome. *Lancet Respir Med* 8: 420-422. [Link: https://bit.ly/3dKj1kO](https://bit.ly/3dKj1kO)

4. Lippi G, Mattiuzzi C, Bovo C, Plebani M (2020) Current laboratory diagnostics of coronavirus disease 2019 (COVID-19). Acta Biomed. [Link: https://bit.ly/2BHSDtz](https://bit.ly/2BHSDtz)
5. Pan Y, Zhang D, Yang P, Poon LLM, Wang Q (2020) Viral load of SARS-CoV-2 in clinical samples. Lancet Infect Dis 20: P411-P412. [Link: https://bit.ly/2Umqt4p](https://bit.ly/2Umqt4p)
6. Tang YW, Schmitz JE, Persing DH, Stratton CW (2020) The Laboratory Diagnosis of COVID-19 Infection: Current Issues and Challenges. J Clin Microbiol. [Link: https://bit.ly/2UilqKA](https://bit.ly/2UilqKA)
7. Torrego A, Pajares V, Fernández-Arias C, Vera P, Mancebo J (2020) Bronchoscopy in COVID-19 Patients with Invasive Mechanical Ventilation: A Center Experience. Am J Respir Crit Care Med. [Link: https://bit.ly/2XLazfD](https://bit.ly/2XLazfD)
8. Venter M, Richter K (2020) Towards effective diagnostic assays for COVID-19: a review. J Clin Pathol. [Link: https://bit.ly/2XG9kye](https://bit.ly/2XG9kye)
9. Sufang T, Weidong H, Li N, Liu H, Xu H, et al. (2020) Pulmonary Pathology of Early-Phase 2019 Novel Coronavirus (COVID-19) Pneumonia in Two

Patients with Lung Cancer. J Thoracic Oncology 15: 700-704. [Link: https://bit.ly/2Yh4TsA](https://bit.ly/2Yh4TsA)

10. Alanagreh L, Alzoughool F, Atoum M (2020) The Human Coronavirus Disease COVID-19: Its Origin, Characteristics, and Insights into Potential Drugs and Its Mechanisms. Pathogens 9: 331. [Link: https://bit.ly/3dIYCN5](https://bit.ly/3dIYCN5)
11. Bourgonje A, Abdulle AE, Timens W, Hillebrands JL, Navis GJ, et al. (2020) Angiotensin-converting enzyme-2 (ACE2), SARS-CoV-2 and pathophysiology of coronavirus disease 2019 (COVID-19). J Pathol [Link: https://bit.ly/37dkJIX](https://bit.ly/37dkJIX)
12. Ding Y, Wang H, Shen H, Li Z, Geng J, et al. (2003) The clinical pathology of severe acute respiratory syndrome (SARS): a report from China. J Pathol 200: 282-289. [Link: https://bit.ly/2ASxRHu](https://bit.ly/2ASxRHu)
13. Ng DL, Al Hosani F, Keating MK, Gerber SI, Jones TL, et al. (2014) Clinicopathologic, immunohistochemical, and ultrastructural findings of a fatal case of Middle East respiratory syndrome coronavirus infection in the United Arab Emirates. Am J Pathol 186: 652-658. [Link: https://bit.ly/2BLSLbF](https://bit.ly/2BLSLbF)

Discover a bigger Impact and Visibility of your article publication with Peertechz Publications

Highlights

- ❖ Signatory publisher of ORCID
- ❖ Signatory Publisher of DORA (San Francisco Declaration on Research Assessment)
- ❖ Articles archived in worlds' renowned service providers such as Portico, CNKI, AGRIS, TDNet, Base (Bielefeld University Library), CrossRef, Scilit, J-Gate etc.
- ❖ Journals indexed in ICMJE, SHERPA/ROMEO, Google Scholar etc.
- ❖ OAI-PMH (Open Archives Initiative Protocol for Metadata Harvesting)
- ❖ Dedicated Editorial Board for every journal
- ❖ Accurate and rapid peer-review process
- ❖ Increased citations of published articles through promotions
- ❖ Reduced timeline for article publication

Submit your articles and experience a new surge in publication services
(<https://www.peertechz.com/submit>).

Peertechz journals wishes everlasting success in your every endeavours.

Copyright: © 2020 Bloom A, et al. This is an open-access article distributed under the terms of the Creative Commons Attribution License, which permits unrestricted use, distribution, and reproduction in any medium, provided the original author and source are credited.

Citation: Bloom A, Colter A, Jacobsen M, Battles D, Sandusky G, et al. (2020) A Post-Mortem Examination of COVID-19 Pulmonary Pathology in 9 Cases. Arch Pulmonol Respir Care 6(1): 045-047. DOI: <https://dx.doi.org/10.17352/aprc.000051>