

IMAGES IN EMERGENCY MEDICINE**Infectious Disease**

Man with productive cough

Nicholas Pettit DO, PhD¹ | Ahmad Al-Hader MD²¹ Department of Emergency Medicine, Indiana University School of Medicine, Eskenazi Hospital, Indianapolis, Indiana, USA² Department of Hematology-Oncology, Indiana University School of Medicine, Eskenazi Hospital, Indianapolis, Indiana, USA**Correspondence**Nicholas Pettit, DO, PhD, Department of Emergency Medicine, Indiana University School of Medicine, Eskenazi Hospital, 720 Eskenazi Ave, Fifth Third Bank Building 3rd Fl, Indianapolis, IN 46202, USA.Email: nrpettit@iu.edu

1 | PATIENT PRESENTATION

We show a computed tomography (CT) scan of a 53-year-old male with stage IV mucinous (ALK)-rearranged lung adenocarcinoma responding to Lorlatinib (ALK-inhibitor, targeted therapy) (Figure 1). He presented to the emergency department with a productive cough, developing acute hypoxic respiratory failure requiring 10 L supplemental oxygen, and was subsequently admitted to the hospital for 14 days. His CT



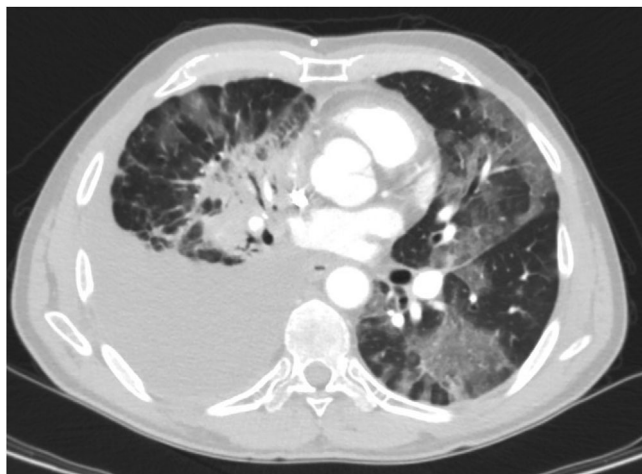

FIGURE 1 Chest CT for patient on Lorlatinib. Chronic large right side pleural effusion, right sided chest mass, and diffuse ground glass opacities concerning for drug induced pneumonitis versus Covid-19

scan was remarkable for improving right perihilar mass, recurrent, and stable large right-sided pleural effusion, and diffuse bilateral ground glass opacities concerning for COVID-19 versus drug-induced pneumonitis. Laboratory tests were remarkable for lymphopenia, ferritin of 550 ng/mL, C-reactive protein (CRP) 8.2 mg/dL, and a D-dimer 3.0 mcg FEU/mL. Initial influenza and respiratory viral panels were negative. COVID-19 PCR testing took 10 days to result, subsequently returning positive. The patient completed treatment for possible community-acquired pneumonia in the hospital and had received 1 dose of methylprednisolone IV for possible Lorlatinib-induced pneumonitis. At time of hospital discharge, he dramatically improved and was discharged on room air, without new medications, with plans to restart Lorlatinib.

This case demonstrates the challenge of differentiating between tyrosine-kinase inhibitor-induced pneumonitis and COVID-19, further illustrating the need for rapid emergent COVID-19 testing in high risk patients. Currently COVID-19 polymerase chain reaction (PCR) represents the only way to differentiate drug-induced pneumonitis from COVID-19. It is imperative that emergency physicians recognize the adverse effects of cancer immunotherapy and be in immediate communication with the treating oncologist, because early intervention is crucial in the treatment of drug-induced pneumonitis.

How to cite this article: Pettit N, Al-Hader A. Man with productive cough. *JACEP Open*. 2020;1-1.
<https://doi.org/10.1002/emp2.12122>

[Correction added on 18 June 2020, after first online publication: the name of the authors is updated from Pettit Nicholas to Nicholas Pettit and Al-Hader Ahmad to Ahmad Al-Hader.]

This is an open access article under the terms of the [Creative Commons Attribution-NonCommercial-NoDerivs](https://creativecommons.org/licenses/by-nc-nd/4.0/) License, which permits use and distribution in any medium, provided the original work is properly cited, the use is non-commercial and no modifications or adaptations are made.

© 2020 The Authors. *JACEP Open* published by Wiley Periodicals LLC on behalf of the American College of Emergency Physicians.