

Innovations in the Art of Microneurosurgery for Reaching Deep-Seated Cerebral Lesions

(invited submission for “Innovation in Neurosurgery” special issue)

Samuel B. Tomlinson, BA,^{a,b} Benjamin K. Hendricks, MD,^a Fabio Torregrossa, MS,^c Giovanni Grasso, MD, PhD,^c Aaron A. Cohen-Gadol, MD, MSc, MBA^{a,d,*}

^a*Neurosurgical Atlas*, Indianapolis, Indiana, USA; ^bSchool of Medicine and Dentistry, University of Rochester Medical Center, 601 Elmwood Ave, Rochester, New York, USA; ^cSection of Neurosurgery, Department of Biomedicine, Neurosciences and Advanced Diagnostics, University of Palermo, Piazza Marina, 61, Palermo, Italy; and ^dGoodman Campbell Brain and Spine, Department of Neurological Surgery, Indiana University School of Medicine, 355 W 16th Street, Indianapolis, Indiana, USA

Email addresses: Samuel Tomlinson, samuel_tomlinson@urmc.rochester.edu; Benjamin Hendricks, ben.k.hendricks@me.com; Fabio Torregrossa, fabiotorregrossa00@gmail.com; Giovanni Grasso, giovanni.grasso@unipa.it; and Aaron Cohen-Gadol, acohenmd@gmail.com

***Corresponding author:** Aaron Cohen-Gadol, MD, MSc, MBA, Goodman Campbell Brain and Spine, Department of Neurological Surgery, Indiana University, 355 W 16th Street, Suite 5100, Indianapolis, IN 46202; acohenmd@gmail.com.

Declarations of Interest: none

Short Title: Technical Innovations in Microneurosurgery

Key Words: Innovation; Microneurosurgery; *Neurosurgical Atlas*; Operative technique;
Surgical corridors

Innovations in the Art of Microneurosurgery for Reaching Deep-Seated Cerebral Lesions

(Invited submission for “Innovation in Neurosurgery” special issue)

Abbreviations

AVM, arteriovenous malformation; MTR, mediobasal temporal region; OGM, olfactory groove
meningioma; ON, optic nerve; PITTA, posterior interhemispheric transfalcine transprecuneus
approach; SCTT, supracerebellar transtentorial; SSS, superior sagittal sinus

Abstract

Deep-seated cerebral lesions have fascinated and frustrated countless surgical innovators since the dawn of the microneurosurgical era. To determine the optimal approach, the microneurosurgeon must take into account the characteristics and location of the pathological lesion as well as the operator's range of technical expertise. Increasingly, microneurosurgeons must select between multiple operative corridors that can access to the surgical target. Innovative trajectories have emerged for many indications that provide more flexible operative angles and superior exposure but result in longer working distances and more technically demanding maneuvers. In this article, we highlight 4 innovative surgical corridors and compare their strengths and weaknesses against those of more conventional approaches. Our goal is to use these examples to illustrate the following principles of microneurosurgical innovation: (1) discover more efficient and flexible exposures with superior working angles; (2) ensure maximal early protection of critical neurovascular structures; and (3) effectively handle target pathology with minimal disruption of normal tissues.

Introduction

Deep-seated cerebral lesions often test the limits of traditional microneurosurgical skills. Innovators in microneurosurgery focus on developing and refining flexible operative corridors to reach the most challenging deep-seated lesions. Technical challenge is entertained in an effort to preserve healthy neurovascular structures and effectively handle the surgical target. Surgeons operating within this frontier must balance the demand for technical innovation against the risks borne by the patients undergoing the novel surgical intervention.¹

The senior authors of this article have pursued innovative approaches to deep-seated lesions, often brushing against the grain of existing dogma. The motivation to persevere in the face of uncertainty arises from the operator's commitment to optimizing the surgical intervention offered to every patient and a belief in his or her own ability to navigate uncharted territory. The purpose of this article is to illustrate the process of microneurosurgical innovation by examining the following 4 surgical approaches in relation to more conventional routes (Table 1):

- 1) Contralateral posterior interhemispheric transfalcine transprecuneus approach (PITTA) to the peritriangular region, traditionally reached via the lateral transcortical route;
- 2) Paramedian supracerebellar transtentorial (SCTT) approach to the mediobasal temporal region (MTR), traditionally accessed via the lateral transsylvian or transcortical route;

3) Lateral (paramedian) supracerebellar approach to the midline pineal region, commonly approached via midline suboccipital craniotomy; and

4) Extended pterional craniotomy for large midline anterior skull base lesions, traditionally accessed via bifrontal craniotomy.

These technical refinements share core principles of microneurosurgical innovation: (1) discover less invasive and more flexible exposures while unlocking superior working angles; (2) protect normal anatomy; and (3) efficiently handle of target pathology using dynamic retraction. In the experience of the senior authors, the learning curve for these surgical corridors can be overcome through training in the cadaver laboratory and with approximately 10 operative cases.

Contralateral PITTA

Lesions arising in the peritrial region of the lateral ventricle (eg, arteriovenous malformations [AVMs], meningiomas, choroid plexus papillomas) are notoriously difficult to access. Critical vascular structures that must be negotiated include the anterior and posterior choroidal arteries, pericallosal arteries, internal cerebral veins, and the straight sinus, among others. The depth of peritrial lesions also places the overlying eloquent cortex and white matter pathways at risk.

Standard ipsilateral interhemispheric and transcortical approaches to the peritrial region suffer limitations related to the need for extensive brain retraction and parenchymal transgression and the inaccessibility of lesions with significant lateral extension.²⁻⁴ In the 1990s, Atul Goel published the first description of the contralateral transfalcine approach for resection of deep-

77 seated intrinsic tumors.⁵ A cadaveric study by Wang et al.⁶ revealed the promise of contralateral
78 PITTA for accessing the peritrial region, which was later used by Zhu and colleagues⁷ for
79 resection of peritrial meningioma in two patients. That group published their favorable
80 experience with this operative route in a series of 10 patients with peritrial lesions.² Details of
81 the PITTA technique can be found in the report on a 14-patient series by Bohnstedt et al.³

82
83 The evolution of the PITTA for peritrial lesions demonstrates key principles of
84 microneurosurgical innovation (Figure 1). The approach capitalizes on a natural plane to access
85 the surgical target, thus avoiding risks associated with cortical transgression. Strategic use of
86 gravity retraction and cerebrospinal fluid drainage, combined with the favorable “cross-court”
87 view, minimizes the need for brain retraction and offers flexible working angles for reaching
88 lesions with lateral extension. The inferior working angle of the PITTA facilitates early access to
89 the vascular pedicle, a requisite for managing highly vascular lesions that arise in this region (eg,
90 meningiomas, AVMs).

91
92 Of course, these advantages come with the cost of longer working distances, less-familiar
93 operative anatomy, a technically demanding surgical corridor, and risks placed on the normal
94 contralateral hemisphere. The surgeon, therefore, must weigh the advantages and disadvantages
95 of this approach against his or her technical expertise. In the senior author’s experience,³ the
96 PITTA is superior to conventional ipsilateral approaches (eg, anterior transsylvian, posterior
97 transcortical or transcallosal, lateral transtemporal or subtemporal) for the majority of peritrial
98 lesions, particularly those that involve the lateral regions of the trigone.

99

Paramedian SCTT Approach to the Posterior MTR

When accessing the MTR, surgeons must negotiate the eloquent cortices and vasculature of the temporal lobe. Conventional approaches to this region include variations of the lateral transtemporal and subtemporal trajectories, the transsylvian-transcisternal alternative, and, less commonly, the interhemispheric parieto-occipital route.⁸ Each of these approaches places the supratentorial structures at risk of injury or transgression. The subtemporal approach requires significant upward retraction on the temporal lobe and threatens the critical vein of Labbé, whereas the transtemporal corticotomy approach transgresses the posterior temporal neocortex and interrupts the temporal optic radiations. The transsylvian-transcisternal route provides satisfactory access to the anterior MTR down a long, narrow operative corridor but enables minimal exposure of the posterior MTR.⁹

The paramedian SCTT approach has been recognized since the 1970s as a useful corridor to the posterior MTR that minimizes risk to supratentorial structures (Figure 2).¹⁰⁻¹² Voigt and Yasargil¹³ introduced this approach in a seminal case involving resection of a left posterior hippocampal cavernous malformation. Türe and colleagues¹¹ contributed a vital account of the operative anatomy for this corridor in an influential study of 25 cadaver specimens and 15 patients with MTR lesions. Subsequent technical innovation extended the use of this corridor for management of diverse intrinsic MTR lesions (eg, gliomas, hippocampal sclerosis, parahippocampal gangliogliomas), vascular lesions (eg, AVMs, posterior cerebral artery aneurysms), and, most recently, extra-axial pathology such as medial tentorial meningiomas.^{8,12,14-19}

Intuitive advantages of the SCTT approach relate to the gentle handling of eloquent structures in the supratentorial compartment, particularly when the dominant temporal lobe is implicated. The approach minimizes risk to functional language cortices and obviates the need for temporal corticotomy. Indications for SCTT include most MTR lesions situated posterior to the uncus, because lesions that extend anteriorly past the cerebral peduncles are poorly exposed through this corridor. For most MTR tumors, exposure of the tumor dome via the SCTT approach is relatively late and thus threatens adherent vessels. Another limitation is the narrowness of the operative corridor and the longer working distance compared to the more generous exposures afforded by transsylvian or transcortical routes. As such, this technically demanding approach should be used judiciously after the relevant operative anatomy is mastered in the laboratory.

Lateral (Paramedian) Supracerebellar Approach to the Midline Pineal Region

Multiple approaches to the midline pineal region have been explored since the pioneering work of Walter Dandy, Hermann Oppenheim, and Fedor Krause in the early 20th century.²⁰ Today, the midline supracerebellar infratentorial approach described by Stein²¹ is perhaps the most familiar and widely used microneurosurgical corridor for accessing midline pineal lesions. Compared to supratentorial alternatives (eg, the posterior interhemispheric transcallosal, occipital transtentorial, and transcortical transventricular routes), the midline supracerebellar approach exploits the natural tentorial plane and provides the most direct access to the midline pineal region. Through this flexible midline corridor, the surgeon can efficiently access the pineal region, supralateral pons, posterolateral dorsal midbrain, and third ventricle.

Unavoidable limitations of the midline supracerebellar infratentorial approach have led the senior author to mostly abandon this technique in favor of the unilateral (paramedian) variation introduced by Yasargil.²² Compared to the paramedian approach, the midline trajectory places a greater number of midline vermian and paravermian bridging veins at risk of injury or sacrifice (the precentral vein is often sacrificed to facilitate exposure through the median route).²³ Due to the steep angle of the cerebellum at the midline, significant retraction is necessary to achieve satisfactory exposure, and the patient is typically subjected to the risks associated with the sitting position (eg, venous air embolism, hemodynamic instability) to take advantage of gravity retraction. Inferiorly located lesions are regularly obscured by the apex of the culmen, and lateral visualization is limited by the unfavorable slope of the medial tentorium.^{24,25}

The paramedian supracerebellar infratentorial approach is a technical variation that overcomes shortcomings of the midline trajectory (Figure 3). A comprehensive overview of this approach can be found elsewhere.^{23,25,26} Advantages of the paramedian variant begin with the less invasive craniotomy that exposes only 1 cerebellar hemisphere and transverse sinus without exposing the torcula (Figure 3E). Because the paramedian approach facilitates an expanded cross-court access to the contralateral pineal region, a left-sided craniotomy avoids any risk to the typically dominant right transverse sinus. The favorable slope of the lateral cerebellum allows for more flexible working angles and enhanced exposure of inferiorly situated lesions. The relative scarcity of bridging veins in the paramedian territory, which lessens the risk of injury and postoperative venous congestion, is yet another advantage. Of note, the paramedian approach is a less direct, oblique route to the midline pineal region and thus challenges the surgeon with longer working distances, a narrower surgical corridor, and potentially disorienting unfamiliar anatomy.

Extended Pterional Craniotomy for Large Midline Anterior Skull Base Lesions

The ideal approach for large midline skull base lesions of the anterior fossa is a topic of considerable debate.²⁷ The subfrontal route via bifrontal craniotomy is the classic approach for midline parafalcine lesions, particularly those that invade the anterior skull base. Advantages of bifrontal craniotomy include the generous exposure and flexible working angles, although the approach violates the frontal sinuses and provides late access to critical dorsal neurovascular structures. In the era of microneurosurgical innovation, several less invasive alternatives to the bifrontal craniotomy have been advocated, each of which has unique strengths and weaknesses.

We believe that the vast majority of intradurally confined midline anterior fossa lesions of any size are optimally approached through an extended pterional or lateral supraorbital craniotomy. The technical advantages of the extended pterional approach for large vascular anterior midline skull base tumors are numerous.²⁷ The operative anatomy is familiar to all neurosurgeons, and the lateral trajectory facilitates early identification and protection of the optic nerve, internal carotid artery, and anterior cerebral arteries through the transsylvian avenue. Early brain relaxation can be achieved by opening the prechiasmatic and carotid cisterns, and brain retraction can be limited to the nondominant frontal lobe. The anterior portion of the superior sagittal sinus (SSS), typically sacrificed during the bifrontal approach, can be spared with the lateral trajectory. Despite the observation that sacrifice of the anterior portion of the SSS can be performed without adverse sequelae, clinical accounts of venous infarction after anterior SSS ligation have been published.²⁸

The pterional transsylvian approach has been shown to be a safe, versatile route for management of giant olfactory groove meningiomas (OGMs).²⁹ For these lesions, the pterional route provides a better and wider exposure of the tumor through a transsylvian route, allowing earlier control of the anterior cranial base and critical neurovascular structures located at the posterior pole of the tumor. Furthermore, in a series of patients with giant OGMs for whom long-term follow-up was performed, Grasso and colleagues²⁹ found that the pterional transsylvian approach achieved low rates of morbidity and death, minimal parenchymal damage as assessed by a magnetic resonance imaging-based quantitative analysis, and a low recurrence rate. In a retrospective case series involving 99 patients with OGM, the pterional approach was found to achieve an extent of resection similar to that of the bifrontal approach (Simpson grade I–II: 80% [bifrontal] and 81% [pterional]) and a lower rate of life-threatening complications (eg, retraction-related brain swelling, bleeding, and ischemia).³⁰ These data align with the subjective experience of the senior authors, who have largely forsaken the bifrontal craniotomy for midline anterior skull base tumors unless significant bony invasion is apparent.

Conclusions

Innovation in microneurosurgery has vastly expanded the surgeon's armamentarium for accessing deep-seated cerebral lesions through more effective and less invasive surgical corridors. As a consequence, modern neurosurgeons increasingly face the challenge of selecting between multiple trajectories capable of reaching the surgical target. Evaluating the relative advantages and disadvantages of each candidate approach is central to the art of microneurosurgery.

The surgeon can frequently achieve superior exposure and more flexible operative angles through more modern surgical corridors if the attendant technical demands (eg, longer working distance, less familiar anatomy) can be satisfied. The goals of technical innovation in microneurosurgery include reducing manipulation of normal anatomy, achieving optimal working angles, and securing early protection of vital neurovascular structures. The advancement of modern technologies, such as high-resolution neuroimaging, virtual reality, endoscopic capabilities, and other noninvasive techniques, combined with a burgeoning scientific literature, should facilitate rapid progress in microneurosurgical innovation for decades to come.

Acknowledgments

We acknowledge the generous support of the Samerian Foundation.

Funding Sources

This research did not receive any specific grant from funding agencies in the public, commercial, or not-for-profit sectors.

References

1. Cohen-Gadol AA. The art of microneurosurgery and passion for technical excellence. *J Neurosurg.* 2018;130:1023–1027. doi:10.3171/2018.9.JNS182475.
2. Xie T, Sun C, Zhang X, et al. The contralateral transfalcine transprecuneus approach to the atrium of the lateral ventricle: operative technique and surgical results. *Neurosurgery.* 2015;11:110–117. doi:10.1227/NEU.0000000000000643.
3. Bohnstedt BN, Kulwin CG, Shah MV, Cohen-Gadol AA. Posterior interhemispheric transfalcine transprecuneus approach for microsurgical resection of periatrinal lesions: indications, technique, and outcomes. *J Neurosurg.* 2015;123:1045–1054. doi:10.3171/2015.3.JNS14847.
4. Kawashima M, Li X, Rhoton AL, Jr, et al. Surgical approaches to the atrium of the lateral ventricle: microsurgical anatomy. *Surg Neurol.* 2006;65:436–445. doi:10.1016/j.surneu.2005.09.033.
5. Goel A. Transfalcine approach to a contralateral hemispheric tumour. *Acta Neurochir (Wien).* 1995;135:210–212.
6. Wang S, Salma A, Ammirati M. Posterior interhemispheric transfalx transprecuneus approach to the atrium of the lateral ventricle: a cadaveric study. *J Neurosurg.* 2010;113:949–954. doi:10.3171/2010.1.JNS091169.

- 249 7. Zhu W, Xie T, Zhang X, et al. A solution to meningiomas at the trigone of the lateral
250 ventricle using a contralateral transfalci approach. *World Neurosurg.* 2013;80:167–
251 172. doi:10.1016/j.wneu.2012.08.010.
- 252 8. Ansari SF, Young RL, Bohnstedt BN, Cohen-Gadol AA. The extended supracerebellar
253 transtentorial approach for resection of medial tentorial meningiomas. *Surg Neurol Int.*
254 2014;5:35. doi:10.4103/2152-7806.128918.
- 255 9. Campero A, Troccoli G, Martins C, et al. Microsurgical approaches to the medial
256 temporal region: an anatomical study. *Neurosurgery.* 2006;59:ONS279–ONS307.
257 doi:1227/01.NEU.0000223509.21474.2E.
- 258 10. de Oliveira JG, Parraga RG, Chaddad-Neto F, Ribas GC, de Oliveira EP. Supracerebellar
259 transtentorial approach—resection of the tentorium instead of an opening—to provide
260 broad exposure of the mediobasal temporal lobe: anatomical aspects and surgical
261 applications: clinical article. *J Neurosurg.* 2012;116:764–772.
262 doi:10.3171/2011.12.JNS111256.
- 263 11. Türe U, Harput MV, Kaya AH, et al. The paramedian supracerebellar-transtentorial
264 approach to the entire length of the mediobasal temporal region: an anatomical and
265 clinical study. *J Neurosurg.* 2012;116:773–791. doi:10.3171/2011.12.JNS11791.
- 266 12. Yonekawa Y, Imhof HG, Taub E, et al. Supracerebellar transtentorial approach to
267 posterior temporomedial structures. *J Neurosurg.* 2001;94:339–345.
268 doi:10.3171/jns.2001.94.2.0339.

13. Voigt K, Yasargil MG. Cerebral cavernous haemangiomas or cavernomas. Incidence, pathology, localization, diagnosis, clinical features and treatment. Review of the literature and report of an unusual case. *Neurochirurgia (Stuttg)*. 1976;19:59–68. doi:10.1055/s-0028-1090391.
14. Moftakhar R, Izci Y, Baskaya MK. Microsurgical anatomy of the supracerebellar transtentorial approach to the posterior mediobasal temporal region: technical considerations with a case illustration. *Neurosurgery*. 2008;62:1–7. doi:10.1227/01.neu.0000317367.61899.65.
15. Uchiyama N, Hasegawa M, Kita D, Yamashita J. Paramedian supracerebellar transtentorial approach for a medial tentorial meningioma with supratentorial extension: technical case report. *Neurosurgery*. 2001;49:1470–1473. doi:10.1097/00006123-200112000-00036.
16. Watanabe T, Katayama Y, Fukushima T, Kawamata T. Lateral supracerebellar transtentorial approach for petroclival meningiomas: operative technique and outcome. *J Neurosurg*. 2011;115:49–54. doi:10.3171/2011.2.JNS101759.
17. Chaddad-Neto F, da Costa MDS, Caramanti RL, et al. Transtentorial approach for parahippocampal gyrus arteriovenous malformation resection: 3-dimensional operative video. *Oper Neurosurg (Hagerstown)*. 2019;16:E83–E84. doi:10.1093/ons/opy294.
18. Manilha R, Harput VM, Ture U. The paramedian supracerebellar-transtentorial approach for a tentorial incisura meningioma: 3-dimensional operative video. *Oper Neurosurg (Hagerstown)*. 2018;15:102. doi:10.1093/ons/opx250.

19. Campero A, Ajler P, Rica C, Rhoton A, Jr. Cavernomas and arteriovenous malformations in the mesial temporal region: microsurgical anatomy and approaches. *Oper Neurosurg (Hagerstown)*. 2017;13:113–123. doi: 10.1227/NEU.0000000000001239.
20. Little KM, Friedman AH, Fukushima T. Surgical approaches to pineal region tumors. *J Neurooncol*. 2001;54:287–299.
21. Stein BM. The infratentorial supracerebellar approach to pineal lesions. *J Neurosurg*. 1971;35:197–202.
22. Yasargil MG. *Microneurosurgery*. Stuttgart, Germany: Georg Thieme; 1984.
23. La Pira B, Sorenson T, Quillis-Quesada V, Lanzino G. The paramedian supracerebellar infratentorial approach. *Acta Neurochir (Wien)*. 2017;159:1529–1532. doi:10.1007/s00701-017-3196-y.
24. Koderá T, Bozinov O, Surucu O, et al. Neurosurgical venous considerations for tumors of the pineal region resected using the infratentorial supracerebellar approach. *J Clin Neurosci*. 2011;18:1481–1485. doi:10.1016/j.jocn.2011.02.035.
25. Kulwin C, Matsushima K, Malekpour M, Cohen-Gadol AA. Lateral supracerebellar infratentorial approach for microsurgical resection of large midline pineal region tumors: techniques to expand the operative corridor. *J Neurosurg*. 2016;124:269–276. doi:10.3171/2015.2.JNS142088.

26. Rey-Dios R, Cohen-Gadol AA. A surgical technique to expand the operative corridor for supracerebellar infratentorial approaches: technical note. *Acta Neurochir (Wien)*. 2013;155:1895–1900. doi:10.1007/s00701-013-1844-4.
27. Bitter AD, Stavrinou LC, Ntoulas G, et al. The role of the pterional approach in the surgical treatment of olfactory groove meningiomas: a 20-year experience. *J Neurol Surg B Skull Base*. 2013;74:97–102. doi:10.1055/s-0033-1333618.
28. Paterniti S, Fiore P, Levita A, La Camera A, Cambria S. Venous saving in olfactory meningioma's surgery. *Clin Neurol Neurosurg*. 1999;101:235–237.
29. Tomasello F, Angileri FF, Grasso G, et al. Giant olfactory groove meningiomas: extent of frontal lobes damage and long-term outcome after the pterional approach. *World Neurosurg*. 2011;76:311–317; discussion 255–258. doi:10.1016/j.wneu.2011.03.021.
30. Pallini R, Fernandez E, Lauretti L, et al. Olfactory groove meningioma: report of 99 cases surgically treated at the Catholic University School of Medicine, Rome. *World Neurosurg*. 2015;83:219-31.e1–219-31.e3. doi:10.1016/j.wneu.2014.11.001.

Figure 1. Contralateral posterior interhemispheric transfalcine transprecuneus approach

(PITTA) for periatrinal lesions. (A) Cross-court approach to the contralateral atrium provided by the PITTA (green). The ipsilateral transcallosal/transcortical approach (red) requires significant retraction of the ipsilateral central lobule, particularly for accessing lesions with lateral periatrinal extension. (B) Operative technique requiring interhemispheric dissection and T-shaped incision of the falx cerebri. (C) Axial T1-weighted magnetic resonance images (MRI) of representative left periatrinal lesions that might be suitable for the PITTA: glioma (left), meningioma (center), and arteriovenous malformation (right). With permission from *The Neurosurgical Atlas* by Aaron Cohen-Gadol, MD.

Figure 2. Paramedian supracerebellar transtentorial (SCTT) approach to the posterior

mediobasal temporal region (MTR). (A) Approach trajectory (green arrow). (B) Tentorial incision with retraction sutures used to mobilize the incised tentorial flaps. The deep locations of the lateral ventricle (blue) and hippocampus (yellow) are outlined. (C) Recent extensions of this operative corridor facilitate resection of medial tentorial meningiomas. Note the proximity to the trochlear nerve (inset), which must be protected during dissection of the tentorial incisura. (D) T1-weighted MRI images of a metastatic adenocarcinoma of the left parahippocampal gyrus than can be reached with the SCTT approach. With permission from *The Neurosurgical Atlas* by Aaron Cohen-Gadol, MD.

Figure 3. Paramedian supracerebellar infratentorial approach to the midline pineal region.

(A) Illustration of the paramedian trajectory. (B) Sagittal illustration of a midline pineal region tumor. (C) Early operative view after left paramedian craniotomy, durotomy, and placement of

tentorial retraction sutures. (D) Magnetic resonance images of representative lesions accessible via the paramedian supracerebellar infratentorial trajectory: germ cell tumor (left) and pineoblastoma (right). (E) The midline approach requires a more invasive bilateral craniotomy with exposure of the torcula and places more vermian and paravermian bridging veins at risk (F). (G) The paramedian approach requires less retraction of the culmen and offers more flexible working angles and improved inferior and lateral visualization. With permission from *The Neurosurgical Atlas* by Aaron Cohen-Gadol, MD.

Figure 4. Pterional craniotomy for large olfactory groove meningiomas. (A) Deep-seated location of large olfactory groove tumor. (B) Early identification and dissection of the arachnoid plane between the tumor capsule and the ipsilateral optic nerve, chiasm, and internal carotid artery is a major advantage provided by the pterional approach over bifrontal craniotomy. (C) Early operative view showing the relationship between the tumor capsule, internal carotid artery (ICA), and optic nerve (ON). With permission from *The Neurosurgical Atlas* by Aaron Cohen-Gadol, MD.

Table 1. Advantages and disadvantages of each surgical corridor

Novel Operative Corridor	Advantages	Disadvantages
Contralateral PITTA for accessing periatrinal region of the lateral ventricle	Minimizes retraction on ipsilateral central lobule	Less familiar operative anatomy, particularly for vascular structures
	Provides favorable cross-court view of laterally projecting lesions	Places the normal contralateral hemisphere at risk
	Inferior approach allows for early control of the vascular pedicle	
Paramedian SCTT approach to the posterior mediobasal temporal region	Minimizes risk to supratentorial structures	Longer working distances compared to those of the transsylvian or transcortical routes
	Eliminates need for lateral temporal corticotomy	Poor access to lesions situated anterior to the uncus
Lateral (paramedian) supracerebellar infratentorial approach to the midline pineal region	Decreases risk to midline vermian and paravermian bridging veins	Potentially worse access to large bilateral lesions
	Minimizes necessary cerebellar retraction	Disorienting oblique trajectory is less familiar than the midline approach
	Exposes only 1 cerebellar hemisphere and transverse sinus	
Pterional craniotomy for large olfactory groove meningiomas	Risks limited to single hemisphere (typically nondominant)	Less generous exposure, particularly for lesions with extensive bony invasion
	Provides early identification and protection of key neurovascular structures	
	Spares the frontal sinuses and anterior portion of the superior sagittal sinus	

Abbreviations: PITTA, posterior interhemispheric transfalcine transprecuneus approach; SCTT, supracerebellar transtentorial.

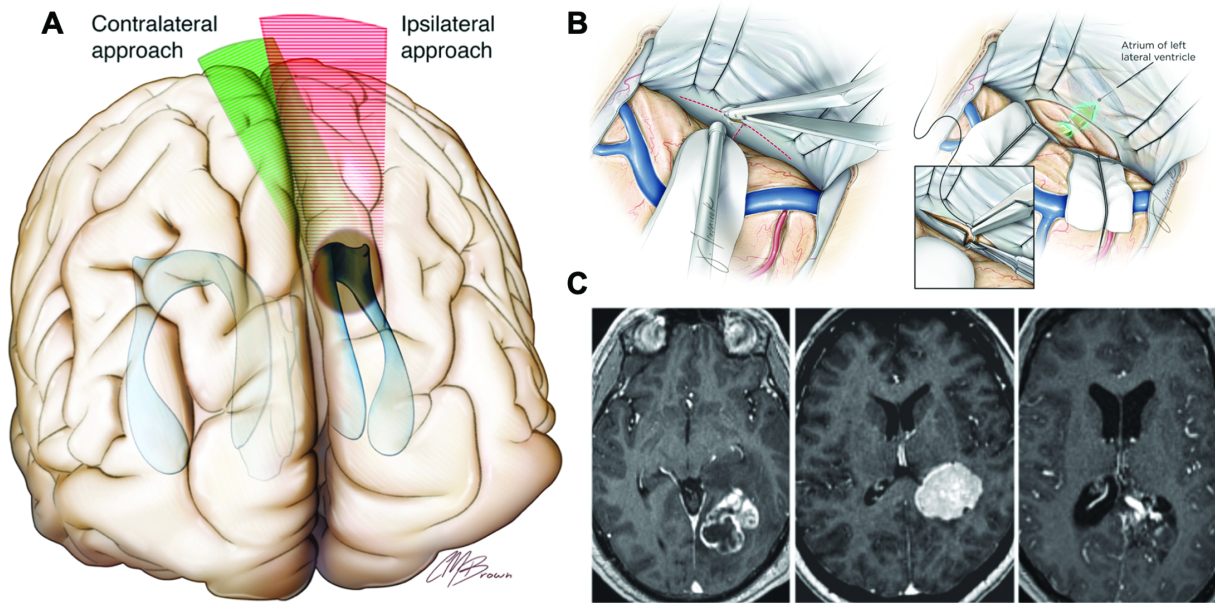

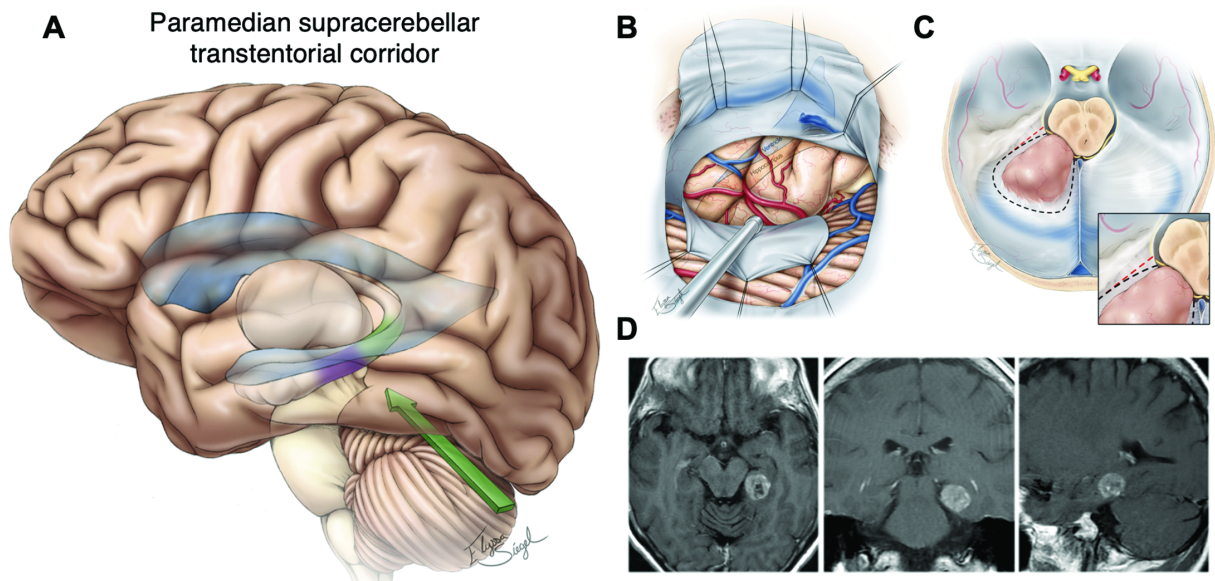

A Lateral (paramedian) supracerebellar infratentorial approach to midline pineal region



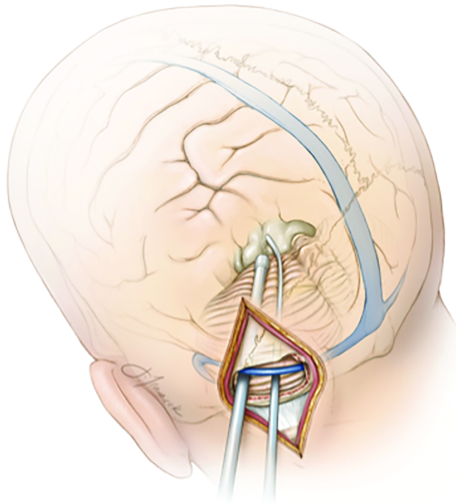

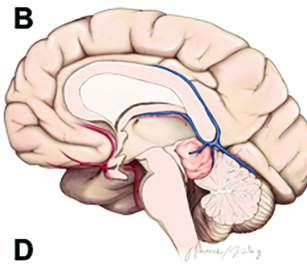

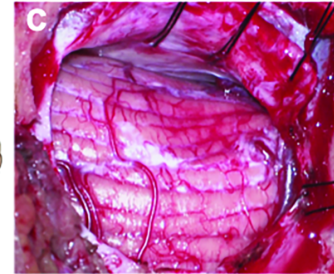

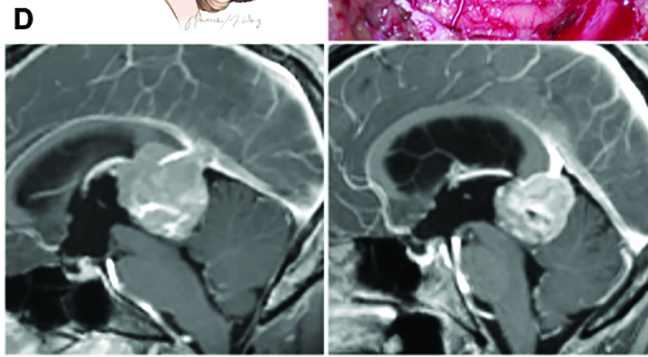

E Midline



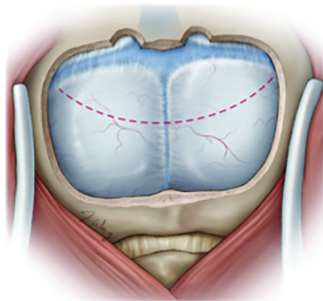

Paramedian



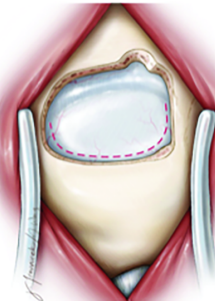

F Midline



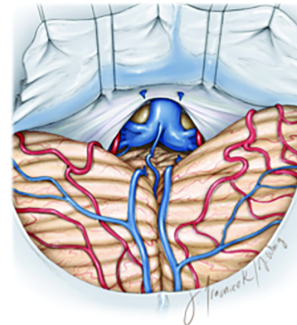

Paramedian

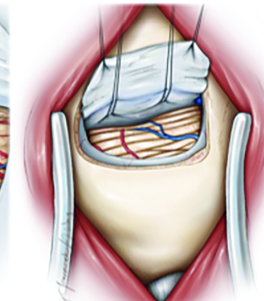

G Midline



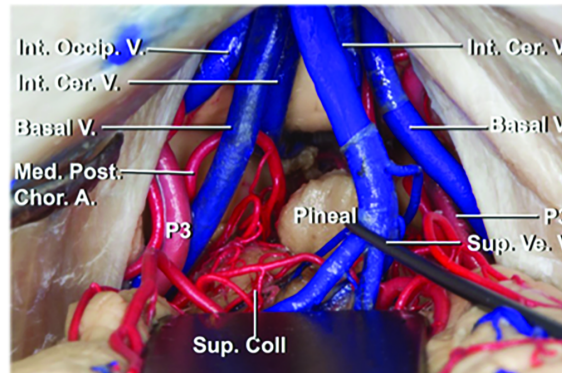

Paramedian



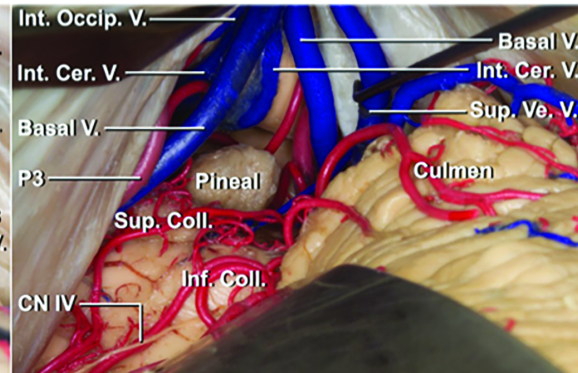

A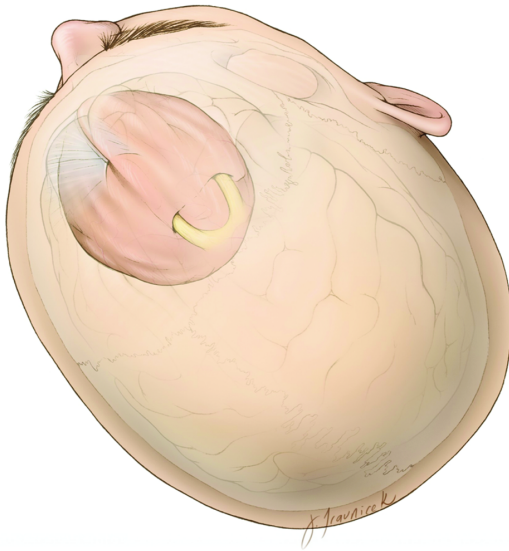 **B**