

Fetal MRI in the Identification of a Fetal Ventral Wall Defect Spectrum

Peter W. Coleman, MD¹ Megan B. Marine, MD² Jennifer N. Weida, MD³ Brian W. Gray, MD⁴
Deborah F. Billmire, MD⁴ Brandon P. Brown, MD, MA²

¹Department of Radiology and Imaging Sciences, Indiana University School of Medicine, Indianapolis, Indiana

²Department of Radiology and Imaging Sciences, Indiana University School of Medicine, Indianapolis, Indiana

³Department of Obstetrics and Gynecology, Indiana University School of Medicine, Indianapolis, Indiana

⁴Department of Surgery, Indiana University School of Medicine, Indianapolis, Indiana

Address for correspondence Brandon Brown, MD, MA, Department of Radiology and Imaging Sciences, Indiana University School of Medicine, 705 Riley Hospital Drive, Room 1053, Indianapolis, IN 46202 (e-mail: brpbrown@iupui.edu).

Am J Perinatol Rep 2018;8:e264–e276.

Abstract

Objective To ascertain if useful criteria for prenatal diagnosis of fetal ventral body wall defects (VBWDs) exists by reviewing published literature on diagnosis of VBWD as compared with our own diagnostic experience.

Study Design A comprehensive literature review of diagnostic criteria of fetal VBWD including pentalogy of Cantrell (POC), omphalocele, exstrophy, imperforate anus, spina bifida (OEIS), cloacal exstrophy, limb–body wall complex (LBWC), and body stalk anomaly was performed followed by a retrospective review of all fetal magnetic resonance imaging (MRI) examinations from our medical center over a 2-year period.

Results Classically, OEIS is omphalocele, bladder exstrophy, imperforate anus, and spina bifida. POC is defects of the supraumbilical abdomen, sternum, diaphragm, pericardium, and heart. LBWC is two of the following: exencephaly or enencephaly with facial clefts, thoracoschisis or abdominoschisis, and limb defects. Twenty-four cases of VBWD on MRI over a 24-month period were identified with seven cases involving defects of additional organ systems. Six of these seven cases demonstrated findings from two or more of the traditional diagnoses POC, OEIS, and LBWC making diagnosis and counseling difficult.

Conclusion There is a lack of consensus on useful diagnostic criteria within the published literature which is reflected in our own diagnostic experience and poses a challenge for accurate prenatal counseling.

Keywords

- OEIS
- cloacal exstrophy
- limb–body wall complex
- body stalk anomaly
- pentalogy of Cantrell
- fetal MRI

Fetal ventral body wall defects (VBWDs) comprise a range of congenital malformations of widely varying severity and prognosis. Some can be isolated and relatively straightforward, involving high rates of survival to delivery and successful postnatal surgical repair, such as uncomplicated gastroschisis.¹ Others involve abnormalities of multiple organ systems and have been described as uniformly fatal, such as limb–body wall complex (LBWC).² Several entities

previously thought to be unique, such as cloacal exstrophy and omphalocele, exstrophy, imperforate anus, spina bifida (OEIS) complex, are now regarded by many as one and the same.³ Conversely, some conditions initially thought to be represented by a single phenotype, such as pentalogy of Cantrell (POC), have recently been described as having partial presentations.^{4,5} Distinct from uncomplicated omphalocele, which has its own unique developmental

received
May 3, 2018
accepted after revision
September 17, 2018

DOI <https://doi.org/10.1055/s-0038-1675353>.
ISSN 2157-6998.

Copyright © 2018 by Thieme Medical Publishers, Inc., 333 Seventh Avenue, New York, NY 10001, USA.
Tel: +1(212) 584-4662.

License terms



pathophysiology and association with abnormal karyotypes, other types of VBWD involve some degree of failure of fusion of the lateral and craniocaudal body folds around the umbilical ring during the 5th and 6th weeks of gestation. While a few sources have suggested there may be a genetic basis for certain types of these VBWD,⁶ the majority indicates that these patients nearly always have a normal karyotype.⁷⁻⁹

With improvements in prenatal diagnostic methods, VBWDs are now often detected earlier in utero. Consequently, an interdisciplinary team of maternal-fetal medicine (MFM) physicians, neonatologists, pediatric surgeons, pediatric radiologists, and various other subspecialists can be involved in diagnosis, prognostication, and family counseling. Aberrations of the fetal ventral body wall can be detected in the late first or early second trimester, during screening ultrasound (US). At our center, this typically leads to a referral to MFM and subsequent expert US. Further evaluation with fetal magnetic resonance imaging (MRI) is performed for cases in which the diagnosis is in question, lung and/or herniated organ volume measurement are desired, or suspected neurological anomalies require further characterization.

Diagnosis is often not in question when the VBWD is an isolated defect such as gastroschisis or bowel-only omphalocele. However, when the defect is more complex, involving the thorax, pelvis, neural tube, limbs, or genitourinary system, there can be greater diagnostic difficulty. While there are certainly some published case reports and case series describing patients whose imaging findings fit neatly within established diagnostic criteria, many others do not. For these other cases, the findings may straddle multiple diagnoses or may be best described as “hybrid.” Indeed, many cases initially published as representative of a certain VBWD were later critiqued in subsequent reports as having been misclassified. Similarly, multiple retrospective studies that reanalyzed prenatal imaging found high discrepancy rates between the clinical imaging report and the diagnosis reached during the study.^{7,10-13} This apparent lack of consensus raises questions regarding the benefit of too rigid and adherence to the traditional diagnostic categories within the range of VBWD. Further, a review of recent cases encountered within our own prenatal diagnostic clinic confirms the disparate reports in the literature, and the theme that many patients present with overlapping features of different VBWD. The practice of prenatal diagnosis depends on the ability to counsel families appropriately regarding expected outcomes, and we suggest that the current paradigm is too dependent on rigid diagnostic categories that do not account for those hybrid cases frequently reported in the literature and seen in our own cohort.

Materials and Methods

The Institutional Review Board of our academic health care system approved this retrospective imaging study with waiver of written participant consent.

Literature Review

An extensive review of the literature was performed. First, recent articles pertaining to the radiologic diagnosis of VBWDs were identified through a PubMed search of “diagnosis” AND each key phrase: “pentology of Cantrell” (155 results), “OEIS” (60 results), “cloacal exstrophy” (214 results), “limb-body wall complex” (69 results), and “body stalk anomaly” (BSA) (56 results). These were reviewed and a subset of publications which focused on prenatal imaging diagnosis was identified and summarized. Further critical review determined the seminal papers for each diagnosis, from which a narrative of the diagnostic history of each entity was produced. Next, case reports and case series gathered in the initial PubMed search of each entity were systematically reviewed to collate diagnostic criteria, common findings, and reported findings (→Table 1 and →Fig. 1).

Case Series

The institutional radiology database was queried for MRI of pregnant females over a 24-month period from January 2016 to January 2018. A total of 364 studies were identified, 24 (6.5%) of which demonstrated findings of VBWD. Cases of isolated omphalocele and gastroschisis were excluded, leaving a total of 7 out of 24 (29%) studies.

Review of these imaging examinations revealed that MRI was performed for a variety of clinical indications including concern for fetal pathology, suspected morbidly adherent placenta, or concern for maternal intra-abdominal inflammatory process.

Maternal clinical and demographic information were obtained from retrospective chart review, including maternal age, gestational age (GA), parity, race, health conditions, and medications used during pregnancy. Clinical information about the fetus was obtained from chart review and included: maternal parity and pertinent medical history, findings on prenatal US and prenatal MRI, GA at the time of these studies, results of genetic testing, GA at delivery, delivery history, placenta pathologic examination results, intrapartum and neonatal outcomes, surgical interventions and intraoperative findings, mortality, and autopsy results.

US imaging studies were performed via transabdominal technique via GE Voluson 730 (GE Electric Medical System, Milwaukee, WI) with an abdominal convex probe of 3.5 MHz.

MRI studies were obtained from a Siemens 3.0 tesla scanner (MAGNETOM Skyra; Siemens, Erlangen, Germany). Exact pulse sequences differed depending on the indication for MRI, but included half-Fourier acquisition single-shot fast spin-echo, balanced steady-state free precession, T1 spoiled gradient echo, echo planar imaging, and diffusion-weighted imaging. All scans utilized included three planes of imaging.

Results

Seven cases of prenatal MRI were identified for review. The MRI examinations were performed between 25 and 37 weeks' GA. For each case, GA at MRI, prenatal imaging diagnosis, GA at birth, delivery type, Apgar score (when applicable), length of neonatal hospital stay, type of neonatal

Table 1 Reported fetal findings by diagnosis

OEIS complex/cloacal exstrophy	
Diagnostic criteria	Four key criteria in the acronym
	Omphalocele
	Exstrophy of the bladder
	Imperforate anus
	Spina bifida
Proposed common findings	Kidney malformations (up to 60% of cases ⁴⁹)
	Hydroureter ^{49,50}
	Hydronephrosis ^{49–51}
	Congenital megaureter ^{16,52}
	Pelvic kidney ^{16,53,54}
	Duplex kidney ^{16,54}
	Renal dysplasia ^{51,55}
	Cystic dysplasia ^{16,49,50}
	Renal agenesis ^{49,50,52,55–57}
	Limb anomalies
	Clubfoot with vertical talus ⁵⁰
	Limb length discrepancy ⁵³
	Bilateral clubfeet ^{16,53,56}
	Neural tube defects ^{57,58} (70% of cases ⁴⁹)
	Spina bifida, myelocystocele ⁴⁹
	Terminal myelocystocele ^{16,53,54}
	Lumbosacral spina bifida ^{51,56}
	Hindbrain herniation, lipomyelomeningocele ¹⁶
	Omphalocele ^{16,52,54–56}
	Spine abnormalities
	Kyphoscoliosis ^{49,50}
	Sacral hemivertebra ⁵⁵
	Pubic diastasis ⁵¹
	Missing bladder ^{16,51–54,56}
	Single umbilical artery ^{16,52,54,55}
	Abnormality of external genitalia ^{16,54}
	Hypospadias ⁵⁵
	Bifid corporal bodies ⁵³
	Duplicated vagina, bifid scrotum, micropenis ⁵⁶
	Ambiguous genitalia ⁵¹
Case reports	Intrinsic cardiac abnormalities
	Moderate PDA, small PFO, mild tricuspid regurgitation ⁵⁴
	ASD, atrioventricular valve, unroofed coronary sinus, persistent L SVC, LVH ⁵⁵
	Single right ventricle ⁵⁶
Pentalogy of Cantrell	
Diagnostic criteria	Five distinct criteria, partial cases may have fewer than five
	Intracardiac abnormalities
	Anterior pericardial defects

Table 1 (Continued)

	Lower sternal defects
	Anterior diaphragmatic defects
	Supraumbilical abdominal wall defects ¹²
Proposed common findings	Ectopia cordis ^{4,8,22,24,26,59}
	Intrinsic cardiac malformations
	ASD ^{4,26,50}
	VSD ^{4,8,24,50}
	Tetralogy of Fallot ^{4,22,24,26,50}
	Left ventricular diverticulum ^{26,50}
	Transposition of the great vessels ²⁶
	Tricuspid atresia, dextrocardia, anomalous cardiac venous return ⁸
	Neural tube defects ^{26,58}
	Midline supraumbilical abdominal wall defect
	Omphalocele ^{4,8,22,26,50,59}
	Diastasis recti abdominis, umbilical hernia, epigastric hernia ⁵⁰
	Ventral hernia, open defect ²⁶
	Supraumbilical hernia ²⁴
	Sternal defects
	Bifid sternum ^{4,26}
	Cleft sternum ^{4,22,24}
	Absence of xiphoid ⁸
	Split sternum ²⁶
	Diaphragmatic defects
	Anterior diaphragmatic hernia ^{4,24,26,59}
	Pericardial defects
	Pericardial hernia ^{4,50}
	Absent pericardium ^{26,59}
	Umbilical cord defects
	Single umbilical artery ^{8,22,60}
	Short cord, hypercoiled cord associated with POC + ectopia cordis ⁸
	Facial defects
	Cleft lip and/or palate ²⁶
Case reports	Aplastic left limb ⁶¹
	Spinal defect ⁶²
	Hypoplastic lung ²⁶
	Bronchopulmonary dysplasia, hypoplastic kidney, cleft lip and palate, pulmonary atresia ⁴
	Gastroschisis, twin reversed arterial perfusion sequence ⁸
	Nonrotation of the midgut, accessory spleen ²²
Limb-body wall complex	
Diagnostic criteria	Two of the following
	Exencephaly or encephalocele with facial clefts
	Thoraco- and/or abdominoschisis
	Limb defects ^{7,63}
	Two distinct phenotypes

(Continued)

Table 1 (Continued)

	Craniofacial defects often with cranioplacental adhesion and or amniotic bands
	No craniofacial defects but abdominal–placental attachment with short/absent umbilical cord and urogenital anomalies ³⁵
	Body stalk anomaly
	Large abdominal wall defect with herniation of abdominal contents into the extraembryonic coelom
	Absent or rudimentary umbilical cord ³⁴
Proposed common findings	Absent/rudimentary/short umbilical cord ^{32,34,47,58}
	Limb anomalies
	Pseudosyndactyly without amniotic bands, oligodactyly, polydactyly, split hand and foot, single bone forelimb, forebone abnormalities, absent limb and limb girdle, absent muscles and arthrogryposis ^{7,63}
	Clubbed feet, single lower limb ³⁴
	Bilateral clubbed feet ³²
	Club foot, rocker bottom foot ⁴⁷
	Neural tube defects ^{46,58}
	Exencephaly or encephalocele ^{7,63}
	Abdominal wall defects
	Abdominoschisis ^{34,64}
	Omphalocele ^{32,39,47}
	Skeletal abnormalities
	Kyphoscoliosis ^{32,34}
	Scoliosis ^{46,47,64}
	Craniofacial abnormalities ^{28,34}
Case reports	Encephalocele, anophthalmia, bilateral cleft lip, thoracic cleft with ectopia cordis, omphalocele, short umbilical cord, single umbilical artery ³⁹
	Ectopia cordis ¹¹
	Anencephaly ³²
	Abdominoschisis, diaphragmatic defect ³⁹
	Agenesis of the anal canal, agenesis of the genitourinary tract, hypoplastic lungs ⁶⁴
	Absent diaphragm, bowel atresia, renal agenesis, anal atresia, no external genitalia ⁴⁴
	Anal atresia, no external genitalia, no urinary bladder, hypoplastic lungs ⁴⁷

Abbreviations: ASD, atrial septal defect; OEIS, omphalocele, exstrophy, imperforate anus, spina bifida; PDA, patent ductus arteriosus; PFO, patent foramen ovale; SVC, superior vena cava.

surgical repair, surgical diagnosis, pathologic diagnosis, and ultimate disposition are discussed later.

Case 1

A 35-year-old G4P2012 patient with two prior cesarean sections had a routine prenatal US at 18 + 4 weeks at an outside hospital showing multiple congenital anomalies including ventral wall defect. A prenatal MRI was performed at 19 + 4 weeks to further refine the diagnosis, and expert US was performed at 29 + 2 weeks which showed: (1) a septated cystic structure at fetal sacrum with no Doppler flow, (2) abdominal wall defect containing liver, and (3) empty right renal fossa with a right pelvic kidney. MRI examinations showed: (1) an abdominoschisis containing

liver and bowel, (2) pelvic right kidney, (3) splaying of the bladder into hemimasses, (4) sacral myelocystocele, (5) thoracic kyphosis (butterfly vertebra), and (6) hypogenesis of the corpus callosum. Calculated lung volumes were 70% of predicted and invasive placenta previa was noted. Amniocentesis showed XY with no chromosomal abnormalities and a microarray was normal. Overall, the findings suggested a diagnosis of OEIS, and the patient was counseled accordingly.

Delivery was at 35 + 5 weeks via cesarean section, and the neonate had a birth weight of 2,810 g with Apgar scores of 1, 1, and 5 at 1 minute, 5, and 10 minutes, respectively. There was a three-vessel umbilical cord. Several days after birth, the neonate underwent surgery to tubularize the colon, form an end colostomy, and reapproximate the

	OEIS Complex/ Cloacal Exstrophy	Limb-Body Wall Complex/ Body Stalk Anomaly	Pentalogy of Cantrell
Midline Abdominal Wall Defect	D	D	D
Abdominoschisis	D	C	D
Neural Tube Defects	D	D	R
Limb Anomalies	C	D	R
Intrinsic Cardiac Abnormality	R	R	D
Umbilical Cord Defects	C	C	C
Normal Karyotype	C	C	C
Spine Abnormalities	C	C	R
Kidney Malformation	C	R	R
Imperforate Anus	D	R	
Missing Bladder	D	R	
Abnormality of External Genitalia	C	R	
Diaphragm Defects		R	D
Pericardial Defects		R	D
Sternal Defects		R	D
Ectopia Cordis		R	C
Feto-Placental Attachment		D	C
Cleft Lip and/or Palate		D	R
D = Diagnostic Criteria	C = Commonly Seen	R = Case Reports Include	

Fig. 1 Overlap of findings for OEIS complex/cloacal exstrophy, limb-body wall complex/body stalk anomaly, and pentalogy of Cantrell graphically represented. OEIS, omphalocele, exstrophy, imperforate anus, spina bifida.

bladder halves. At that time, the patient was noted to have a short colonic segment with two appendices, giant abdominoschisis, and pelvic findings of OEIS. The patient spent time admitted to the neonatal intensive care unit (NICU) and had a recovery complicated by return to the operating room for resection of a bowel stricture. The patient remains alive.

Case 2

A 29-year-old G3P2 patient with a history of preterm labor had routine prenatal US showing ventral wall defect, which led to prenatal MRI at 28 + 2 weeks (►Fig. 2) showing: (1)

giant abdominoschisis with fusion of the hernia sac to the placenta, (2) covered lumbosacral myelomeningocele, (3) unilateral renal agenesis, (4) nonvisualized bladder with “elephant trunk” appearance of the ileum between hemibladder masses, (5) narrow thoracic cavity, (6) focal scoliosis with hemivertebra, (7) a shortened umbilical cord, (8) suspected hypoplastic sternum, (9) small defect in the anterior left hemidiaphragm and potentially in the diaphragmatic pericardium with inferior displacement of the heart, (10) complete absence of the right lower extremity, and (11) hypoplastic left foot and partial amputation of the left tibia.

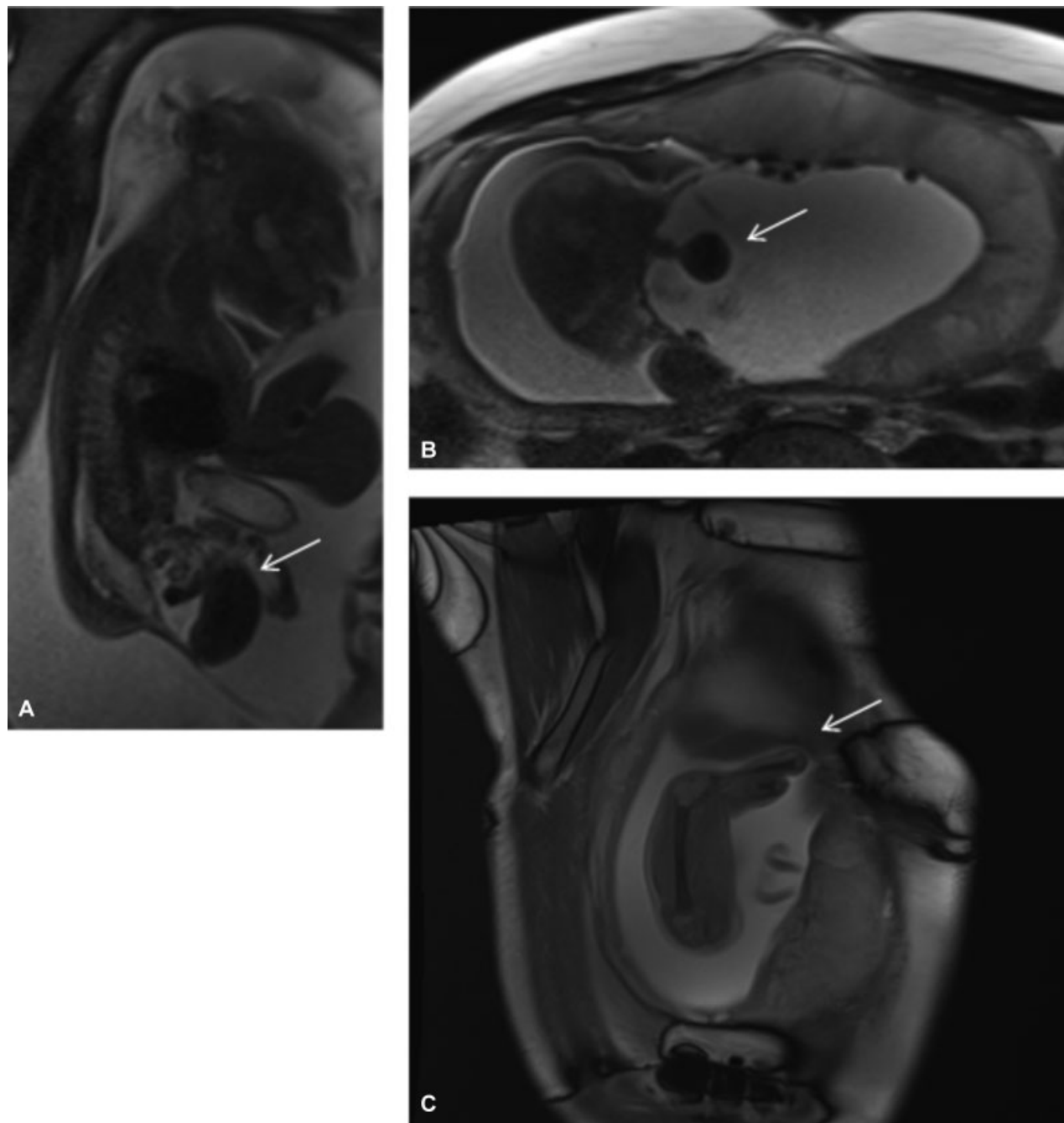

Fig. 2 Case 2 sagittal (A, C) and axial (B) SSFSE MRIs. (A, B) No fluid-filled bladder, with “elephant trunk” midline loop of bowel and lateralized hemibladder masses. (C) Amputated lower limb in patient with myelomeningocele and nonvisualized bladder. MRI, magnetic resonance imaging; SSFSE, single-shot fast spin-echo.

Calculated lung volumes were 40% of predicted. The patient was referred to our fetal center, and expert prenatal US at 31 + 1 weeks showed similar findings including: (1) abdominoschisis with membrane adherent to the placenta, (2) a majority of the abdominal contents herniating through the defect, (3) absent right lower extremity and hemipelvis, (4) abnormalities of the distal bones of the left lower extremity, (5) a closed myelomeningocele, and (6) nonvisualized bladder and genitalia. Cell-free DNA analysis suggested a male fetus with low risk for aneuploidy. Given the highly complex and varied findings, and especially given the pulmonary hypoplasia, the patient was counseled that the prognosis was guarded.

Delivery was at 33 + 4 weeks via emergent cesarean section at an outside hospital due to premature labor. The neonate was unable to be adequately ventilated, and died at 6 hours after birth secondary to extreme metabolic and respiratory acidosis. An autopsy was not performed.

Case 3

A 32-year-old G2P0101 patient with hypothyroidism and history of preterm premature rupture of membranes was referred to our center for ventral wall defect, and received expert prenatal US at 29 + 3 weeks which showed: (1) splayed lower spine with intact skin, (2) bilateral talipes equinovarus, (3) nonvisualized bladder, and (4) two-vessel cord. Follow-up prenatal MRI at 31 + 5 weeks showed: (1) infraumbilical abdominoschisis, (2) nonvisualized bladder with hemibladder masses externally, (3) poorly formed external genitalia, (4) lumbosacral myelomeningocele, (5) bilateral talipes equinovarus deformity, and (6) two-vessel cord. The patient did not desire genetic testing. The constellation of findings was most suggestive of OEIS, and the patient was counseled accordingly.

Delivery was at 35 + 4 weeks via urgent cesarean section for breech position and preterm labor. The male neonate was transferred to the NICU. At several days of life, the neonate underwent surgery to form an ostomy and reapproximate the bladder halves. Repair of the lipomyelomeningocele and tethered cord was conducted months later. Bilateral pelvic osteotomies with additional iliac closing wedge were done at 13 months of age and surgery to form an ileovesicostomy was done at 14 months of age. The infant is currently alive and continues follow-up in the urology and spina bifida clinics.

Case 4

A 28-year-old G2P1001 patient had a routine prenatal US at 18 + 0 weeks which showed: (1) a ventral wall defect with liver and bowel extrusion, (2) nonvisualized bladder, (3) possible early ectopia cordis with a structural cardiac abnormality, (4) short umbilical cord which traveled directly from the anterior placenta to the herniated organs, (5) motion of fetal extremities but not of the fetal body, (6) scoliosis, and (7) a right talipes equinovarus deformity. A prenatal MRI at 28 + 5 weeks showed: (1) nonvisualized bladder with "elephant trunk" appearance of the ileum between hemibladder masses, (2) infraumbilical abdominoschisis with fusion of the hernia sac to the placenta, (3)

lumbosacral myelomeningocele with scoliosis, (4) a right talipes equinovarus deformity, (5) narrowed thoracic cavity, and (6) single umbilical artery with a shortened cord and anomalous fetal insertion (wide separation of the vessels prior to entering the fetal abdominal cavity). Calculated lung volumes were 25% of predicted. Cell-free DNA testing suggested a female fetus with low risk for aneuploidy. Given the highly complex and varied findings, including features of POC, OEIS, and LBWC, and especially given the pulmonary hypoplasia, the patient was counseled that the prognosis was likely to be poor.

Delivery was at 32 + 0 weeks via classical cesarean section for preterm labor, with damage to the ventral hernia sac membrane occurring during delivery, as expected. At immediate neonatal surgical repair, the patient was found to have a large abdominoschisis with exstrophy of bladder and a myelomeningocele covered with skin. She was difficult to ventilate after delivery. A decision for comfort care was made after 6 hours of life and death occurred shortly thereafter. No autopsy was performed.

Case 5

A 25-year-old G2P1 patient with no significant past medical history had a prenatal US at an outside center at 19 + 6 weeks which showed an abdominal wall mass and possible neural tube defect. A prenatal MRI at 22 + 5 weeks showed: (1) an abdominoschisis containing the liver, (2) two-vessel umbilical cord, (3) nonvisualized urinary bladder with hemibladder masses, (4) abnormal male external genitalia, (5) lumbar myelomeningocele, and (6) right renal agenesis. Cell-free DNA testing suggested a male fetus with no other abnormalities. These features were thought to be most compatible with OEIS, and the patient was counseled accordingly. However the pregnancy ended with fetal demise in the second trimester, with delivery at an outside center.

Case 6

A 31-year-old G3P1111 patient had a routine prenatal US at outside center, which showed VBWD. She presented to our center at 24 + 6 weeks and prenatal MRI was performed (→ Fig. 3), showing: (1) abdominoschisis, (2) myelomeningocele, (3) severe scoliosis, (4) talipes equinovarus deformity bilaterally, (5) short umbilical cord, and (6) small thoracic cavity. A second MRI at 28 + 5 weeks redemonstrated the small thoracic cavity. Calculated lung volumes were 17% of predicted. Karyotype from amniocentesis showed XY with no other additional studies ordered. Given these findings, the patient was counseled regarding OEIS as the most likely diagnosis, and given the severe pulmonary hypoplasia, was told that prognosis was poor. The pregnancy ended with fetal demise in the third trimester, with delivery at an outside center.

Case 7

A 24-year-old G1P0 patient with sickle cell trait had a ventral defect found on outside routine prenatal US and underwent prenatal MRI at 21 + 0 weeks which showed: (1) supraumbilical abdominoschisis, (2) suspected mild defect of the

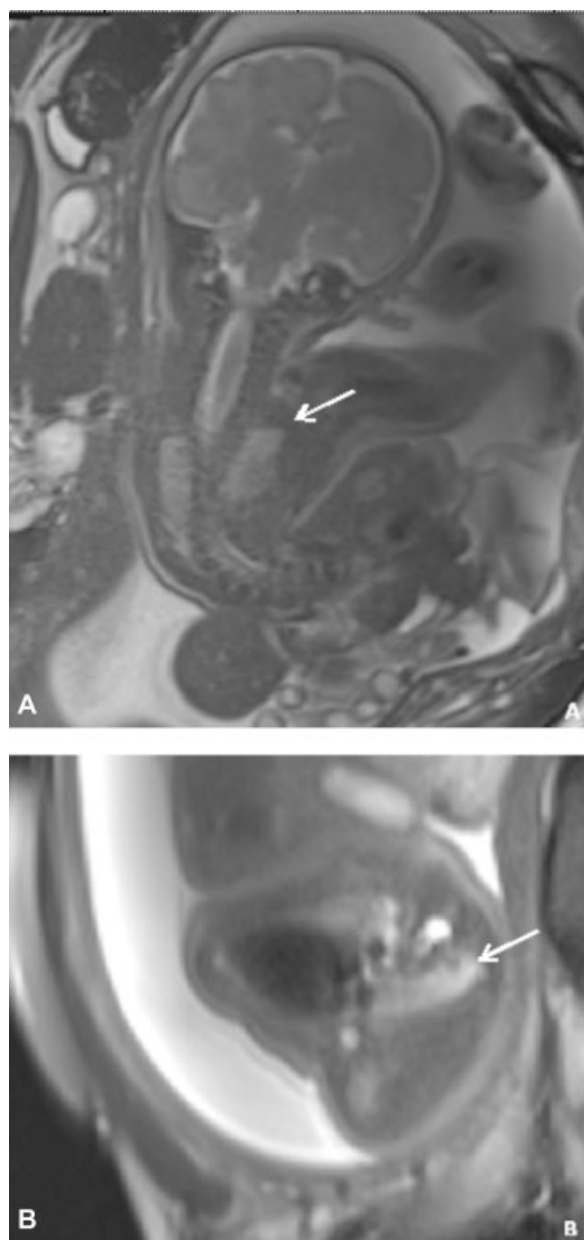

Fig. 3 Case 6 coronal (A) and axial (B) SSFSE MRIs. (A, B) Scoliosis and severely narrowed thoracic cavity, with pulmonary hypoplasia. MRI, magnetic resonance imaging; SSFSE, single-shot fast spin-echo.

anterior diaphragm and lower sternum/chest wall, and (3) small thoracic cavity. Calculated lung volumes were 65% of predicted. An expert prenatal US at 25 + 3 weeks showed: (1) abdominoschisis with liver herniation and (2) malposition of the cardiac apex abnormally anterior in position. No genetic testing was desired. At the time of this case study, the fetus is not yet delivered.

Discussion

One of the earliest published reports of cloacal exstrophy was made in the late 19th century by an Italian teratologist, Dr. C. Taruffi, who also referenced ancient descriptions of perineal congenital anomalies.¹⁴ In 1978, Carey et al

published a case series of 10 patients, the largest to that date, suggesting the name “OEIS complex,” as a simple and accurate moniker.¹¹ Importantly, this article proposed that “OEIS complex is a distinct and clinically recognizable entity of heterogeneous etiology.”¹¹ Indeed, OEISs represented the consistent findings among the cases, but other malformations, such as clubfoot and ambiguous genitalia, were also reported. In a 2001 editorial, Carey clarified OEIS complex and cloacal exstrophy are meant to be synonymous.³ In 1992, a case report from Smith et al asserted OEIS may be the worst form of the exstrophy–epispadias sequence but provided no citation for this claim.⁶ In 1998, Austin et al proposed a set of diagnostic criteria for US, based heavily on the initial observations of Carey et al and moving OEIS from a postnatal to a prenatal diagnosis.¹⁰ They suggested the following major criteria: nonvisualization of the bladder, a large midline infraumbilical anterior wall defect or cystic anterior wall structure (persistent cloacal membrane), abdominoschisis, and lumbosacral anomalies, and minor criteria: lower extremity defects, renal anomalies, ascites, widened pubic arches, a narrow thorax, hydrocephalus, and a single umbilical artery.¹⁰ In 1999, Hamada et al suggested the midline prolapsed ileum visualized on US between the hemibladder masses, termed the “elephant trunk sign,” should be added to Austin et al’s sonographic diagnostic criteria.¹⁵ Calvo-Garcia et al reported a case series of eight patients with cloacal exstrophy suggesting fetal MRI to be useful in the prenatal diagnostic algorithm when US is inconclusive.¹⁶ They also identified specific fetal MRI findings contributing to the diagnosis of cloacal exstrophy.¹⁷

Much of the literature on OEIS is found in urologic journals because these defects are typically repaired and patients are followed up by pediatric urologists. The oft-quoted incidence of OEIS, 1 in 200,000 live births originates in a 1970 five case series with review of cases to date.¹⁸ The incidence of 1 in 400,000 births is from an extrapolation of the rate of bladder exstrophy and relative proportions of vesical exstrophy complex of anomalies in 1986.¹⁹ These incidences have been questioned in case reports.¹³ Recently, a 2011 epidemiologic study from the International Clearinghouse for Birth Defects Surveillance and Research suggested an overall prevalence of 1 in 131,579 with variance by country.²⁰ A survival rate of up to 90% was first reported in a series of 34 patients spanning 1963 to 1986 and published in 1987.²¹

POC was first described by Cantrell et al in a 1958 case series of five patients linked to an additional 16 previously published case reports.¹² In it, they described a syndrome of congenital defects: midline supraumbilical abdominoschisis, lower sternal defect, deficiency of the anterior diaphragm, deficiency of the diaphragmatic pericardium, and intracardiac abnormalities. These constitute the five findings necessary for a diagnosis. Notably, ectopia cordis is not necessary for diagnosis but is often seen in POC and is considered a poor prognostic factor.^{4,22} In 1972, Toyama published a case report and review of 60 purported cases of POC, in which they suggest diagnosing incomplete expression as a variant of the syndrome.⁵ Thus, a neonate with partial POC may present with only two, three, or four of the necessary five

defects. In 1998, Vazquez-Jimenez et al conducted an extensive review of the literature, compiling 153 purported cases of POC and reviewing the spectrum of malformations.²³ US, the mainstay of prenatal imaging, is most frequently used to assist in the diagnosis of POC.^{22,24} Siles et al noted that pericardial effusion was a helpful indicator of a pericardial defect in a three case series of POC.²⁵ In 2007, McMahon et al reported the use of combined fetal MRI and fetal echocardiography to guide prenatal planning.²⁴ US was considered more useful than MRI for assessing sternal and pericardial defects. The incidence of POC, which has been quoted at 5.5 in 1 million live births, was first estimated in a case series of five patients from a population in the Baltimore–Washington, DC region of the United States.²⁶ The authors qualified this incidence as a regional estimate. Other descriptions in the literature suggest estimates ranging from 1 in 6,500 to 1 in 200,000 births.²² The latter is derived from the 5.5 in 1 million estimate, while the former originates from a Finnish group who assumed seven cases in 7 years represented the total live birth incidence of POC in Finland.²⁷

LBWC was first reported in the European literature at the start of the 20th century. Van Allen et al are widely cited as the first to put forward discrete diagnostic criteria for LBWC in a case series of 25, published in 1987.⁷ They based their diagnosis on two of the three following findings: (1) exencephaly or encephalocele with facial clefts, (2) thoraco- and/or abdominoschisis, and (3) limb defect. Initially, LBWC was regarded as distinct from a similar diagnosis, BSA. Embryologically, the “body stalk” is seen early in development, connecting the embryo to the placenta in early life and is composed of extraembryonic somatic mesoderm and the three umbilical vessels.²⁸ Abnormal persistence of this connection has been termed “BSA,” and in a 1992 case report, Giacoia suggested absence of the umbilical cord and fusion of the organ containing membranous sac to the placenta as key findings in BSA.²⁹ Although not clear in the literature as to when, at some point many authors began to assert that LBWC was equivalent with BSA.^{30–33} Other sources state that these are distinct entities on the same spectrum, and some have presented criteria on how to differentiate the two. Namely, BSA will not have extremity defects.³⁴

In 1993, based on a review of current literature, Russo et al suggested LBWC presents with two distinct phenotypes. In this description, the first has two specific findings: (1) encephalocele or exencephaly, always associated with facial cleft, and (2) amniotic bands and/or broad amniotic adhesion between the cranial defect and the placenta. The second phenotype will not have the aforementioned findings, but often presents with (1) urogenital anomalies, (2) anal atresia, (3) lumbosacral meningocele, and (4) placental abnormalities such as an intact amnion, short cord, and persistence of the extraembryonic coelom.³⁵ This nomenclature has been invoked as a valid method to classify LBWC defects by multiple subsequent authors. US is frequently cited as an effective prenatal diagnostic modality for this condition,^{28,30,32–34} and Sahinoglu et al put forth sonographic criteria for three phenotypes of LBWC based on a case series of six.³⁶ Recently, Aguirre-Pascual et al noted fetal MRI to be

useful as an adjunct diagnostic modality to US in the prenatal characterization of LBWC.³⁷ LBWC has also been included as one manifestation of the amniotic band sequence, an idea first proposed by Torpin in 1965.^{38,39} However, in 1989, a case series of four by Hartwig et al challenged this relationship, saying that malformations of LBWC are better explained by a malfunction in the ectodermal placodes.⁴⁰ Recently, Moerman et al argued that amniotic band sequence and LBWC represent discrete entities which have pathogenic overlap as opposed to spectrums of the same disease.⁴¹ Given the large number of cases with normal karyotype, many authors have proposed a multiple hit phenomenon.^{42,43} However, in 2011, Hunter et al described an overview of the many diverse theories and made a case for a primary mechanism.⁴³ LBWC is considered by most authors to be uniformly fatal with a purported incidence of 1 in 4,000, though no source is given for this.⁴⁴

The precise pathogenesis of these three entities remains unknown, though frequently debated. Many theories have been proposed but none has been validated. Many of the case reports in the literature contain, within a single patient, features from two or more of these diagnoses or overlapping features from multiple diagnoses. Given this, some have proposed that these conditions are less likely to be distinct diagnostic categories with unique pathophysiologic mechanisms, but rather more likely to represent multiple points along a continuous spectrum. This would also mirror proposals by Smrcek et al and Hunter et al who each suggested that the numerous manifestations of VBWD are likely to reflect variations of aberrant cephalic, caudal, and/or lateral folding, thus giving rise to subsequent patterns of maldevelopment.^{30,43}

As a clear example, consider the following two sets of criteria which have been asserted as diagnostic of OEIS and type 2 LBWC (–Table 2). OEIS is described as omphalocele/exstrophy of the bladder/imperforate anus/spina bifida, while type 2 LBWC is described as abdominoschisis/urogenital anomalies/anal atresia/lumbosacral meningocele.

The remarkable similarity of these two sets of criteria confuses the diagnostic process. Of even greater concern is that the published mortality rates of these two conditions are incredibly divergent, frequently reported as ~10% for OEIS, and as 100% for LBWC.^{2,21} For expectant families, such a wide range of supposed outcomes severely limits the ability of the perinatal care team to provide proper counseling.

Table 2 Comparison of diagnostic criteria for OEIS complex and type 2 LBWC

OEIS complex ¹¹	Type 2 LBWC ³⁵
Omphalocele	Abdominoschisis
Exstrophy of the bladder	Urogenital anomalies
Imperforate anus	Anal atresia
Spina bifida	Lumbosacral meningocele

Abbreviations: LBWC, limb–body wall complex; OEIS, omphalocele, exstrophy, imperforate anus, spina bifida.

Our case series and review of the literature demonstrate that it can be extremely challenging to fit a newly diagnosed fetal VBWD into the existing diagnostic categories. Numerous reported cases of VBWD (►Fig. 4), rather than fitting completely into one of the traditional diagnostic silos, instead span across more than one of these diagnoses.^{31,42,45–48} In our own cohort, six of the seven complicated VBWD cases encountered over a 24-month period demonstrated just such a hybrid constellation of findings. The traditional diagnostic categories may obscure more than they reveal.

We believe that the current paradigm depends too heavily on creating distinctions, when many cases seem to fall

somewhere between two or more of the traditional diagnostic categories. This is especially clear given the published literature on this topic is far from uniform agreement. Perhaps most importantly, we need to consider what approach would be most clinically relevant.

Further, although many of the patients in our cohort exhibited diverse findings related to multiple diagnoses, six of the seven had findings that correlated well with the diagnostic criteria for cloacal exstrophy/OEIS. Given the published incidence of around 1 in 200,000 live births, this would mean that six cases in 24 months would represent a startlingly high rate to a region in the United States which has a total of around 30,000 deliveries annually. An alternative

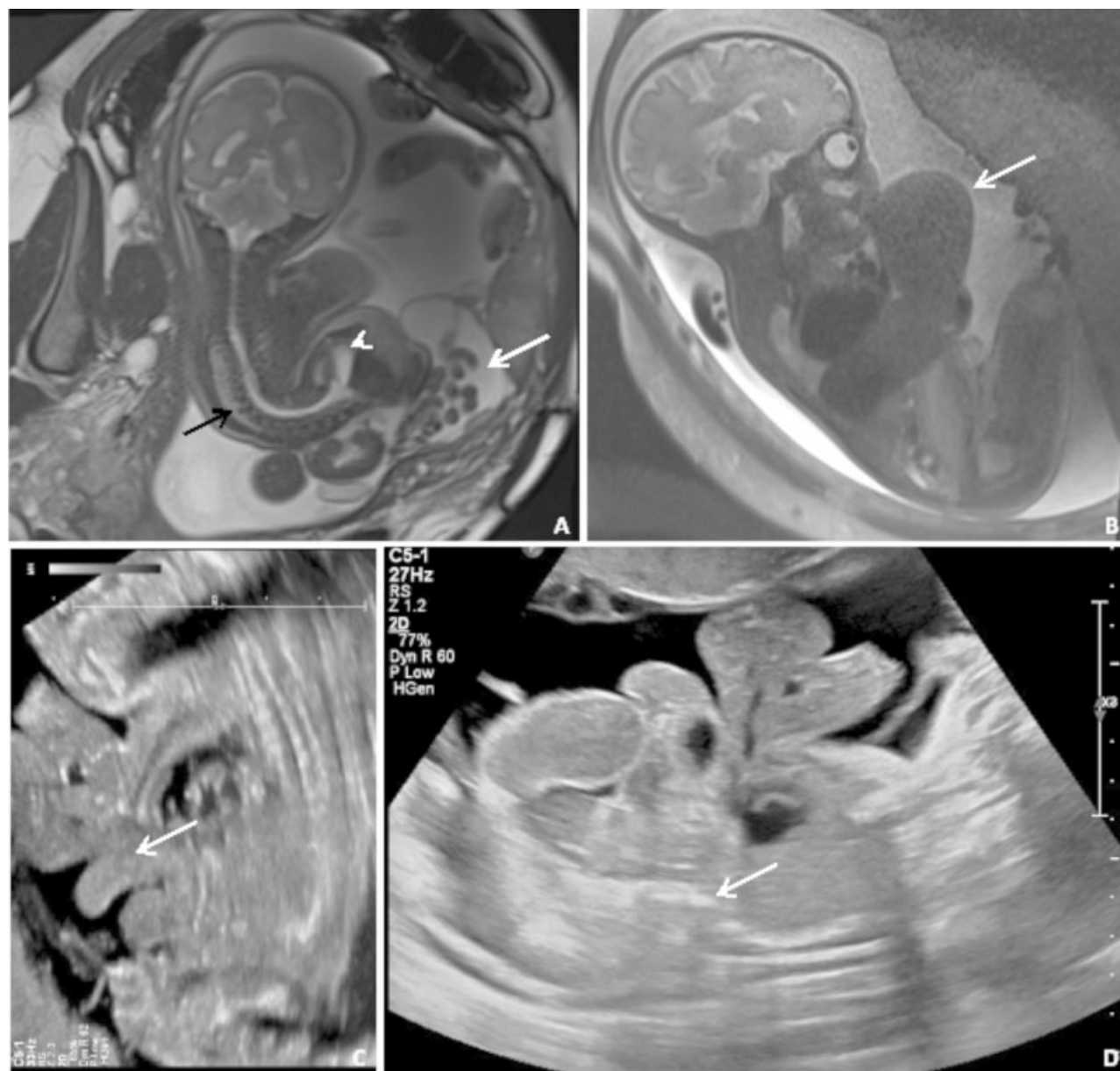

Fig. 4 Coronal SSFP (A) and sagittal SSFE (B) MRIs and two transabdominal ultrasound images of several older cases from our center. (A) Severe scoliosis (black arrow), abdominoschisis (white arrow), and meningocele (short arrow), but without body wall fusion. (B) Supraumbilical defect (white arrow) and absent bladder. (C) “Elephant trunk” sign representing prolapsed terminal ileum. (D) Fetal fusion to the placenta (white arrow) with large abdominoschisis. MRI, magnetic resonance imaging; SSFP, steady-state free precession; SSFE, single-shot fast spin-echo.

interpretation would be to recognize multiple of the cases in our cohort as hybrid, and not as completely representative of classic OEIS.

More importantly, we found that outcomes correlated much more closely with pulmonary development. In our recent cohort, the prenatal identification of pulmonary hypoplasia was quite useful, given that our two survivors (cases 1 and 3) had no documented hypoplasia on prenatal imaging, and three of the four patients who died (cases 2, 4, and 6) had pulmonary hypoplasia with lung volumes ranging from 17 to 40% of expected.

The size of our patient cohort and the relative infrequency of many of the diagnoses discussed here is a limitation of this review and analysis. Further, there are inherent limitations to any analysis of prenatal diagnosis of VBWD given the lack of diagnostic consensus in the literature, unknown etiology, and absence of confirmatory testing.

Conclusion

Our experience with these complex cases of VBWD reveals that they are most appropriately understood as existing along a spectrum of anomalies arising from failure of the lateral and craniocaudal folds to close appropriately early in gestation. Further, our analysis of the published literature on this topic demonstrates no clear consensus on how to optimally diagnose those cases which straddle the traditional diagnostic categories of OEIS/cloacal exstrophy, LBWD/BSA, and POC.

We propose a prenatal diagnostic process that values prognostication and planning over classification. Key objectives of prenatal diagnosis are to appropriately counsel families, plan for safe delivery, and direct immediate neonatal management. Any diagnostic categorization should be at the service of these goals.

At best, a rigid dependence on formal categories can lead to a confusing misnaming of disease, but at worst, it can result in serious prognostic inaccuracies and lead to increased distress for families seeking care. As an alternative, we call for the development of a more descriptive diagnostic approach, depending on type and volume of organ herniation, degree of pulmonary hypoplasia, and presence of head, body, or hernia membrane fusion to the placenta. Future prospective studies will be needed to further elucidate what imaging findings are most predictive of outcome.

Note

No funding sources supported this work. The authors have no disclosure.

References

- Feldkamp ML, Botto LD, Byrne JLB, Krikov S, Carey JC. Clinical presentation and survival in a population-based cohort of infants with gastroschisis in Utah, 1997-2011. *Am J Med Genet A* 2016; 170A(02):306-315
- Emanuel PG, Garcia GI, Angtuaco TL. Prenatal detection of anterior abdominal wall defects with US. *Radiographics* 1995;15(03): 517-530
- Carey JC. Exstrophy of the cloaca and the OEIS complex: one and the same. *Am J Med Genet* 2001;99(04):270
- Kaul B, Sheikh F, Zamora IJ, et al. 5, 4, 3, 2, 1: embryologic variants of pentalogy of Cantrell. *J Surg Res* 2015;199(01):141-148
- Toyama WM. Combined congenital defects of the anterior abdominal wall, sternum, diaphragm, pericardium, and heart: a case report and review of the syndrome. *Pediatrics* 1972;50(05): 778-792
- Smith NM, Chambers HM, Furness ME, Haan EA. The OEIS complex (omphalocele-exstrophy-imperforate anus-spinal defects): recurrence in sibs. *J Med Genet* 1992;29(10):730-732
- Van Allen MI, Curry C, Gallagher L. Limb body wall complex: I. Pathogenesis. *Am J Med Genet* 1987;28(03):529-548
- Brochut A-CM, Baumann MU, Kuhn A, et al. Pentalogy or hexalogy of Cantrell? *Pediatr Dev Pathol* 2011;14(05):396-401
- Ueda H, Miyamoto T, Minase G, Sengoku K. Prenatal diagnosis of a body stalk anomaly by a combination of ultrasonography and foetal magnetic resonance imaging. *J Obstet Gynaecol* 2017;37(07):946-947
- Austin PF, Homsy YL, Gearhart JP, et al. The prenatal diagnosis of cloacal exstrophy. *J Urol* 1998;160(3 Pt 2):1179-1181
- Carey JC, Greenbaum B, Hall BD. The OEIS complex (omphalocele, exstrophy, imperforate anus, spinal defects). *Birth Defects Orig Artic Ser* 1978;14(6B):253-263
- Cantrell JR, Haller JA, Ravitch MM. A syndrome of congenital defects involving the abdominal wall, sternum, diaphragm, pericardium, and heart. *Surg Gynecol Obstet* 1958;107(05):602-614
- Keppler-Noreuil K, Gorton S, Foo F, Yankowitz J, Keegan C. Prenatal ascertainment of OEIS complex/cloacal exstrophy - 15 new cases and literature review. *Am J Med Genet A* 2007;143A(18): 2122-2128
- Taruffi C. *Storia Della Teratologia*. Vol 7. Bologna, Italy: Regia Tipografia; 1894
- Hamada H, Takano K, Shiina H, Sakai T, Sohda S, Kubo T. New ultrasonographic criterion for the prenatal diagnosis of cloacal exstrophy: elephant trunk-like image. *J Urol* 1999;162(06): 2123-2124
- Calvo-Garcia MA, Kline-Fath BM, Rubio EI, Merrow AC, Guimaraes CV, Lim F-Y. Fetal MRI of cloacal exstrophy. *Pediatr Radiol* 2013;43(05):593-604
- Calvo-Garcia MA, Kline-Fath BM, Levitt MA, et al. Fetal MRI clues to diagnose cloacal malformations. *Pediatr Radiol* 2011;41(09): 1117-1128
- Tank ES, Lindenauer SM. Principles of management of exstrophy of the cloaca. *Am J Surg* 1970;119(01):95-98
- Ziegler M, Duckett J, Howell C. Cloacal exstrophy. In: Welch K, Randolph J, Ravitch M, O'Neil J, Rowe M, eds. *Pediatric Surgery*. Chicago: Year Book Medical Publishers; 1986:764-771
- Feldkamp ML, Botto LD, Amar E, et al. Cloacal exstrophy: an epidemiologic study from the International Clearinghouse for Birth Defects Surveillance and Research. *Am J Med Genet C Semin Med Genet* 2011;157C(04):333-343
- Hurwitz RS, Manzoni GA, Ransley PG, Stephens FD. Cloacal exstrophy: a report of 34 cases. *J Urol* 1987;138(4 Pt 2):1060-1064
- Desselle C, Herve P, Toutain A, Lardy H, Sembely C, Perrotin F. Pentalogy of Cantrell: sonographic assessment. *J Clin Ultrasound* 2007;35(04):216-220
- Vazquez-Jimenez JF, Muehler EG, Daebritz S, et al. Cantrell's syndrome: a challenge to the surgeon. *Ann Thorac Surg* 1998; 65(04):1178-1185
- McMahon CJ, Taylor MD, Cassady CI, Olutoye OO, Bezold LI. Diagnosis of pentalogy of Cantrell in the fetus using magnetic resonance imaging and ultrasound. *Pediatr Cardiol* 2007;28(03): 172-175

- 25 Siles C, Boyd PA, Manning N, Tsang T, Chamberlain P. Omphalocele and pericardial effusion: possible sonographic markers for the pentalogy of Cantrell or its variants. *Obstet Gynecol* 1996;87(5 Pt 2):840–842
- 26 Carmi R, Boughman JA. Pentalogy of Cantrell and associated midline anomalies: a possible ventral midline developmental field. *Am J Med Genet* 1992;42(01):90–95
- 27 Vanamo K, Sairanen H, Louhimo I. The spectrum of Cantrell's syndrome. *Pediatr Surg Int* 1991;6(06):429–433
- 28 Goldstein I, Winn HN, Hobbins JC. Prenatal diagnostic criteria for body stalk anomaly. *Am J Perinatol* 1989;6(01):84–85
- 29 Giacoia GP. Body stalk anomaly: congenital absence of the umbilical cord. *Obstet Gynecol* 1992;80(3 Pt 2):527–529
- 30 Smrcek JM, Germer U, Krokowski M, et al. Prenatal ultrasound diagnosis and management of body stalk anomaly: analysis of nine singleton and two multiple pregnancies. *Ultrasound Obstet Gynecol* 2003;21(04):322–328
- 31 Mandrekar SRS, Amoncar S, Banaulikar S, Sawant V, Pinto RGW. Omphalocele, exstrophy of cloaca, imperforate anus and spinal defect (OEIS complex) with overlapping features of body stalk anomaly (limb body wall complex). *Indian J Hum Genet* 2014;20(02):195–198
- 32 Kocherla K, Kumari V, Kocherla PR. Prenatal diagnosis of body stalk complex: a rare entity and review of literature. *Indian J Radiol Imaging* 2015;25(01):67–70
- 33 Bhat A, Ilyas M, Dev G. Prenatal sonographic diagnosis of limb-body wall complex: case series of a rare congenital anomaly. *Radiol Case Rep* 2016;11(02):116–120
- 34 Murphy A, Platt LD. First-trimester diagnosis of body stalk anomaly using 2- and 3-dimensional sonography. *J Ultrasound Med* 2011;30(12):1739–1743
- 35 Russo R, D'Armiento M, Angrisani P, Vecchione R. Limb body wall complex: a critical review and a nosological proposal. *Am J Med Genet* 1993;47(06):893–900
- 36 Sahinoglu Z, Uludogan M, Arik H, et al. Prenatal ultrasonographical features of limb body wall complex: a review of etiopathogenesis and a new classification. *Fetal Pediatr Pathol* 2007;26(03):135–151
- 37 Aguirre-Pascual E, Epelman M, Johnson AM, Chauvin NA, Coleman BG, Victoria T. Prenatal MRI evaluation of limb-body wall complex. *Pediatr Radiol* 2014;44(11):1412–1420
- 38 Torpin R. Amniochorionic mesoblastic fibrous strings and amniotic bands: associated constricting fetal malformations or fetal death. *Am J Obstet Gynecol* 1965;91:65–75
- 39 Zeidler S, Oudesluijs GG, Schoonderwaldt EM, Van Bever Y. Early prenatal disruption; a foetus with features of severe limb body wall sequence, body stalk anomaly and amniotic bands. *Genet Couns* 2014;25(03):315–320
- 40 Hartwig NG, Vermeij-Keers C, De Vries HE, Kagie M, Kragt H. Limb body wall malformation complex: an embryologic etiology? *Hum Pathol* 1989;20(11):1071–1077
- 41 Moerman P, Fryns JP, Vandenbergh K, Lauweryns JM. Constrictive amniotic bands, amniotic adhesions, and limb-body wall complex: discrete disruption sequences with pathogenetic overlap. *Am J Med Genet* 1992;42(04):470–479
- 42 Heyroth-Griffis CA, Weaver DD, Faught P, Bellus GA, Torres-Martinez W. On the spectrum of limb-body wall complex, exstrophy of the cloaca, and urorectal septum malformation sequence. *Am J Med Genet A* 2007;143A(10):1025–1031
- 43 Hunter AGW, Seaver LH, Stevenson RE. Limb-body wall defect. Is there a defensible hypothesis and can it explain all the associated anomalies? *Am J Med Genet A* 2011;155A(09):2045–2059
- 44 D'Souza J, Indrajit IK, Menon S. Limb body wall complex. *Med J Armed Forces India* 2004;60(01):77–80
- 45 Kunapinun N, Treetipsatit J. Discordant anomalies with combined features of pentalogy of Cantrell and OEIS complex: a case report in monochorionic twins. *Fetal Pediatr Pathol* 2017;36(05):357–363
- 46 Vujovic D, Sretenovic A, Raicevic M, et al. Thoracoschisis associated with limb body wall complex. *APSP J Case Rep* 2017;8(03):19
- 47 Prasun P, Behera BK, Pradhan M. Limb body wall complex. *Indian J Pathol Microbiol* 2008;51(02):255–256
- 48 Bijok J, Massalska D, Kucińska-Chahwan A, et al. Complex malformations involving the fetal body wall - definition and classification issues. *Prenat Diagn* 2017;37(10):1033–1039
- 49 Chauvin NA, Epelman M, Victoria T, Johnson AM. Complex genitourinary abnormalities on fetal MRI: imaging findings and approach to diagnosis. *AJR Am J Roentgenol* 2012;199(02):W222–31
- 50 Torres US, Portela-Oliveira E, Braga FdelC, Werner H Jr, Daltro PAN, Souza AS. When closure fails: what the radiologist needs to know about the embryology, anatomy, and prenatal imaging of ventral body wall defects. *Semin Ultrasound CT MR* 2015;36(06):522–536
- 51 Gobbi D, Fascetti Leon F, Tregnaghi A, Gamba PG, Midrio P. Early prenatal diagnosis of cloacal exstrophy with fetal magnetic resonance imaging. *Fetal Diagn Ther* 2008;24(04):437–439
- 52 Yamano T, Ando K, Ishikura R, Hirota S. Serial fetal magnetic resonance imaging of cloacal exstrophy. *Jpn J Radiol* 2011;29(09):656–659
- 53 Clements MB, Chalmers DJ, Meyers ML, Vemulakonda VM. Prenatal diagnosis of cloacal exstrophy: a case report and review of the literature. *Urology* 2014;83(05):1162–1164
- 54 Allam ES, Shetty VS, Farmakis SG. Fetal and neonatal presentation of OEIS complex. *J Pediatr Surg* 2015;50(12):2155–2158
- 55 Kant SG, Bartelings MM, Kibbelaar RE, Van Haeringen A. Severe cardiac defect in a patient with the OEIS complex. *Clin Dysmorphol* 1997;6(04):371–374
- 56 Goto S, Suzumori N, Obayashi S, Mizutani E, Hayashi Y, Sugiura-Ogasawara M. Prenatal findings of omphalocele-exstrophy of the bladder-imperforate anus-spinal defects (OEIS) complex. *Congenit Anom (Kyoto)* 2012;52(03):179–181
- 57 Goyal A, Fishwick J, Hurrell R, Cervellione RM, Dickson AP. Antenatal diagnosis of bladder/cloacal exstrophy: challenges and possible solutions. *J Pediatr Urol* 2012;8(02):140–144
- 58 Chen C-P. Syndromes, disorders and maternal risk factors associated with neural tube defects (III). *Taiwan J Obstet Gynecol* 2008;47(02):131–140
- 59 Liang RI, Huang SE, Chang FM. Prenatal diagnosis of ectopia cordis at 10 weeks of gestation using two-dimensional and three-dimensional ultrasonography. *Ultrasound Obstet Gynecol* 1997;10(02):137–139
- 60 Kubba T, Khalil A, Abu-Rustum R, et al. Prenatal diagnosis of pentalogy of Cantrell at 11–13 weeks: evidence for a hexalogy. *J Obstet Gynaecol* 2013;33(01):85–86
- 61 Cakiroglu Y, Doger E, Yildirim Kopuk S, Babaoglu K, Caliskan E, Yucesoy G. Prenatal diagnosis of Cantrell's pentalogy associated with agenesis of left limb in a twin pregnancy. *Case Rep Obstet Gynecol* 2014;2014:314284
- 62 Gün I, Kurdoğlu M, Müngen E, Muhcu M, Babacan A, Atay V. Prenatal diagnosis of vertebral deformities associated with pentalogy of Cantrell: the role of three-dimensional sonography? *J Clin Ultrasound* 2010;38(08):446–449
- 63 Van Allen MI, Curry C, Walden CE, Gallagher L, Patten RM. Limb-body wall complex: II. Limb and spine defects. *Am J Med Genet* 1987;28(03):549–565
- 64 Chikkannaiah P, Dhumble H, Kangle R, Shekar R. Limb body wall complex: a rare anomaly. *J Lab Physicians* 2013;5(01):65–67