

Cytology Brushing of a Pancreas Cyst Wall for the Diagnosis of Cystic Neuroendocrine Tumor: When FNA Fails

Ihab I. El Hajj, MD, MPH,¹ Robert E. Emerson, MD,² Mohammad Al-Haddad, MD, MSc¹

¹Department of Internal Medicine, Division of Gastroenterology and Hepatology, Section of Interventional Endoscopy, Indiana University School of Medicine, Indianapolis, IN

²Department of Pathology and Laboratory Medicine, Indiana University School of Medicine, Indianapolis, IN

Corresponding author:

Ihab I. El Hajj, MD, MPH
Assistant Professor of Medicine
Indiana University School of Medicine
550 N University Blvd, Suite 1634E
Indianapolis, IN 46204
Phone: 317-274-3255
Fax: 317-948-0164
Email: ielhajj@iu.edu

Case

A 67 year old male patient presented with mid upper abdominal pain for 2 months. No history of pancreatitis or weight loss. Exam was unremarkable. Labs: normal pancreatic and liver enzymes. CT abdomen: 2.5 cm cystic lesion in the body of the pancreas. Upper EUS: unilocular 26 mm cyst, thin wall (1.5 mm), no septations, and no mural nodules. FNA using 19 G needle yielded 3 mLs of thin, straw-colored fluid. Air dried smears were hypocellular on immediate cytology review. Echobrush (Cook Medical Inc., Bloomington, IN, USA) was advanced through the 19 G needle to brush the cyst wall (Fig. 1A). Weakly cohesive cell groups with round nuclei were noted on air dried smears, suggestive of cystic neuroendocrine tumor (NET) (Fig. 1B). Immunostains positive for synaptophysin and chromogranin. Cyst fluid CEA 47 ng/ml, and genetic analysis revealed no k-ras point mutation or loss of heterozygosity. One month later, the patient underwent middle

This is the author's manuscript of the article published in final edited form as:

El Hajj, I. I., Emerson, R. E., & Al-Haddad, M. (2017). Cytology Brushing of a Pancreas Cyst Wall for the Diagnosis of Cystic Neuroendocrine Tumor: When FNA Fails. *Digestive and Liver Disease*.
<https://doi.org/10.1016/j.dld.2017.05.007>

segment pancreatectomy (Fig. 2A). Pathology showed R0 resection of a 2.5 cm unifocal well-differentiated cystic NET, pT2pN0pMx (Fig. 2B).

EchoBrush has been shown to be safe and to provide cytologically superior specimens compared to FNA mainly because of the higher yield of epithelial cells and intracellular mucin [1]. This technique is recommended when FNA falls short of a suspected diagnosis.

CONFLICT OF INTEREST

Conflict of interest: None to report.

Financial disclosure: None to report.

Informed consent was obtained for this case report.

References

- [1]. Al-Haddad M, Gill KR, Raimondo M, Woodward TA, et al. Safety and efficacy of cytology brushings versus standard fine-needle aspiration in evaluating cystic pancreatic lesions: a controlled study. *Endoscopy* 2010;42:127-132.

Legends (these are included here just for clarification, I understand that these won't be included in the final version).

Fig. 1A. Linear endoscopic ultrasound showing EUS-guided brushing of a cystic pancreatic lesion using the EchoBrush introduced through the 19G needle.

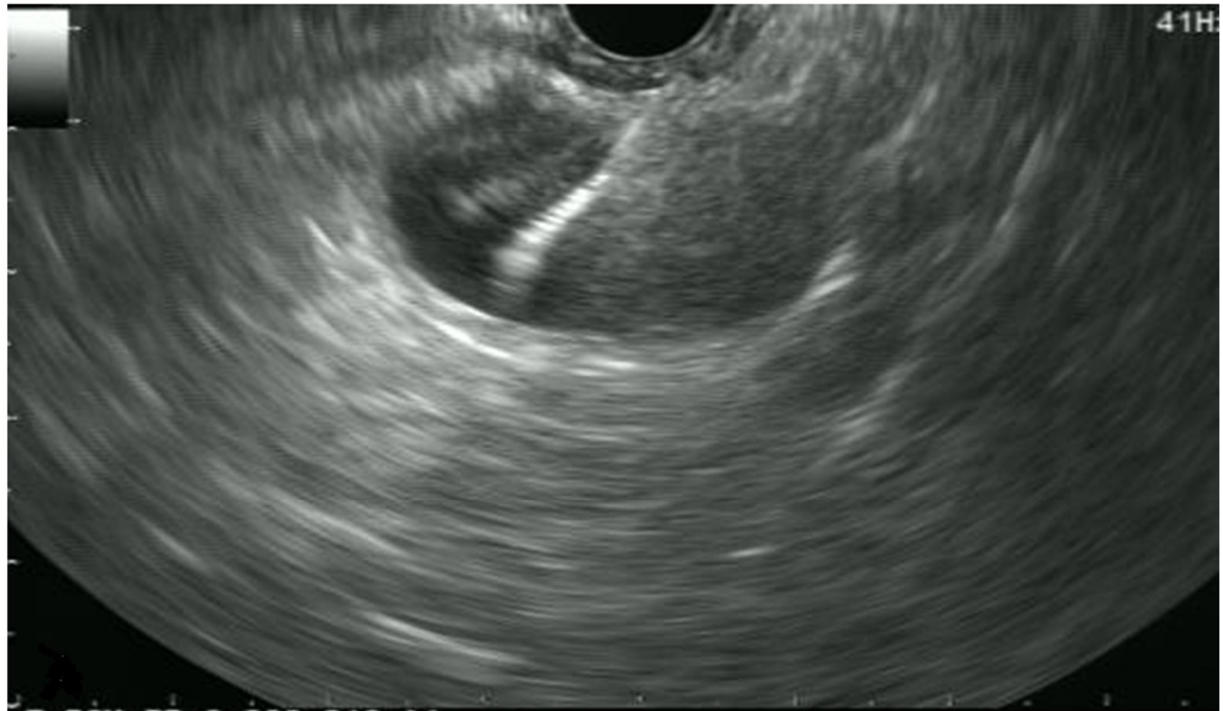

Fig. 1B. Post-brush (of the cyst wall) aspirate showing weakly cohesive cell groups with round nuclei and moderate amount of cytoplasm, strongly suggestive of cystic neuroendocrine tumor (Diff Quick, original magnification x 200).

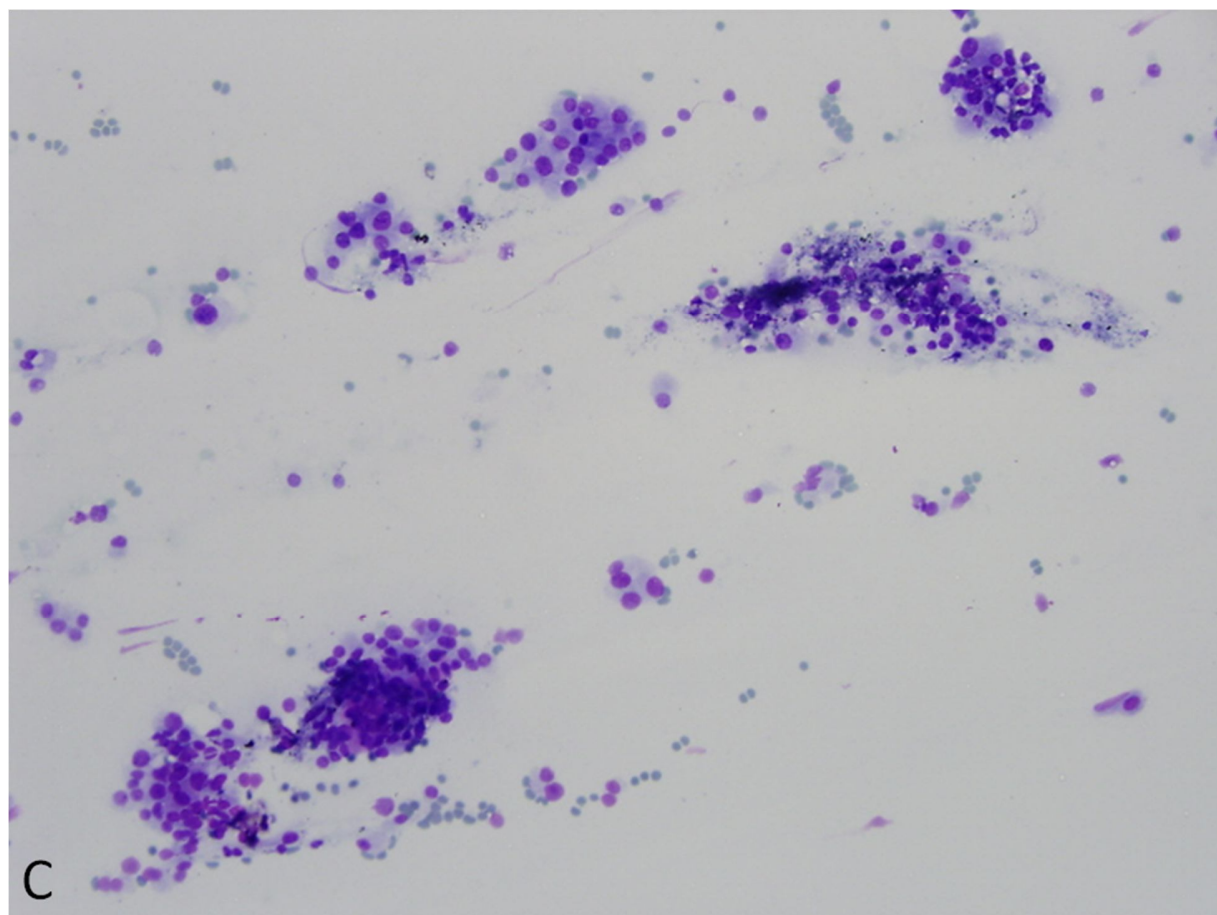

Fig. 2A. Surgical specimen showing a 2.5 cm unifocal cystic tumor.

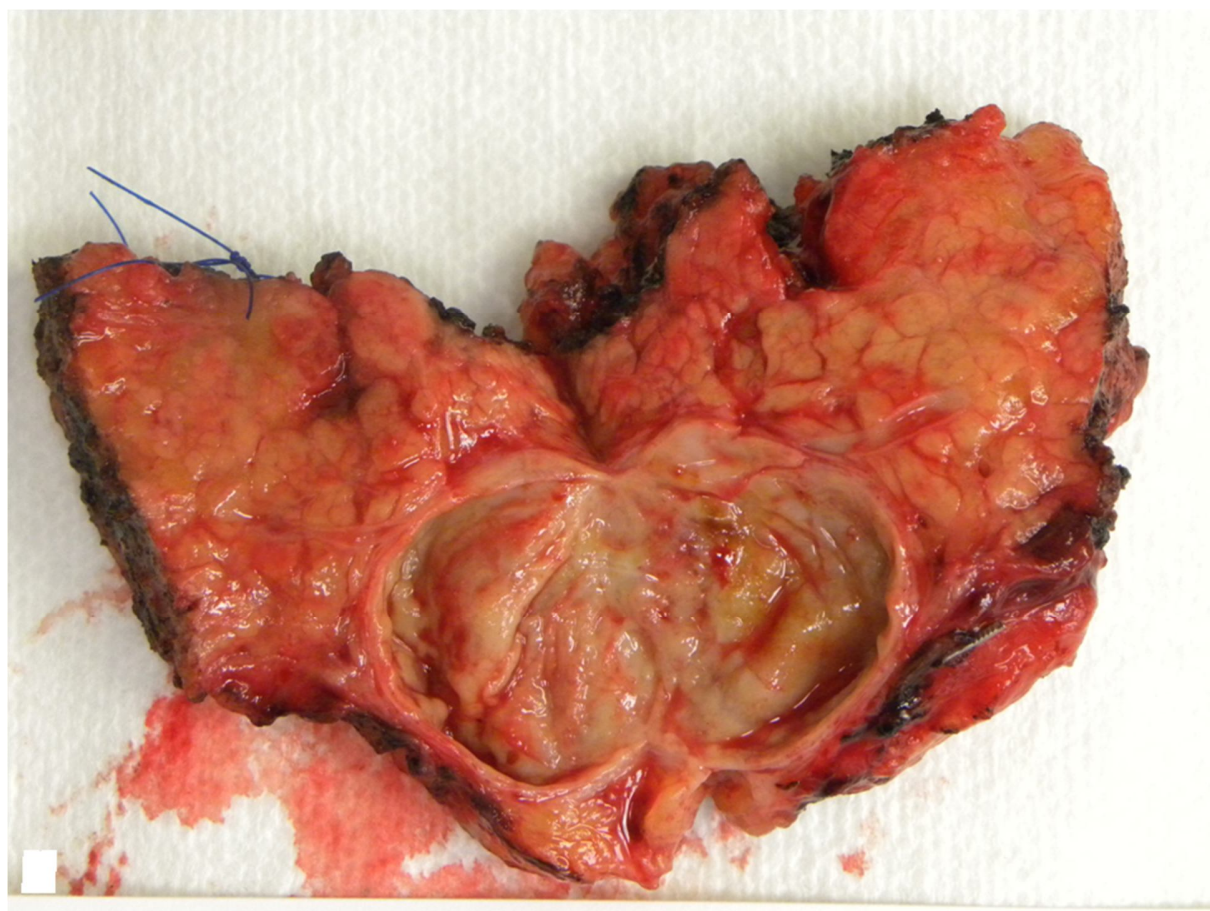

Fig. 2B. Photomicrograph showing well differentiated cytotrophoblastic endocrine neoplasm (original magnification x 100).

